



¹Department of Clinical Radiology, Great Ormond Street Hospital for Children NHS Foundation Trust, London, UK
²Department of Histopathology, Great Ormond Street Hospital for Children NHS Foundation Trust, London, UK
³Department of Cardiothoracic Surgery, Great Ormond Street Hospital for Children NHS Foundation Trust, London, UK

Correspondence to

Dr Susan C Shelmerdine, Department of Clinical Radiology, Great Ormond Street Hospital for Children, London WC1N 3JH, UK; susan.shelmerdine@gosh.nhs.uk

Received 12 December 2018
 Revised 8 January 2019
 Accepted 14 January 2019

IMAGES IN THORAX

Micro-CT of tracheal stenosis in trisomy 21

Susan C Shelmerdine,¹ Michael T Ashworth,² Alistair D Calder,¹ Nagarajan Muthialu,³ Owen J Arthurs¹

A male infant with trisomy 21, born at 36 weeks' gestation, had care withdrawn at 2 months of age and was referred for postmortem investigations. The child had been ventilator dependent since the first week of life following surgery for intestinal perforation from necrotising enterocolitis. A CT thorax at 1 month of age demonstrated a tight tracheal stenosis, inferior to the tip of the endotracheal tube, with a luminal diameter of 1.2 mm over a length of 1 cm (figure 1). There were no associated cardiovascular or bronchial tree anomalies. Despite efforts to optimise the child's condition for tracheal reconstruction, he was subsequently found to have an underlying immune deficit disorder with profound lymphopenia and continued to require inotropic support for haemodynamic compromise. After a further month of expectant clinical management without improvement, care was withdrawn.

The parents gave consent for a limited autopsy of the chest to further investigate the cause for the tracheal stenosis. Given the small size of the infant, and challenging nature of dissection, the excised trachea was imaged using microfocus CT (micro-CT). This technique uses multiple X-rays to create a high-resolution three-dimensional (3D)

imaging dataset at a spatial resolution comparable to light microscopy (voxel size down to 1 micron). It has traditionally been used for non-destructive testing in the aerospace industry and in preclinical animal studies, but is gaining popularity with clinical applications including postmortem fetal imaging and breast pathological specimen analysis.¹

The trachea was prepared using a solution of formalin and potassium iodide, and imaged at a resolution of 28 microns (0.028 mm). This was performed on a Med-X Alpha micro-CT scanner (Nikon Metrology, Tring, UK) with a molybdenum target and no additional filtering. The tube current was 111 microamps, with energy of 90 kV, power of 10 W, gain of 24 dB. The exposure time was 354 ms, comprising 2294 projections, 4 X-ray frames per projection, taking approximately 38 min to acquire. Scans were reconstructed using modified Feldkamp filtered back projection (with median filter kernel size 3) on proprietary software (CTPro3D; Nikon Metrology), and postprocessed using VG Studio MAX (Volume Graphics GmbH, Heidelberg, Germany).



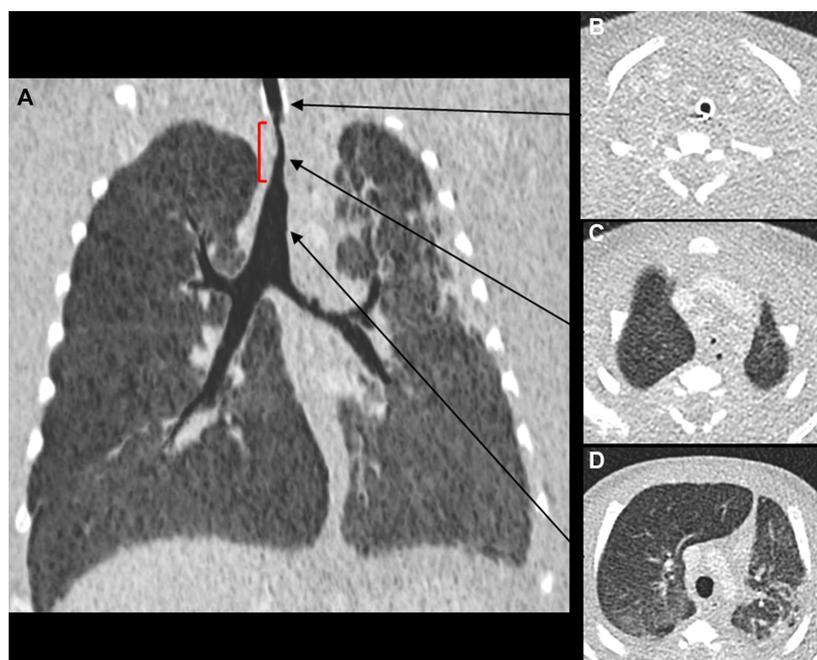

Figure 1 Antemortem CT thorax obtained 1 month prior to death. (A) A coronal 5 mm minimum intensity projection (miniP) image, viewed on lung windows, demonstrates the tight tracheal stenosis immediately distal to the endotracheal tube (red square bracket). Axial CT sections obtained (B) above, (C) at the level of the stenosis and (D) inferior to the stenosis show the relative narrowing of the trachea in relation to the intubated and non-stenosed sections (arrows).



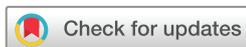

© Author(s) (or their employer(s)) 2019. Re-use permitted under CC BY. Published by BMJ.

To cite: Shelmerdine SC, Ashworth MT, Calder AD, et al. *Thorax* 2019;**74**:419–420.

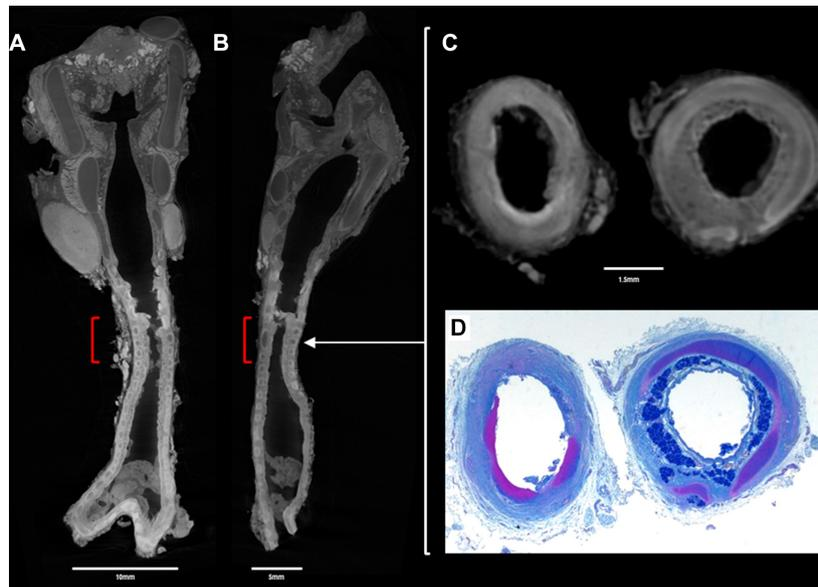

Figure 2 Postmortem (A) coronal and (B) sagittal micro-CT images, at 28 micron (0.028 mm) resolution of the excised trachea reveals a short segment, tight tracheal stenosis (red square bracket). Comparative axial sections through the trachea at the level of stenosis (white arrow) at both (C) micro-CT imaging and (D) histopathological examination (alcian blue and periodic acid-Schiff staining) show fibrosis of the tracheal wall and loss of mucous glands (left column images). The histological and matched micro-CT section images (right column) show cartilage (violet structure on histology, dark grey on micro-CT) encircling the majority of the tracheal circumference.

Imaging revealed multiple complete and bifid tracheal rings throughout the level of the stenosis, with associated areas of mucosal ulceration and tracheal wall fibrosis, the latter believed to result from prolonged ventilation and resultant tissue granulation. The findings were subsequently confirmed at histopathological dissection (figure 2).

Congenital tracheal stenosis is a rare airway anomaly estimated to occur in approximately 1 in 64 500 births, with several small case series reporting an association with trisomy 21.² It is characterised by complete tracheal rings and, over 60% also have complex cardiac anomalies. The condition carries a significant mortality rate (as high as 77%), although with modern surgical reconstruction techniques, good survival rates (of approximately 88%) can be achieved.³

This case demonstrates the first documented usage of micro-CT technology on human tracheal tissue in this setting. The non-destructive nature of high-resolution imaging creates a digital dataset for 3D multiplanar visualisation of the whole specimen, at a comparable resolution as the histology. This technology may be used as an adjunct to plan pathological dissection, or as a replacement for specimen assessment in future research and clinical applications.⁴ The digital nature of the information lends itself to storage in a virtual repository which would be particularly useful should new clinical information be revealed and reassessment required at a later date.

Contributors SCS and OJA prepared the final copy of the manuscript. SCS performed the micro-CT imaging. SCS, OJA and ADC interpreted the antemortem

CT and postmortem micro-CT findings. MTA performed the autopsy. SCS and MTA collated the appropriate figures for inclusion. NM was involved in patient management and obtaining parental consent. All authors have read and approved the final manuscript.

Funding SCS is supported by a RCUK/UKRI Innovation Fellowship and Medical Research Council Clinical Research Training Fellowship. This award is jointly funded by the Royal College of Radiologists. OJA is supported by a National Institute for Health Research Career Development Fellowship Award. This work was undertaken at GOSH/ICH, UCLH/UCL who received a proportion of funding from the United Kingdom Department of Health's NIHR Biomedical Research Centre funding scheme Clinician Scientist Fellowship Award.

Competing interests None declared.

Patient consent for publication Parental/guardian consent obtained.

Provenance and peer review Not commissioned; externally peer reviewed.

Open access This is an open access article distributed in accordance with the Creative Commons Attribution 4.0 Unported (CC BY 4.0) license, which permits others to copy, redistribute, remix, transform and build upon this work for any purpose, provided the original work is properly cited, a link to the licence is given, and indication of whether changes were made. See: <https://creativecommons.org/licenses/by/4.0/>.

REFERENCES

- Shelmerdine SC, Simcock IC, Hutchinson JC, *et al*. 3D printing from microfocus computed tomography (micro-CT) in human specimens: education and future implications. *Br J Radiol* 2018;91:20180306.
- Hewitt RJ, Butler CR, Maughan EF, *et al*. *Semin Pediatr Surg* 2016;25:144–9.
- Butler CR, Speggiorin S, Rijnberg FM, *et al*. Outcomes of slide tracheoplasty in 101 children: a 17-year single-center experience. *J Thorac Cardiovasc Surg* 2014;147:1783–90.
- Jones MG, Fabre A, Schneider P, *et al*. Three-dimensional characterization of fibroblast foci in idiopathic pulmonary fibrosis. *JCI Insight* 2016;1:e68375.