

Small vessel vasculitis of the lung

Marvin I Schwarz, Kevin K Brown

Definition and aetiologies

The small vessel vasculitides of the lungs¹⁻³ (table 1) are inflammatory destructive processes that affect the arterioles, venules, and alveolar capillaries located within the interstitial compartment. An intense infiltration of activated neutrophils results in fibrinoid necrosis and dissolution of arteriolar and venular walls, thus compromising the vascular lumen. Accompanying the arteriolitis and venulitis is a distinct interstitial (alveolar wall) component referred to as necrotising pulmonary capillaritis.⁴⁻⁹ Necrotising pulmonary capillaritis can occur in isolation, in the absence of histological evidence of arteriolitis or venulitis. It is recognised by a marked interstitial neutrophilic infiltration and many of these cells are undergoing leucocytoclasia or fragmentation (fig 1). Because these neutrophils are constantly undergoing cell death (apoptosis), pyknotic cells and nuclear fragments (dust) accumulate within the lung parenchyma. The interstitial space becomes broadened by oedema, fibrin, and the neutrophilic infiltrate and eventually undergoes fibrinoid necrosis (fig 2). During this process the integrity of interstitial capillaries is damaged, permitting red blood cells to traverse the now incompetent alveolar capillary basement membranes and freely enter the interstitial compartment and flood alveolar spaces. Clinically this is referred to as diffuse alveolar haemorrhage, and this accompanies most episodes of small vessel vasculitis in the lungs regardless of aetiology. Fibrin and neutrophils also traverse the damaged alveolar capillary basement membranes and enter the alveolar spaces with the red blood cells. Other histological features in the small vessel vasculitides of the lung include arteriolar and capillary thrombosis, organising haemorrhage, epithelial type 2 cell hyperplasia, and eventually the accumulation of free parenchymal haemosiderin and haemosiderin containing macrophages in alveolar spaces (fig 3). With time, and after repeated episodes of diffuse alveolar haemorrhage due to pulmonary capillaritis, both interstitial pulmonary fibrosis and a progressive obstructive lung disease with the physiological and computed tomographic appearance of emphysema have been described.^{9 10}

Small vessel vasculitis of the lungs occurs in the setting of systemic vasculitis, collagen vascular disease, or another systemic illness associated with the production of autoantibod-

ies, as outlined in table 1. It can also be isolated to the lungs and, in this case, it is referred to as pauci-immune isolated pulmonary capillaritis. The isolated form of small vessel vasculitis of the lungs is one of the most frequent causes of pulmonary capillaritis and diffuse alveolar haemorrhage.¹¹⁻¹⁴

Clinical manifestations and diagnosis

Haemoptysis is the most common clinical manifestation of small vessel vasculitis involving the lungs, reflecting the underlying diffuse alveolar haemorrhage. However, up to 33% of patients suffering from any of the conditions listed in table 1 may have significant intra-alveolar bleeding without this symptom.^{1 4} If this is the case, a chest radiograph indicating new unexplained bilateral alveolar infiltrates in the face of a falling haemoglobin and a haemorrhagic sequential bronchoalveolar lavage (BAL), in which sequential aliquots appear more bloody, points to the potential underlying histology. Most patients with diffuse alveolar haemorrhage are too ill to undergo this procedure, however, but measurements of the carbon monoxide transfer coefficient corrected for lung volume (KCO) may show sequential increases over time because of the heightened availability of intra-alveolar haemoglobin for combination with carbon monoxide. It should be understood, however, that there are other underlying pulmonary disorders which can result in diffuse alveolar haemorrhage. These include diffuse alveolar damage from a number

Table 1 Aetiology of small vessel vasculitis of the lungs (pulmonary capillaritis) in order of relative frequency^{2,3}

Isolated pauci-immune pulmonary capillaritis
Pulmonary allograft rejection
Systemic lupus erythematosus
Wegener's granulomatosis
Microscopic polyangiitis
Goodpasture's syndrome
Rheumatoid arthritis
Polymyositis
Primary antiphospholipid syndrome
Scleroderma
Idiopathic pauci-immune glomerulonephritis
Henoch-Schoenlein purpura
IgA nephropathy
Behcet's syndrome
Hypersensitivity vasculitis
Propylthiouracil
Diphenylhydantoin
Churg-Strauss syndrome
Essential cryoglobulinaemia
Acquired immune deficiency syndrome
Myasthenia gravis
Ulcerative colitis
Retinoic acid syndrome
Autologous bone marrow transplantation

Interstitial Lung Disease Center, Division of Pulmonary Sciences and Critical Care Medicine, National Jewish Medical and Research Center and University of Colorado Health Sciences Center, Denver, Colorado 80262, USA
M I Schwarz
K K Brown

Correspondence to:
Dr M I Schwarz
email:
marvin.schwarz@uchsc.edu

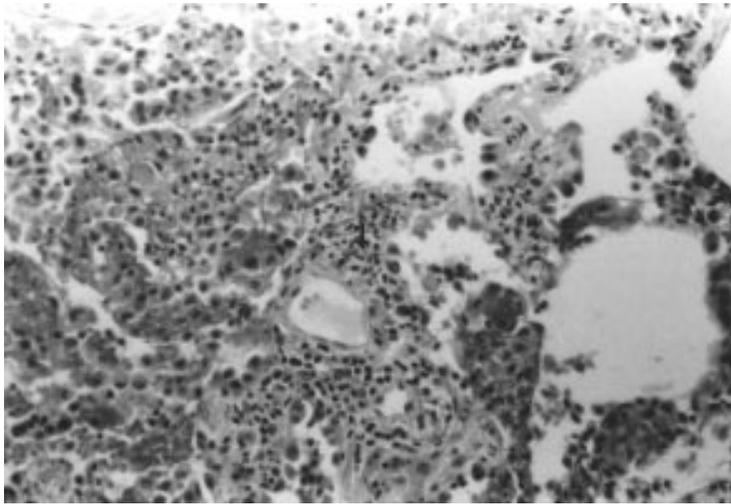

Figure 1 Necrotising pulmonary capillaritis in isolated pauci-immune pulmonary capillaritis. The interstitial space is expanded by infiltrating neutrophils (arrow), many of which appear fragmented.

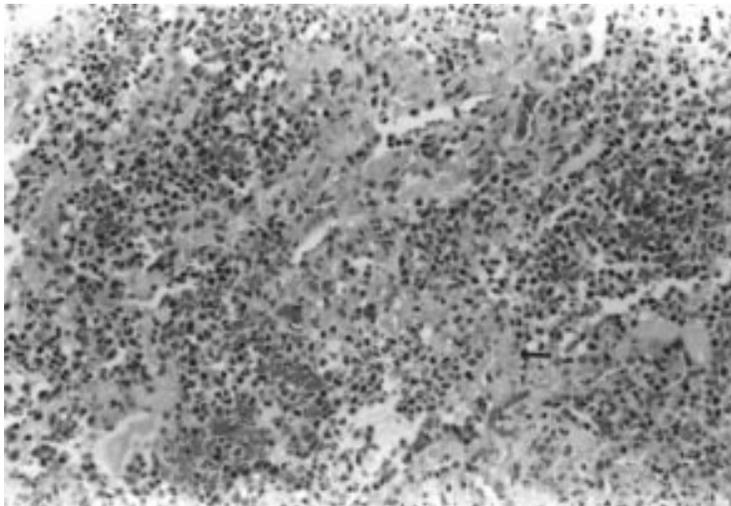

Figure 2 Necrotising pulmonary capillaritis in Wegener's granulomatosis. Note the destruction and fibrinoid necrosis of the interstitium (arrow). There is a striking neutrophilic infiltration, as well as diffuse alveolar haemorrhage. The patient did not survive.

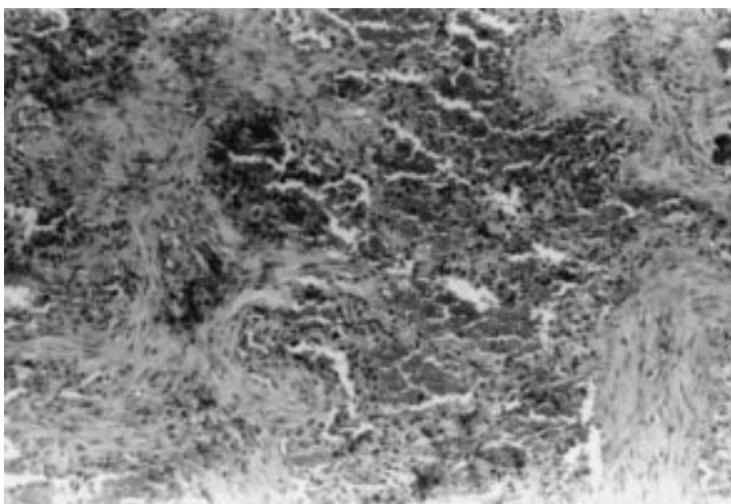

Figure 3 Organising diffuse alveolar haemorrhage secondary to necrotising pulmonary capillaritis in a patient with microscopic polyangiitis. In addition to the fibroblastic proliferation and new collagen formation, there is residual diffuse alveolar haemorrhage and capillaritis. The patient recovered.

of causes, pulmonary veno-occlusive disease, and bland non-inflammatory pulmonary haemorrhage, which can occur with mitral stenosis, anticoagulation and thrombolytic therapy, various coagulopathies, idiopathic pulmonary haemosiderosis, and some cases of Goodpasture's syndrome.¹⁻³

Other symptoms of diffuse alveolar haemorrhage include dyspnoea, cough, and a low grade fever suggesting an infectious pneumonia. These symptoms usually evolve over several days to a week, although more subacute cases with intermittent haemoptysis can also occur. All age groups are affected and recurrent episodes of diffuse alveolar haemorrhage following successful treatment, particularly in patients with systemic vasculitis or a collagen vascular disease, are to be expected. In our experience, up to 50% of episodes of diffuse alveolar haemorrhage result in respiratory failure severe enough to require assisted ventilation.

The medical history, including both prescribed and illicit drug use, is important in a patient who presents with isolated diffuse alveolar haemorrhage. Crack cocaine use is a frequent cause of diffuse alveolar haemorrhage, resulting from diffuse alveolar damage. Prescribed drugs such as diphenylhydantoin and propylthiouracil have been reported to cause hypersensitivity vasculitis and a systemic small vessel vasculitis which may include the lungs.¹⁵ Diffuse alveolar haemorrhage and pulmonary capillaritis can occur following transretinoic acid therapy for promyelocytic leukaemia.¹⁶ Bland pulmonary haemorrhage with normal alveolar histology can also result from anticoagulant use, thrombolytic therapy, and thrombocytopenia.

If diffuse alveolar haemorrhage develops in a patient with a previously defined systemic vasculitis or collagen vascular disease, the diagnosis is relatively easy to establish; however, it is not unusual for diffuse alveolar haemorrhage with underlying necrotising pulmonary capillaritis to represent the initial clinical event of a systemic disease or, as previously stated, the syndrome can be confined to the lungs. Clinical abnormalities suggesting systemic involvement should be looked for.¹⁷⁻¹⁹ These include sinusitis, dermatological leucocytoclastic vasculitis, iridocyclitis, synovitis, and glomerulonephritis. A urinalysis demonstrating proteinuria, haematuria, and red blood cell casts suggests the possibility of an underlying focal segmental necrotising glomerulonephritis, a rapidly progressive glomerulonephritis common to the systemic vasculitides, systemic lupus erythematosus (SLE), Goodpasture's syndrome, and pauci-immune idiopathic glomerulonephritis (fig 4).

The chest radiograph is non-specific and indicates air space disease that can be either patchy or diffuse in appearance (fig 5). The presence of Kerley B lines on the chest radiograph suggests either another cause of diffuse alveolar haemorrhage such as pulmonary veno-occlusive disease, mitral stenosis, or possibly pulmonary oedema due to myocarditis which can potentially complicate a systemic

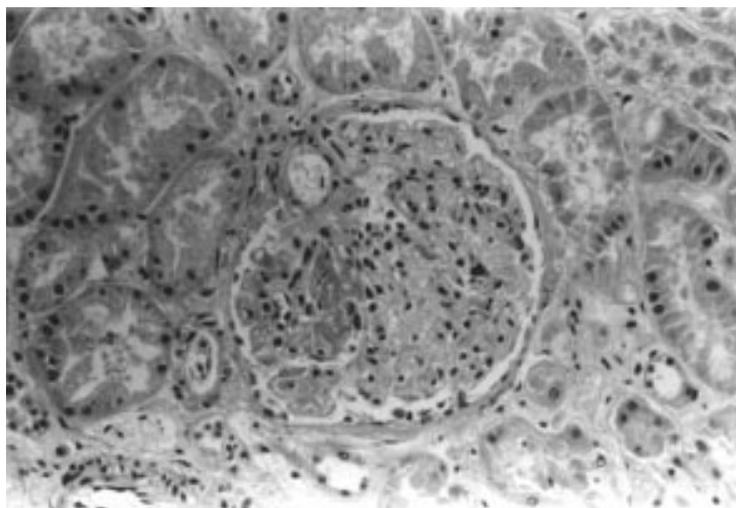

Figure 4 Focal segmental necrotising glomerulonephritis in a patient with SLE. This is an advanced case with glomerular crescent formation.

vasculitis or collagen vascular disease. A computed tomographic lung scan offers little advantage over the chest radiograph in determining the aetiology of diffuse alveolar haemorrhage.

Non-specific increases in the white blood cell and platelet counts are common. Thrombocytopenia, on the other hand, may indicate idiopathic thrombocytopenic purpura, thrombotic thrombocytopenic purpura, disseminated intravascular coagulation, or leukaemia, all conditions associated with bland pulmonary haemorrhage.²⁰⁻²² Thrombocytopenia could also be a clue to the diagnosis of the primary antiphospholipid syndrome or SLE, both associated with antiphospholipid antibodies and underlying pulmonary capillaritis and diffuse alveolar haemorrhage.^{11 23 24}

Goodpasture's syndrome, a condition associated with either bland pulmonary haemorrhage or pulmonary capillaritis, is confirmed by the presence of antibasement membrane antibody in the serum or continuous linear deposits of IgG and complement along the basement membranes in renal or lung tissue (fig 6).^{25 26} Some 5-10% of patients with Goodpasture's syndrome present without clinical evidence of active renal disease.²⁷⁻³³ In this case, serum antibasement membrane antibody can be absent and the diagnosis can only be estab-



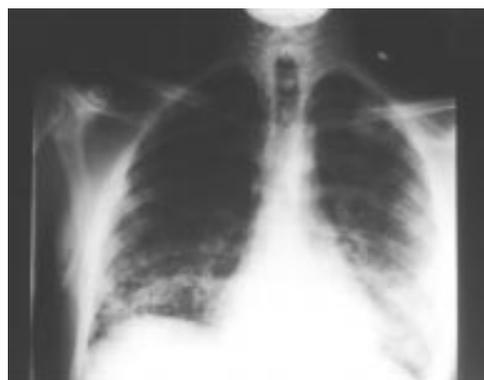

Figure 5 Chest radiograph showing non-specific diffuse patchy air space disease in a patient with isolated pauci-immune pulmonary capillaritis.

lished by demonstrating linear immunofluorescence in lung or renal tissue. In 20% of patients with diffuse alveolar haemorrhage secondary to SLE, the diffuse alveolar haemorrhage episode represents the first clinical manifestation of the systemic disease.³⁴⁻³⁸ In this instance the demonstration of serum antinuclear antibodies and antibodies directed against double stranded desoxyribonucleic acid (DNA), as well as a reduced serum complement, helps establish the diagnosis. If lung or renal tissue is available, immune complexes consisting of IgG and complement deposited in a granular fashion are visible along alveolar walls, around small blood vessels, and within glomerular capillaries.^{35 39-43} Alternatively, if lung or renal immunofluorescence reveals IgA immune complexes, the diagnosis of either Henoch-Schoenlein purpura or IgA nephropathy, two less frequent causes of diffuse alveolar haemorrhage and pulmonary capillaritis, should be considered.^{41 43-47} In patients with Wegener's granulomatosis, microscopic polyangiitis, isolated pauci-immune pulmonary capillaritis, or idiopathic pauci-immune glomerulonephritis, lung immunofluorescence is negative or pauci-immune (no complement or immunoglobulin deposition).

Serum antiphospholipid antibodies should be measured to exclude the primary antiphospholipid syndrome, especially in patients with a history of thrombophlebitis and thrombocytopenia.^{23 24} The detection of antineutrophil cytoplasmic antibodies (ANCA) in the serum is often helpful. p-ANCA (antibody to cytoplasmic myeloperoxidase) positivity is seen in microscopic polyangiitis, some cases of isolated pulmonary capillaritis, idiopathic pauci-immune glomerulonephritis, propylthiouracil-induced systemic vasculitis, and the unusual case of diffuse alveolar haemorrhage due to Churg-Strauss syndrome.^{12 13 18 48-58} In the latter condition the presence of peripheral eosinophilia and increased serum IgE levels support the diagnosis in the setting of diffuse alveolar haemorrhage. Serum c-ANCA (antibodies to cytoplasmic proteinase 3) positivity in the setting of diffuse alveolar haemorrhage, on the other hand, is virtually diagnostic of Wegener's granulomatosis.⁵⁹

The diagnosis of diffuse alveolar haemorrhage is usually not difficult to establish even in patients without haemoptysis. A low or falling haematocrit and sequential BAL fluid samples which are persistently haemorrhagic secure the diagnosis in patients with an acute pulmonary syndrome and pneumonic-type radiographic infiltrates. The specific diagnosis of small vessel vasculitis including pulmonary capillaritis requires lung tissue for confirmation, particularly in those patients who present for the first time with unexplained diffuse alveolar haemorrhage and who do not have an established diagnosis of an underlying systemic disease. A thoracoscopic biopsy is recommended for patients with diffuse alveolar haemorrhage who do not have a prior diagnosis of a systemic disease at presentation or who have unexplained isolated diffuse alveolar haemorrhage and in whom serological studies do not support a specific

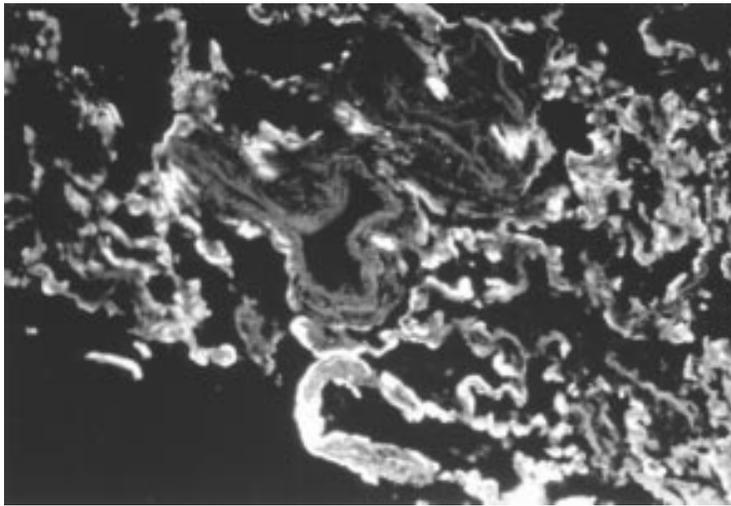

Figure 6 An immunofluorescent stain of a lung biopsy specimen from a patient with Goodpasture's syndrome demonstrating linear deposition of IgG.

diagnosis. There is no evidence to suggest that diffuse alveolar haemorrhage increases operative morbidity or mortality.

Pauci-immune pulmonary capillaritis can be associated with or without serum p-ANCA positivity. Isolated diffuse alveolar haemorrhage also appears in the lung limited forms of Goodpasture's syndrome, the primary antiphospholipid syndrome, and occasionally in the collagen vascular diseases. On the other hand, the finding of bland pulmonary haemorrhage at biopsy in a patient with lung limited disease could represent idiopathic pulmonary haemorrhage. In a patient with unexplained bland pulmonary haemorrhage, echocardiography is indicated to exclude the possibility of previously undetected mitral stenosis.

Immunopathogenesis

In small vessel vasculitis of the lungs it is likely that the infiltration and subsequent activation of neutrophils leads to the release of cytoplasmic proteolytic enzymes and oxidants, which are responsible for necrosis of the interstitial matrix and vascular walls and the loss of integ-

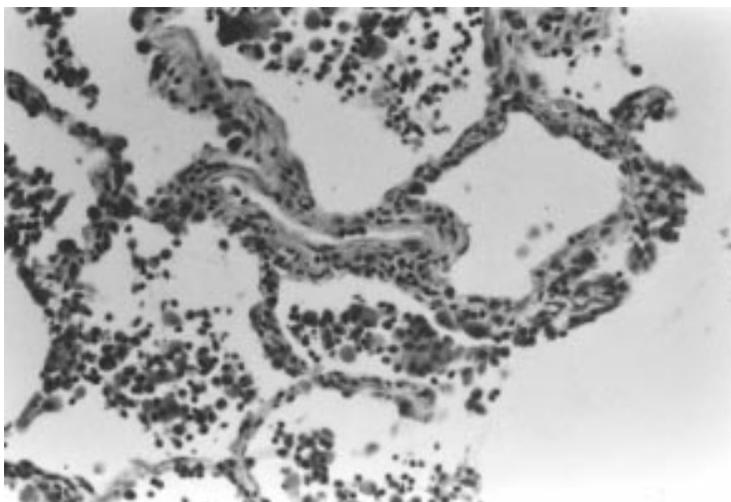

Figure 7 Early pulmonary capillaritis in an area of the lung biopsy without overt diffuse alveolar haemorrhage. Note the infiltration of alveolar walls by neutrophils, but without oedema or necrosis.

rity of the alveolar capillary basement membranes. In biopsy specimens of less involved areas of the lung from patients with small vessel vasculitis, neutrophils can be seen accumulating in an intact interstitial space (fig 7). Although the chemotactic stimulus remains unknown, there is evidence to suggest that the interstitial neutrophils undergo an oxidative burst and degranulate, resulting in the destruction of the alveolar wall.⁶⁰⁻⁶² However, the stimuli which attract, prime, and activate the neutrophils *in vivo* are not known.

Although there is a potential role for ANCA in the pathogenesis of the vasculitis in Wegener's granulomatosis and microscopic polyangiitis, some patients with these conditions do not have antibodies. Furthermore, small vessel vasculitis in conditions such as isolated pauci-immune pulmonary capillaritis, most cases of diffuse alveolar haemorrhage in collagen vascular disease and lung allograft rejection are ANCA negative.^{11 34 60-64} Nonetheless, there is evidence both *in vitro* and *in vivo* to suggest a potential role for ANCA in the pathogenesis of ANCA positive vasculitis.^{57 59 65-68} It has been postulated that, either via stimulation by bacterial products such as lipopolysaccharide or formyl tripeptides, or by cytokines such as interleukin 1 or transforming growth factor β , circulating neutrophils become primed and express either intracytoplasmic proteinase 3 or myeloperoxidase on their cell surfaces. Circulating ANCA then attach to the primed neutrophil surfaces causing destruction of the neutrophilic cell membrane resulting in the subsequent release of intracytoplasmic toxic products with resultant matrix and endothelial injury.^{57 65} It has also been shown that the endothelial cell contributes to this injury by increasing its expression of adhesion molecules which enhance the attachment of primed neutrophils to endothelial surfaces.¹¹ ANCA have also been shown to have direct cytotoxic effects on endothelial cells.⁶⁸⁻⁷⁰ A mouse model of systemic vasculitis has been developed which demonstrates granulomatous lung lesions following the injection of human c-ANCA.^{71 72} These animals also develop anti-idiotypic antibodies to c-ANCA, and eventually c-ANCA itself. In contrast to the pauci-immune disease in Wegener's granulomatosis, immune complexes were present. However, human c-ANCA does not recognise murine proteinase 3, evidence against the pathogenicity of ANCA in this model.⁷³

Small vessel vasculitis of the lung may be associated with disorders of autoimmunity and tissue immune complex deposition (table 1). The formation of intravascular immune complexes via the clonal expansion of B cells in response to an antigen, possibly an infectious organism or a drug, can result in attachment to endothelial basement membranes and activation of complement. This, in turn, leads to chemotaxis and activation of inflammatory cells followed by an oxidative burst and degranulation with the release of serine proteases resulting in vascular necrosis and matrix injury. It is possible that this somewhat simplified explanation of immune complex induced

small vessel vasculitis can explain the development of vasculitis in conditions such as hypersensitivity or drug induced vasculitis, SLE and possibly other collagen vascular diseases, Henoch-Schoenlein purpura, cryoglobulinemic vasculitis, and the primary antiphospholipid syndrome with pulmonary capillaritis.^{18 23 36 42 74-77}

Selected small vessel vasculitides of the lung

ISOLATED PAUCI-IMMUNE PULMONARY CAPILLARITIS

Isolated pauci-immune pulmonary capillaritis causing diffuse alveolar haemorrhage is a recently described syndrome that occurs with and without serum p-ANCA positivity.¹¹⁻¹⁴ In a series of 29 biopsy proven cases of pulmonary capillaritis from all causes, isolated pauci-immune pulmonary capillaritis without serum ANCA positivity was the most frequent diagnosis, being found in eight cases. In patients with isolated small vessel vasculitis of the lungs no clinical or serological evidence was present either initially or during a prolonged follow up period (mean 43 months) to suggest the development of a systemic disease.¹¹ Six of the eight patients had respiratory failure at presentation, four requiring assisted ventilation. Following treatment with corticosteroids and cyclophosphamide, seven survived the initial event and recovered. Two of the seven had recurrent exacerbations of diffuse alveolar haemorrhage and one subsequently died of respiratory failure. A necropsy showed that the disease was confined to the lungs. There are also several reports of p-ANCA positive isolated pauci-immune pulmonary capillaritis,^{12 13} though follow up data are not available to determine whether a systemic disease developed. It is possible that p-ANCA positive pauci-immune pulmonary capillaritis is similar to pauci-immune idiopathic glomerulonephritis, which is also p-ANCA positive and represents an isolated renal small vessel vasculitis.⁷⁸⁻⁸⁰ Patients with this isolated form of renal vasculitis occasionally develop a systemic disease with diffuse alveolar haemorrhage. These cases are difficult to differentiate from microscopic polyangiitis.

It is also the opinion of the authors that there are cases of isolated diffuse alveolar haemorrhage in adults previously ascribed to idiopathic pulmonary haemosiderosis, which actually represent isolated pauci-immune pulmonary capillaritis.

WEGENER'S GRANULOMATOSIS

Diffuse alveolar haemorrhage secondary to a small vessel vasculitis may be the initial and only pulmonary manifestation of Wegener's granulomatosis.⁷⁸⁻⁹² Approximately 40 cases of diffuse alveolar haemorrhage secondary to Wegener's granulomatosis with capillaritis, arteriolitis, and venulitis representing the sole histological manifestations in the lung have been reported. Evidence for renal involvement with an underlying focal segmental necrotising glomerulonephritis is usually present and, in this case, if the serum c-ANCA is positive, the

diagnosis of Wegener's granulomatosis is established. Although the therapeutic implications remain the same, there are cases of small vessel vasculitis of the lung eventually diagnosed as Wegener's granulomatosis in which the serum p-ANCA is positive, making this diagnosis initially indistinguishable from microscopic polyangiitis.⁹³⁻¹⁰⁰ The diagnosis is eventually established when more typical clinical and histological features of Wegener's granulomatosis evolve. This may take several years.²⁵ The early mortality is considerably higher in patients with Wegener's granulomatosis who present with diffuse alveolar haemorrhage and pulmonary capillaritis than in those with more typical granulomatous vasculitic lung lesions.^{25 82-85 101} The cause of death is usually renal or respiratory failure or sometimes a complicating infection secondary to the intense immunosuppressive therapy.

A small vessel vasculitis of the lung often coexists with the more typical necrotising granulomatous vasculitis of Wegener's granulomatosis. This was seen in 31% of patients with Wegener's granulomatosis who underwent open lung biopsy.⁸⁵ Diffuse alveolar haemorrhage may also present in Wegener's granulomatosis during an exacerbation in an established case.^{90 102 103}

MICROSCOPIC POLYANGIITIS

Microscopic polyangiitis is considered to be the small vessel variant of polyarteritis nodosa. In addition to differences in the size of the vessels involved, other distinguishing features from polyarteritis nodosa include the following: microscopic polyangiitis is almost never associated with a prior hepatitis B or C infection; lung involvement is rare in polyarteritis nodosa while a small vessel vasculitis causing diffuse alveolar haemorrhage is reported to occur in 10-30% of patients with microscopic polyangiitis^{6 7 9 12 104-113}; the rapidly progressive glomerulonephritis that occurs in 80-100% of patients with microscopic polyangiitis does not occur in polyarteritis nodosa.^{114 115} Other systemic involvement is similar and includes arthritis, myositis, gastrointestinal bleeding secondary to mucosal vasculitis, peripheral neuropathy, and sinusitis. Both conditions can be p-ANCA positive.^{109 115} Some cases of pauci-immune idiopathic glomerulonephritis complicated by diffuse alveolar haemorrhage and localised forms of pulmonary capillaritis are also p-ANCA positive.^{12 13 78-80}

The presence of a small vessel vasculitis involving the lungs increases the early mortality in microscopic polyangiitis.^{8 17 25 87 106-109 116 117} Up to 25% of patients will die during the first episode of diffuse alveolar haemorrhage. In those who survive the response to treatment is good but recurrent episodes are to be expected, as with other types of vasculitis. With recurrent episodes of diffuse alveolar haemorrhage, both obstructive lung disease (thought to be emphysema) and pulmonary fibrosis have been described as chronic complications (fig 8).^{9-11 118}

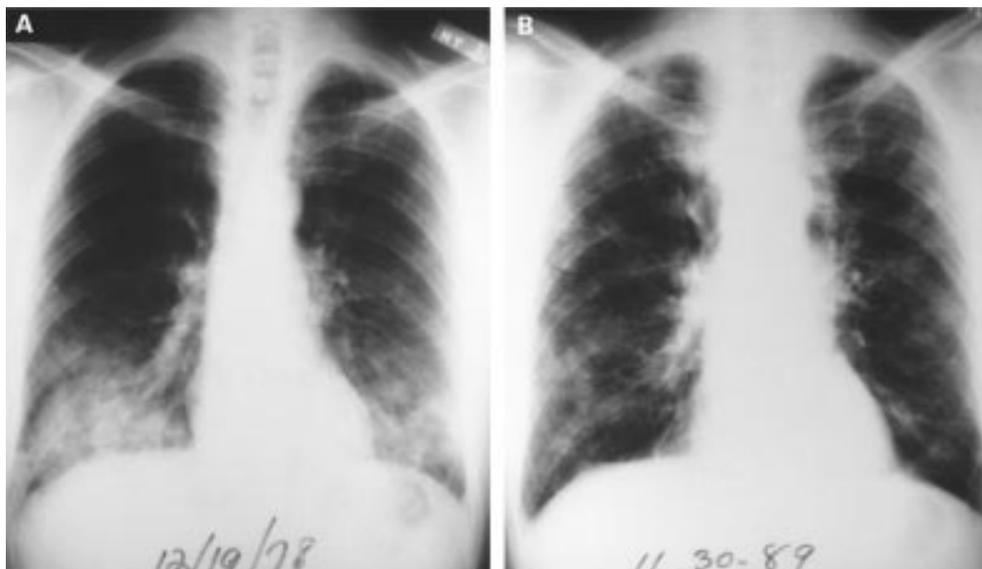

Figure 8 (A) Chest radiograph of a patient with diffuse alveolar haemorrhage secondary to microscopic polyangiitis. (B) Nine years later, following multiple recurrences of diffuse alveolar haemorrhage secondary to biopsy proven necrotising pulmonary capillaritis, there is hyperinflation. Physiological tests indicated moderately severe obstructive lung disease.

COLLAGEN VASCULAR DISEASE

In a recent review of the complications of SLE, diffuse alveolar haemorrhage occurred in 15 patients (4%). In 12 patients the diffuse alveolar haemorrhage occurred in an established case (30–35 months following the initial diagnosis), but in 23% it was the presenting manifestation of SLE.³⁴ All but one patient had an active glomerulonephritis. The early mortality was 50%, the highest mortality for any known cause of diffuse alveolar haemorrhage. The lung histology of diffuse alveolar haemorrhage in SLE was previously reported as bland pulmonary haemorrhage or diffuse alveolar damage.^{12 35 39–41 119–128} More recent studies indicate that a small vessel vasculitis in the form of arteriolitis, venulitis, and capillaritis was the most frequent association with diffuse alveolar haemorrhage in SLE.^{34–36 74} Immune complex deposition is often found in the lungs of patients with SLE small vessel vasculitis and diffuse alveolar haemorrhage.^{1 34–36} The presence of immune deposits in a granular distribution distinguishes the diffuse alveolar haemorrhage of SLE from that of Wegener's granulomatosis, microscopic polyangiitis (pauci-immune), and Goodpasture's syndrome (linear deposition).

A small vessel vasculitis (pulmonary capillaritis) was recently reported in several patients with polymyositis.⁶¹ In these cases the lung and muscle disease appeared simultaneously and in one patient serum anti Jo-1 antibodies were present. Serum ANCA measurements were negative. There was a good response to standard vasculitis therapy (see below). Both rheumatoid arthritis and mixed connective disease can be complicated by diffuse alveolar haemorrhage and pulmonary capillaritis and it almost always appears in established collagen vascular disease.⁶² In these conditions diffuse alveolar haemorrhage can present either as a small vessel vasculitis localised to the lung or as a component of a more generalised vasculitis which

often includes glomerulonephritis. Serum p-ANCA levels may be positive.^{62 129–132} Pulmonary capillaritis can complicate the course of scleroderma^{133–135} and the primary antiphospholipid syndrome.^{23 24 136} In the latter there is usually a history of prior thrombotic events and thrombocytopenia is present.

Treatment

The treatment of small vessel vasculitis of the lung is largely the same, regardless of aetiology or whether it is isolated to the lung or a component of a systemic disease. Corticosteroids (prednisone) and cyclophosphamide are the mainstays of treatment.^{137–140} Prednisone is given orally in a dose of 1 mg/kg/day or intravenously as methylprednisolone in a dose of 250–1000 mg/day for 3–5 days. Following intravenous administration, oral treatment is initiated as outlined above. Following a therapeutic response, corticosteroids are tapered over the ensuing 2–6 months. In addition, cyclophosphamide is given orally in a dose of 2 mg/kg/day and continued for 6–12 months, then tapered over the next several months. For patients who require assisted ventilation, intravenous cyclophosphamide is initially given as a single dose (1 g/m²) and oral therapy is then started after 2–4 weeks. With this regimen up to 20% of patients may develop *Pneumocystis carinii* pneumonia so prophylaxis with trimethoprim (160 mg)-sulfamethoxazole (800 mg) three days a week is recommended.^{141–143} Prolonged cyclophosphamide therapy has a high incidence of side effects including infection, haemorrhagic cystitis, transitional cell carcinoma of the bladder, and myelodysplasia.¹³⁸ MESNA may have a role in the prevention and treatment of the haemorrhagic cystitis. The incidence of bladder cancer in one study of 145 patients with Wegener's granulomatosis treated with cyclophosphamide was 5% at 10 years and 16% at 15 years.¹⁴⁴ Persistent non-glomerular

haematuria identified a subgroup with an increased risk of this complication. Other risk factors included a cumulative dose of cyclophosphamide which exceeded 100 g and total duration of treatment of more than 2.7 years. Recurrences of diffuse alveolar haemorrhage are not unusual as treatment is being tapered or even after long periods of stability off treatment.

Alternative immunosuppressive drugs for patients with vasculitis who are unable to tolerate cyclophosphamide include azathioprine and methotrexate. There are, however, only limited data to support their long term efficacy.¹⁴⁵⁻¹⁴⁶ In patients unresponsive to standard cytotoxic and immunosuppressive therapy, plasmapheresis has been recommended.¹⁴⁷⁻¹⁴⁸ Unlike Goodpasture's syndrome where plasmapheresis is of definite clinical benefit, particularly in patients with uncontrolled diffuse alveolar haemorrhage, the results in systemic vasculitis are mixed and further trials are required.¹⁴⁶⁻¹⁵⁵ Pooled intravenous gamma globulin has been attempted, usually in patients with typical Wegener's granulomatosis. The results are contradictory, possibly due to the variability of the effectiveness of the pooled samples.¹⁵⁶⁻¹⁶⁰ Other treatments for Wegener's granulomatosis refractory to or intolerant of standard therapy have included humanised monoclonal antibodies specific to lymphocyte subsets.¹⁶¹ Remission was obtained in all six patients in one report; however, the disease recurred after withdrawal of treatment, but responded promptly to reinstatement of treatment.

Small vessel vasculitis of the lung and subsequent diffuse alveolar haemorrhage can be a catastrophic illness if recognition and treatment are delayed. Diagnosis is often aided by other systemic findings, associated illness, and serological studies. Patients with unexplained isolated diffuse alveolar haemorrhage should undergo a lung biopsy with immunofluorescent studies and routine histological tests. Effective treatment is available but patients require close monitoring because of potential complications of treatment and the tendency for all causes of small vessel vasculitis to recur.

Supported by the National Heart, Lung and Blood Institute Specialized Center of Research Grant HL-27353-04.

- 1 Schwarz MI. The non-granulomatous vasculitides of the lung. *Semin Respir Crit Care Med* 1998;19:47-56.
- 2 Schwarz MI. Diffuse alveolar hemorrhage. In: Schwarz MI, King TE, eds. *Interstitial lung disease*. 3rd ed. Hamilton: BC Decker Inc, 1998: 535-8.
- 3 Schwarz MI, Cherniack RM, King TE. Diffuse alveolar hemorrhage and other rare infiltrative disorders. In: Murray JR, Nadel JA, eds. *Respiratory medicine*. 2nd ed, WB Saunders: Philadelphia, 1993: 1889-912.
- 4 Schwarz MI. Pulmonary capillaritis. *Pulm Perspect* 1994;11:4-6.
- 5 Spencer H. Pulmonary lesions in polyarteritis nodosa. *Br J Tuberc Dis Chest* 1957;51:123-30.
- 6 Mark EJ, Ramirez JF. Pulmonary capillaritis and hemorrhage in patients with systemic vasculitis. *Arch Pathol Lab Med* 1985;109:413-8.
- 7 Travis WD, Colby TV, Lombard C, et al. A clinicopathologic study of 34 cases of diffuse pulmonary hemorrhage with lung biopsy conformation. *Am J Surg* 1990;14:1112-25.
- 8 Katzenstein ALA, Askin FA. Miscellaneous pulmonary angitides. In: *Surgical pathology of non-neoplastic lung disease*. Philadelphia: WB Saunders, 1990: 282-5.
- 9 Schwarz MI, Mortenson RL, Colby TV, et al. Pulmonary capillaritis: the association with progressive irreversible airflow limitation and hyperinflation. *Am Rev Respir Dis* 1993;148:507-11.
- 10 Bruglere O, Raffy O, Sleiman C, et al. Progressive obstructive lung disease associated with microscopic polyangiitis. *Am J Respir Crit Care Med* 1997;155:739-42.
- 11 Jennings CA, King TE Jr, Tuder R, et al. Diffuse alveolar hemorrhage with underlying isolated paucimmune pulmonary capillaritis. *Am J Respir Crit Care Med* 1997;155:1101-9.
- 12 Bosch X, Lopez-Soto A, Mirapeix E, et al. Antineutrophil cytoplasmic antibody-associated alveolar capillaritis in patients presenting with pulmonary hemorrhage. *Arch Pathol Lab Med* 1994;118:517-22.
- 13 Bosch X, Font J, Mirapeix E, et al. Antimyceloperoxidase autoantibody-associated necrotizing alveolar capillaritis. *Am Rev Respir Dis* 1992;146:1326-9.
- 14 Nierman DM, Kalbt H, Ornstein MH, et al. A patient with antineutrophil cytoplasmic antibody-negative pulmonary capillaritis and circulating primed neutrophils. *Arthritis Rheum* 1995;38:1855-8.
- 15 Dhillon SS, Singh D, Doe M, et al. Diffuse alveolar hemorrhage and pulmonary capillaritis due to propylthiouracil. *Chest* 1999;116:485-8.
- 16 Nicolls MR, Terada L, Tuder RM, et al. Diffuse alveolar hemorrhage and pulmonary capillaritis in the retinoic acid syndrome. *Am J Respir Crit Care Med* 1998;158:1302-5.
- 17 Green RJ, Ruoss SJ, Kraft SA, et al. Pulmonary capillaritis and alveolar hemorrhage: update in diagnosis and management. *Chest* 1996;110:1305-16.
- 18 Leatherman JW. The lung in systemic vasculitis. *Semin Respir Infect* 1988;3:274-88.
- 19 Leatherman JW. Immune alveolar hemorrhage. *Chest* 1987;91:891-7.
- 20 Martinez AJ, Maltby JD, Hurdst DJ. Thrombotic thrombocytopenic purpura seen as pulmonary hemorrhage. *Arch Intern Med* 1983;143:1818-20.
- 21 Golde MJ. Occult pulmonary hemorrhage in leukemia. *BMJ* 1975;2: 166-8.
- 22 Fireman Z, Yust I, Abramov CC. Lethal occult pulmonary hemorrhage in drug-induced thrombocytopenia. *Chest* 1981;79:358-9.
- 23 Gertner E, Lie JT. Pulmonary capillaritis, alveolar hemorrhage and recurrent microvascular thrombosis in primary antiphospholipid syndrome. *J Rheumatol* 1993;20:1224-8.
- 24 Crausman RS, Achenback GA, Pluss WT, et al. Pulmonary capillaritis and alveolar hemorrhage associated with the antiphospholipid syndrome. *J Rheumatol* 1995;22:554-6.
- 25 Leatherman JW, Davies SF, Hoidal JR. Alveolar hemorrhage syndromes: diffuse microvascular lung hemorrhage: an immune and idiopathic disorder. *Medicine* 1984;63:343-61.
- 26 Beechler CR, Enquist RW, Hunt RR, et al. Immunofluorescence of transbronchial lung biopsies in Goodpasture's syndrome. *Am Rev Respir Dis* 1980;121:869-72.
- 27 Matthew TH, Hobbs JB, Kalowski S, et al. Normal renal diagnostic findings in Goodpasture's syndrome. *Ann Intern Med* 1975;82:215-8.
- 28 Abboud RT, Chase WH, Ballon HS, et al. Goodpasture's syndrome: diagnosed by transbronchial biopsy. *Ann Intern Med* 1978;89:635-8.
- 29 Zimmerman CM, Varanasi VR, Hoff B. Goodpasture's syndrome with normal renal function. *Am J Med* 1979;66:163-71.
- 30 Carre PH, Lloveras JJ, Didier A, et al. Goodpasture's syndrome with normal renal function. *Eur Respir J* 1989;2:911-5.
- 31 Hamm H, Niedermeyer J, Krause J, et al. Antibasement membrane antibody disease of the lungs without renal involvement. *Dtsch Med Wochenschr* 1992;117:858-62.
- 32 Tobler A, Schurch E, Altermatt HJ, et al. Antibasement membrane antibody with severe pulmonary hemorrhage and normal renal function. *Thorax* 1991;46:68-70.
- 33 Ekholdt PF, Gulsvik A, Digranes S, et al. Recurrent diffuse pulmonary hemorrhage with minor kidney lesions. *Eur Respir J* 1985;66:353-9.
- 34 Zamora MR, Warner ML, Tuder R, et al. Diffuse alveolar hemorrhage and systemic lupus erythematosus (SLE): clinical presentation, histology, survival and outcome. *Medicine* 1997;76:192-202.
- 35 Elliot ML, Kuhn C. Idiopathic pulmonary hemosiderosis: ultrastructural abnormalities in the capillary walls. *Am Rev Respir Dis* 1970;102:895-904.
- 36 Myers JL, Katzenstein ALA. Microangiitis in lupus-induced pulmonary hemorrhage. *Am J Clin Pathol* 1986;85:552-6.
- 37 Abud-Mendoza C, Diaz-Jouanene E, Alarcon-Segovia D. Fatal pulmonary hemorrhage in systemic lupus erythematosus: occurrence without hemoptysis. *J Rheumatol* 1985;12:558-61.
- 38 Byrd RB, Trunk G. Systemic lupus erythematosus presenting as pulmonary hemosiderosis. *Chest* 1973;64:128-9.
- 39 Gould DB, Soriano RZ. Acute alveolar hemorrhage in lupus erythematosus. *Ann Intern Med* 1975;83:836-7.
- 40 Rodriguez-Iturbe B, Garcia R, Rubio L, et al. Immunohistologic findings in the lung in systemic lupus erythematosus. *Arch Pathol Lab Med* 1977;101:342-4.
- 41 Kauthuria S, Cheifec G. Fatal pulmonary Henoch-Schonlein purpura. *Chest* 1982;82:654-6.
- 42 Churg A, Franklin W, Chan KL, et al. Pulmonary hemorrhage and immune complex deposition in the lung: complications in a patient with systemic lupus erythematosus. *Arch Pathol Lab Med* 1980;104:388-91.
- 43 Markus HS, Clark JV. Pulmonary hemorrhage in Henoch-Schonlein purpura. *Thorax* 1989;44:525-6.
- 44 Kauffmann RH, Hermann WA, Meyer CJ, et al. Circulating IgA-immune complexes in Henoch-Schonlein purpura: a longitudinal study of their relationship to disease activity and vascular deposition of IgA. *Am J Med* 1980;69:859-66.

- 45 Baart de La Falk-Ruyper EH, Kater L, Kuijten RH, *et al.* IgA deposits in cutaneous blood vessel walls and mesangium in Henoch-Schonlein purpura. *Lancet* 1973;ii: 892-3.
- 46 Levinsky R, Barrat T. IgA immune complexes in Henoch-Schonlein purpura. *Lancet* 1979;ii: 1100-3.
- 47 Shichira M, Tsutsumi K, Yamamoto I, *et al.* Diffuse intrapulmonary hemorrhage and renal failure in adult Henoch-Schonlein purpura. *Am J Nephrol* 1987;7:140-2.
- 48 Savige JA, Gallicchio M, Chang L, *et al.* Autoantibodies in systemic vasculitis. *Aust NZ J Med* 1991;21:433-7.
- 49 Hoffman GS, Kerr GS, Leavitt RY, *et al.* Wegener's granulomatosis: an analysis of 158 patients. *Ann Intern Med* 1992;116a: 488-98.
- 50 Bindi P, Mougnot B, Mentre F, *et al.* Necrotizing crescentic glomerulonephritis without significant immune deposits: a clinical and serological study. *Q J Med* 1993;86: 55-68.
- 51 Gross WL, Luderman G, Krefer G, *et al.* Anticytoplasmic antibodies in Wegener's granulomatosis. *Lancet* 1986;ii: 806.
- 52 Andrasz K, Koderisch J, Waldherr R, *et al.* Diagnostic significance of anticytoplasmic antibodies (ACPA/ANCA) in detection of Wegener's granulomatosis and other forms of systemic vasculitis. *Nephron* 1988;49:257-8.
- 53 Falk RJ, Jennette JC. Anti-neutrophil cytoplasmic autoantibodies with specificity for myeloperoxidase in patients with systemic vasculitis and idiopathic necrotizing and crescentic glomerulonephritis. *N Engl J Med* 1988;318:1651-7.
- 54 Goeken JA. Antineutrophil cytoplasmic antibody: a useful serologic marker for vasculitis. *J Clin Immunol* 1991;2:161-74.
- 55 Walters MDS, Savage COS, Dillon MR, *et al.* Antineutrophil cytoplasmic antibody in crescentic glomerulonephritis. *Arch Dis Child* 1988;63:814-7.
- 56 Lai RS, Lin SL, Lai NS, *et al.* Churg-Strauss syndrome presenting with pulmonary capillaritis and diffuse alveolar hemorrhage. *Scand J Rheumatol* 1998;27:230-2.
- 57 Falk RJ, Terrell RS, Charles LA, *et al.* Anti-neutrophil cytoplasmic autoantibodies induce neutrophils to degranulate and produce oxygen radicals in vitro. *Proc Natl Acad Sci USA* 1990;87:4115-9.
- 58 Jennette JC, Falk RJ. Pathogenic potential of anti-neutrophil cytoplasmic antibodies. In: Gross WL, ed. *ANCA associated vasculitides: immunological and clinical aspects*. New York: Plenum Press, 1993: 7-15.
- 59 Groff WL, Schmitt WH, Scernok E. ANCA and associated diseases: immunodiagnostic and pathogenetic aspects. *Clin Exp Immunol* 1993;41:1-12.
- 60 Badesch DB, Zamora MR, Fullerton D, *et al.* Pulmonary capillaritis: a possible histologic form of acute pulmonary allograft rejection. *J Heart Lung Transplant* 1998;17:415-22.
- 61 Schwarz MI, Sutarik JM, Nick JA, *et al.* Pulmonary capillaritis and diffuse alveolar hemorrhage: a primary manifestation of polymyositis. *Am J Respir Crit Care Med* 1995;151:2037-40.
- 62 Schwarz MI, Zamora MR, Hodges TN, *et al.* Isolated pulmonary capillaritis and diffuse alveolar hemorrhage in rheumatoid arthritis and mixed connective tissue disease. *Chest* 1998;113:1609-15.
- 63 Rallenback J, Prinsloo I, Zwi S. Progressive systemic sclerosis complicated by diffuse pulmonary hemorrhage. *Thorax* 1977;32:767-70.
- 64 Griffin MT, Robb JD, Martin JR. Diffuse alveolar hemorrhage associated with progressive systemic sclerosis. *Thorax* 1990;45:903-4.
- 65 Csernok E, Ernst M, Schmitt W, *et al.* Activated neutrophils express proteinase 3 in their plasma membrane in vitro and in vivo. *Clin Exp Immunol* 1994;51:244-50.
- 66 Brouwer E, Huitema MG, Mulder AHL, *et al.* Neutrophil activation in vitro and in vivo in Wegener's granulomatosis. *Kidney Int* 1994;45:1120-31.
- 67 Hoffman GS, Specks V. Antineutrophil cytoplasmic antibodies. *Arthritis Rheum* 1998;41:1521-37.
- 68 Kevil CG, Bullard DC. Roles of leucocyte/endothelial cell adhesion molecules in the pathogenesis of vasculitis. *Am J Med* 1999;106:677-87.
- 69 Savage COS, Portinger BE, Gaskin G, *et al.* Autoantibodies developing to myeloperoxidase and proteinase 3 in systemic vasculitis stimulate neutrophil cytotoxicity toward cultured endothelial cells. *Am J Pathol* 1992;141:335-42.
- 70 Mayer WJ, Schwarting A, Meyer Zum Buschenfelde KH. Cytotoxic effect of antibodies to proteinase 3 (c-ANCA) on human endothelial cells. *Clin Exp Immunol* 1994;97:458-65.
- 71 Tomer Y, Gilburg B, Blank M, *et al.* Characterization of biologically active antineutrophil cytoplasmic antibodies induced in mice. Pathogenetic role in experimental vasculitis. *Arthritis Rheum* 1995;38:1375-81.
- 72 Blank M, Tomer Y, Stein M, *et al.* Immunization with antineutrophil cytoplasmic antibody (ANCA) in the production of mouse ANCA and perivascular lymphocyte infiltration. *Clin Exp Immunol* 1995;102:120-30.
- 73 Jenne DE, Frohlich L, Hummel AM, *et al.* Cloning and functional expression of the murine homologue of proteinase 3; implications for the design of murine models of vasculitis. *FEBS Lett* 1997;408:187-90.
- 74 Eagen JW, Memoli VA, Roberts JL, *et al.* Pulmonary hemorrhage in systemic lupus erythematosus. *Medicine (Baltimore)* 1978;57:545-60.
- 75 Gertner E. Diffuse alveolar hemorrhage in the antiphospholipid syndrome: spectrum of disease and treatment. *J Rheumatol* 1999;26:805-7.
- 76 Martinez JS, Kohler PF. Variant "Goodpasture's syndrome?" *Ann Intern Med* 1971;75:67-9.
- 77 Della Rossa A, Trevisiani G, Bombardieri S. Cryoglobulins and cryoglobulinemia. *Clin Rev Allergy Immunol* 1998;249: 249-64.
- 78 Clinicopathologic Conference. Proliferative glomerulonephritis and pulmonary hemorrhage. *Am J Med* 1973;55: 199-210.
- 79 Lewis EJ, Schur PH, Busch GJ, *et al.* Immunologic features of a patient with glomerulonephritis and pulmonary hemorrhage. *Am J Med* 1973;54:507-13.
- 80 Leatherman JW, Sibley RK, Davies SF. Diffuse intrapulmonary hemorrhage and glomerulonephritis unrelated to antglomerular basement membrane antibody disease. *Am J Med* 1982;72:401-6.
- 81 Kjellstrand CM, Simmons RL, Vraga VM, *et al.* Acute fulminant Wegener's granulomatosis: therapy with immunosuppression, hemodialysis and renal transplantation. *Arch Intern Med* 1974;34:40-3.
- 82 Stokes TC, McCann BG, Rose RT, *et al.* Acute fulminating intrapulmonary hemorrhage in Wegener's granulomatosis. *Thorax* 1982;37:315-6.
- 83 Travis WD, Carpenter HA, Lie ST. Diffuse pulmonary hemorrhage: an uncommon manifestation of Wegener's granulomatosis. *Am J Surg Pathol* 1987;11:702-8.
- 84 Lendud C, DeVuyt RJ, Dupont E, *et al.* Wegener's granulomatosis presenting as acute respiratory failure with anti-neutrophil cytoplasmic antibodies. *Chest* 1989;96:345-7.
- 85 Travis WD, Hoffman GS, Leavitt RV, *et al.* Surgical pathology of the lung in Wegener's granulomatosis: a review of 87 open lung biopsies from 67 patients. *Am J Surg Pathol* 1991;15:315-33.
- 86 Cordier JR, Valey RED, Buillevin L, *et al.* Pulmonary Wegener's granulomatosis: a clinical and imaging study of 77 cases. *Chest* 1990;97:906-12.
- 87 Haworth SJ, Savage COS, Carr D, *et al.* Pulmonary hemorrhage complicating Wegener's granulomatosis and microscopic polyarteritis. *BMJ* 1985;290:1775-8.
- 88 Brandwein S, Esdale J, Danoff D, *et al.* Wegener's granulomatosis: clinical features and outcome in 13 patients. *Arch Intern Med* 1983;143:476-9.
- 89 Sanchez-Masigues J, Etensohn DB. Case report: alveolar hemorrhage in Wegener's granulomatosis. *Am J Med Sci* 1989;297:390-3.
- 90 Case records of the Massachusetts General Hospital (case #25-1989). *N Engl J Med* 1989;320:1677-86.
- 91 Yoshimura N, Matsubara O, Tamora A, *et al.* Wegener's granulomatosis associated with diffuse pulmonary hemorrhage. *Acta Pathol Jpn* 1992;42:637-57.
- 92 Gaudin PB, Askin FB, Falk RJ, *et al.* The pathologic spectrum of pulmonary lesions in patients with antineutrophil cytoplasmic antibodies specific for antiproteinase 3 and antimyeloperoxidase. *Am J Clin Pathol* 1995;104: 7-16.
- 93 Mignon F, Ronco PM. Necrotizing crescentic glomerulonephritis without significant immune deposits: a clinical and serological study. *Q J Med* 1993;86:55-68.
- 94 Savige JA, Gallicchio M, Change L, *et al.* Autoantibodies in systemic vasculitis. *Aust NZ J Med* 1991;21:433-7.
- 95 Niles JL, Bottinger EP, Saurina GR, *et al.* The syndrome of lung hemorrhage is usually an ANCA-associated condition. *Arch Intern Med* 1996;156:440-5.
- 96 Gross WL, Luderman G, Krefer G, *et al.* Anticytoplasmic antibodies in Wegener's granulomatosis. *Lancet* 1986;ii: 806.
- 97 Andrasz K, Koderische J, Waldherr R, *et al.* Diagnostic significance of anticytoplasmic antibodies (ACPA/ANCA) in detection of Wegener's granulomatosis and other forms of systemic vasculitis. *Nephron* 1988;49:257-8.
- 98 Falk RJ, Jennette JC. Anti-neutrophil cytoplasmic autoantibodies with specificity for myeloperoxidase in patients with systemic vasculitis and idiopathic necrotizing and crescentic glomerulonephritis. *N Engl J Med* 1991;21:433-7.
- 99 Goeken JA. Antineutrophil cytoplasmic antibody: a useful serologic marker for vasculitis. *J Clin Immunol* 1991;2:161-74.
- 100 Case Records of the Massachusetts General Hospital (case #12-1986). *N Engl J Med* 1986;314:834-44.
- 101 Hoffman GS, Kerr GS, Leavitt RY, *et al.* Wegener's granulomatosis: an analysis of 158 patients. *Ann Intern Med* 1992;116:488-98.
- 102 Odeh M, Best LA, Kerner A, *et al.* Localized Wegener's granulomatosis relapsing as diffuse massive intra-alveolar hemorrhage. *Chest* 1993;104:955-6.
- 103 Case records of the Massachusetts General Hospital (case #52-1993). *N Engl J Med* 1993;329:2019-26.
- 104 Imoto EM, Lombard CM, Sachs DPI. Pulmonary capillaritis and hemorrhage: a clue to the diagnosis of systemic necrotizing vasculitis. *Chest* 1989;96:927-8.
- 105 Zashin S, Pator R, Fortin D. Microscopic polyarteritis: a forgotten etiology of hemoptyses and rapidly progressive glomerulonephritis. *Ann Rheum Dis* 1990;49:53-6.
- 106 Doebbling BN, Bonsib SM, Walther WP. Pulmonary-renal syndrome with "triad" involvement due to small vessel vasculitis. *J Rheumatol* 1990;17:1087-90.
- 107 Savage COS, Winearls CG, Evans DV, *et al.* Microscopic polyarteritis: presentation, pathology, and prognosis. *Q J Med* 1985;56:467-83.
- 108 Bocanegra TS, Espinoza LR, Vasey FB, *et al.* Pulmonary hemorrhage in systemic necrotizing vasculitis associated with hepatitis B. *Chest* 1981;80:102-3.

- 109 Sanchez M, Bosch X, Martinez C, *et al.* Idiopathic pulmonary-renal syndrome with antiproteinase 3 antibodies. *Respiration* 1994;61:295-9.
- 110 Leaker B, Cambridge G, du Bois RM. Idiopathic pulmonary hemosiderosis: a form of microscopic polyarteritis. *Thorax* 1992;47:988-90.
- 111 Niles JL, Bottinger EP, Saurina GR, *et al.* The syndrome of lung hemorrhage and nephritis is usually an ANCA-associated condition. *Arch Intern Med* 1996;156:440-5.
- 112 Gaudin PB, Askin FB, Falk RJ, *et al.* The pathologic spectrum of pulmonary lesions in patients with anti-neutrophil cytoplasmic autoantibodies specific for proteinase 3 and myeloperoxidase. *Am J Clin Pathol* 1995;104:7-16.
- 113 Maatem JC, Caspe FM, Franssen MD, *et al.* Respiratory failure in ANCA associated vasculitis. *Chest* 1996;110:357-62.
- 114 Lhote F, Guillevi L. Polyarteritis nodosa, microscopic polyangiitis and Churg-Strauss syndrome. *Semin Respir Crit Care Med* 1998;19:27-45.
- 115 Guillevi L, Durand-Gasselien B, Cevallosse T, *et al.* Microscopic polyangiitis: clinical and laboratory findings in 85 patients. *Arthritis Rheum* 1999;42:421-30.
- 116 Hall JB, Wadham B, Wood CJ, *et al.* Vasculitis and glomerulonephritis: a subgroup with an antineutrophil antibody. *Aust NZ J Med* 1984;14:277-8.
- 117 Thomashow BM, Felton CP, Navarrio C. Diffuse intrapulmonary hemorrhage, renal failure and a systemic vasculitis: a case report and review of the literature. *Am J Med* 1980;68:299-304.
- 118 Nada AR, Torres VE, Ryu JH, *et al.* Pulmonary fibrosis as an unusual clinical manifestation of a pulmonary-renal vasculitis in elderly patients. *Mayo Clin Proc* 1990;65:847-56.
- 119 Menchaca JA, Boris G, Wilson CB. Pulmonary hemorrhage: unusual manifestations of systemic lupus erythematosus (SLE). *Kidney Int* 1976;10:505.
- 120 Kuhn C. Systemic lupus erythematosus in a patient with ultrastructural lesions of the pulmonary capillaries previously reported in the review as due to idiopathic pulmonary hemosiderosis. *Am Rev Respir Dis* 1972;106:931-2.
- 121 Marino CT, Pertschuk LP. Pulmonary hemorrhage in systemic lupus erythematosus. *Arch Intern Med* 1981;141:201-3.
- 122 Matthay RA, Schwarz MI, Petty TL, *et al.* Pulmonary manifestations of systemic lupus erythematosus: review of twelve cases of acute lupus pneumonitis. *Medicine (Baltimore)* 1975;54:397-404.
- 123 Mintz G, Galindo LF, Fernandez-Diez J, *et al.* Acute massive pulmonary hemorrhage in systemic lupus erythematosus. *J Rheumatol* 1978;5:39-50.
- 124 Onomura K, Nakata H, Tanaka Y, *et al.* Pulmonary hemorrhage in patients with systemic lupus erythematosus. *J Thorac Imaging* 1991;6:57-61.
- 125 Schwab EP, Schumacher HR, Feundlich B, *et al.* Pulmonary alveolar hemorrhage in systemic lupus erythematosus. *Semin Arthritis Rheum* 1993;23:8-15.
- 126 Carette S, Macher AM, Nussbaum A, *et al.* Severe, acute pulmonary disease in patients with systemic lupus erythematosus: ten years experience at the National Institutes of Health. *Semin Arthritis Rheum* 1984;14:52-9.
- 127 Herman PG, Balikian JP, Seltzer SE, *et al.* The pulmonary renal syndrome. *AJR* 1979;119:1141-8.
- 128 Millman RP, Cohen TB, Levinson AL, *et al.* Systemic lupus erythematosus complicated by acute pulmonary hemorrhage: recovery following plasmapheresis and cytotoxic therapy. *J Rheumatol* 1981;8:1021-3.
- 129 Torralbo A, Herrero JA, Portoles J, *et al.* Alveolar hemorrhage associated with anti-neutrophil cytoplasmic antibodies in rheumatoid arthritis. *Chest* 1994;104:1590-2.
- 130 Ognibene AJ, Dito WR. Rheumatoid disease with unusual pulmonary manifestations. *Arch Intern Med* 1966;116:567-70.
- 131 Smith BS. Idiopathic pulmonary hemosiderosis and rheumatoid arthritis. *BMJ* 1966;1:1403-6.
- 132 Naschitz JE, Yeshurun D, Scharf Y, *et al.* Recurrent massive alveolar hemorrhage, crescentic glomerulonephritis and necrotizing vasculitis in a patient with rheumatoid arthritis. *Arch Intern Med* 1989;149:406-8.
- 133 Rallenback J, Prinsloo I, Zwi S. Progressive systemic sclerosis complicated by diffuse pulmonary hemorrhage. *Thorax* 1977;32:767-70.
- 134 Griffin MT, Robb JD, Marti JR. Diffuse alveolar hemorrhage associated with progressive systemic sclerosis. *Thorax* 1990;45:903-4.
- 135 Nishi K, Myou S, Ooka T, *et al.* Diffuse cutaneous systemic sclerosis associated with pan-serositis, disseminated intravascular coagulation and diffuse alveolar hemorrhage. *Respir Med* 1994;88:471-3.
- 136 Gertner E. Diffuse alveolar hemorrhage in the antiphospholipid syndrome: spectrum of disease and treatment. *J Rheumatol* 1999;26:805-7.
- 137 Lynch JP III, McLune WJ. Immunosuppressive and cytotoxic pharmacotherapy for pulmonary disorders. *Am J Respir Crit Care Med* 1997;155:395-420.
- 138 Hoffman GS, Kerr GS, Leavitt RY, *et al.* Wegener's granulomatosis: an analysis of 158 patients. *Ann Intern Med* 1992;116:488-98.
- 139 Fauci AS, Haynes BF, Katz P, *et al.* Wegener's granulomatosis: prospective clinical and therapeutic experience with 85 patients for 21 years. *Ann Intern Med* 1983;98:76-85.
- 140 Taylor HG, Smaata A. Treatment of vasculitis. *Br J Clin Pharmacol* 1993;35:93-104.
- 141 Godeau B, Mainardi JL, Roudot-Thoraval F, *et al.* Factors associated with *Pneumocystis carinii* pneumonia in Wegener's granulomatosis. *Ann Rheum Dis* 1995;54:991-4.
- 142 Ognibene F, Shelhamer JH, Hoffman GS, *et al.* *Pneumocystis carinii* pneumonia: a major complication of immunosuppressive therapy in patients with Wegener's granulomatosis. *Am J Respir Crit Care Med* 1995;151:795-9.
- 143 Huynh DU, Gantenbein H, Binswanger U. *Pneumocystis carinii* pneumonia during immunosuppressive therapy for antineutrophil cytoplasmic autoantibody positive vasculitis. *Arch Intern Med* 1995;155:872-4.
- 144 Talar-Williams C, Hijazi VM, McCellan M, *et al.* Cyclophosphamide-induced cystitis and bladder cancer in patients with Wegener's granulomatosis. *Ann Intern Med* 1996;124:477-84.
- 145 Capizzi RL, Bertino JR. Methotrexate therapy of Wegener's granulomatosis. *Ann Intern Med* 1971;74:74-9.
- 146 Sneller MC, Hoffman GW, Talar-Williams C, *et al.* An analysis of forty-two Wegener's granulomatosis patients treated with methotrexate and prednisone. *Arthritis Rheum* 1995;38:608-13.
- 147 Rees AJ, Pusey C. Plasma exchange in systemic vasculitis. *Neth J Med* 1990;36:103-6.
- 148 Lewis EJ, Hunsicker LG, Lan SP, *et al.* A controlled trial of plasmapheresis therapy in severe lupus nephritis. *N Engl J Med* 1992;326:1373-9.
- 149 Lockwood CM, Rees AJ, Pearson TA, *et al.* Immunosuppression and plasma exchange in the treatment of Goodpasture's syndrome. *Lancet* 1976;i: 711-5.
- 150 Keller F, Offerman G, Schultz EG, *et al.* Membrane plasma exchange in Goodpasture's syndrome. *Am J Med* 1984;287:32-6.
- 151 Rosenblatt SG, Knight W, Bannayan GA, *et al.* Treatment of Goodpasture's syndrome with plasmapheresis. A case report and review of the literature. *Am J Med* 1979;66:689-96.
- 152 Erickson SB, Kurtz SB, Donadio JV, *et al.* Use of combined plasmapheresis and immunosuppression in the treatment of Goodpasture's syndrome. *Mayo Clin Proc* 1979;54:714-20.
- 153 Shumack KH, Rock GA. Therapeutic plasma exchange. *N Engl J Med* 1984;310:762-71.
- 154 Erickson RW, Franklin WA, Emlen W. Treatment of hemorrhagic lung pneumonitis with plasmapheresis. *Semin Arthritis Rheum* 1994;24:114-23.
- 155 Euler HH, Guillevin L. Plasmapheresis and subsequent pulse cyclophosphamide in severe systemic lupus erythematosus. *Ann Intern Med* 1994;145:296-302.
- 156 Jayne DR, Black CM, Davies M, *et al.* Treatment of systemic vasculitis with pooled intravenous immunoglobulin. *Lancet* 1991;337:1137-9.
- 157 Jayne DR, Exnault V, Lockwood CM. ANCA anti-idiotype antibodies and the treatment of systemic vasculitis with intravenous immunoglobulin. *J Autoimmunity* 1993;6:207-19.
- 158 Tusso P, Moudgil A, Hay J, *et al.* Treatment of antineutrophil cytoplasmic autoantibody-positive systemic vasculitis and glomerulonephritis with pooled intravenous gammaglobulin. *Am J Kidney Dis* 1992;30:504-8.
- 159 Richter C, Schnabel A, Csernok E, *et al.* Treatment of Wegener's granulomatosis with intravenous immunoglobulin. *Adv Exp Med Biol* 1993;336:487-9.
- 160 Pall AA, Varaganam M, Adu D, *et al.* Anti-idiotype activity against anti-myeloperoxidase antibodies in pooled human immunoglobulin. *Clin Exp Immunol* 1994;95:257-62.
- 161 Lockwood CM, Thiru S, Steward S, *et al.* Treatment of refractory Wegener's granulomatosis with humanized monoclonal antibodies. *Q J Med* 1996;89:903-12.