

## Lymphangioliomyomatosis: clinical features, management and basic mechanisms

Simon Johnson

Division of  
Respiratory Medicine,  
University of  
Nottingham, City  
Hospital, Hucknall  
Road, Nottingham  
NG5 1PB, UK  
S Johnson

Lymphangioliomyomatosis, a rare disease of unknown aetiology, affects women only. It mainly involves the lungs where, as its name suggests, lymphatics (*lymph*), blood vessels (*angio*), and airways are surrounded by smooth muscle (*leiomyo*) proliferation. It is characterised by progressive dyspnoea, haemoptysis, pneumothorax, and chylous pleural effusions and runs a variable course culminating usually in respiratory failure.<sup>1,2</sup> Lymph nodes in the abdomen and pelvis may be involved and up to half the patients have renal angiomyolipomas. The disease usually arises spontaneously although it also occurs in some patients with tuberous sclerosis.<sup>3</sup>

Much of our knowledge of this unusual disorder is anecdotal, coming from case reports and reviews of patients attending tertiary referral centres, which may not represent the full spectrum of the disease. This will change over the next few years as patient registries are being compiled for research purposes in the United Kingdom, United States, and France. This approach, coupled with recent advances in the cell biology of lymphangioliomyomatosis, will it is hoped improve management and the outcome for patients. This article will cover the clinical features and natural history of isolated lymphangioliomyomatosis, discuss issues in diagnosis and management, and finally review what is known of the aetiology and cell biology of the disease.

### Clinical features, diagnosis, and management

#### INCIDENCE AND DEMOGRAPHIC FEATURES

The reported prevalence of lymphangioliomyomatosis is around one per million in the United Kingdom,<sup>4</sup> France,<sup>5</sup> and the United States, although the true prevalence is likely to be greater. The disease is well described in Asia<sup>6</sup> although data on prevalence are not available.

Lymphangioliomyomatosis is exclusively confined to women, the mean age of onset being 34 years.<sup>1,2,6–8</sup> Presentation after the menopause is very unusual, occurring in only eight of 186 patients in the larger series,<sup>1,2,4,6–8</sup> six of whom were taking oestrogen containing hormone replacement therapy. This fits with evidence suggesting that oestrogen administration<sup>9</sup> and pregnancy<sup>10–12</sup> may accelerate disease progression whereas oophorectomy and progesterone<sup>2,4</sup> may reduce it (see below).

#### PATHOLOGICAL FEATURES

The lung in lymphangioliomyomatosis contains numerous cysts, ranging in diameter from millimetres to centimetres,<sup>1</sup> and these are responsible for the pneumothoraces and the striking appearance of blebs over the lung surface (fig 1). Infiltration of lung and pleural lymphatics causes obliteration and dilatation of the lymphatic channels leading to lymph stasis, chyloptysis, and septal lines on the chest radiograph. The thoracic duct is often thickened and formed of multiple narrow channels leading to chylous pleural effusions and ascites. Pulmonary vascular occlusion can cause

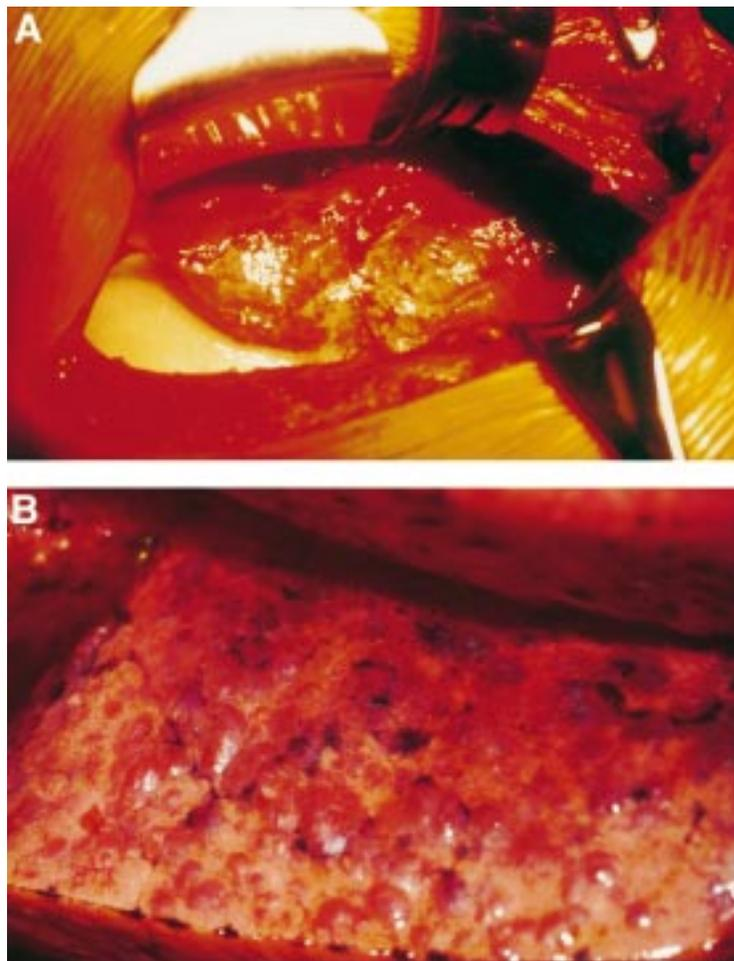

Figure 1 (A) Thoracotomy showing abnormal lung surrounded by a chylous collection. (B) Close up of the lung showing the characteristic appearance of multiple blebs.

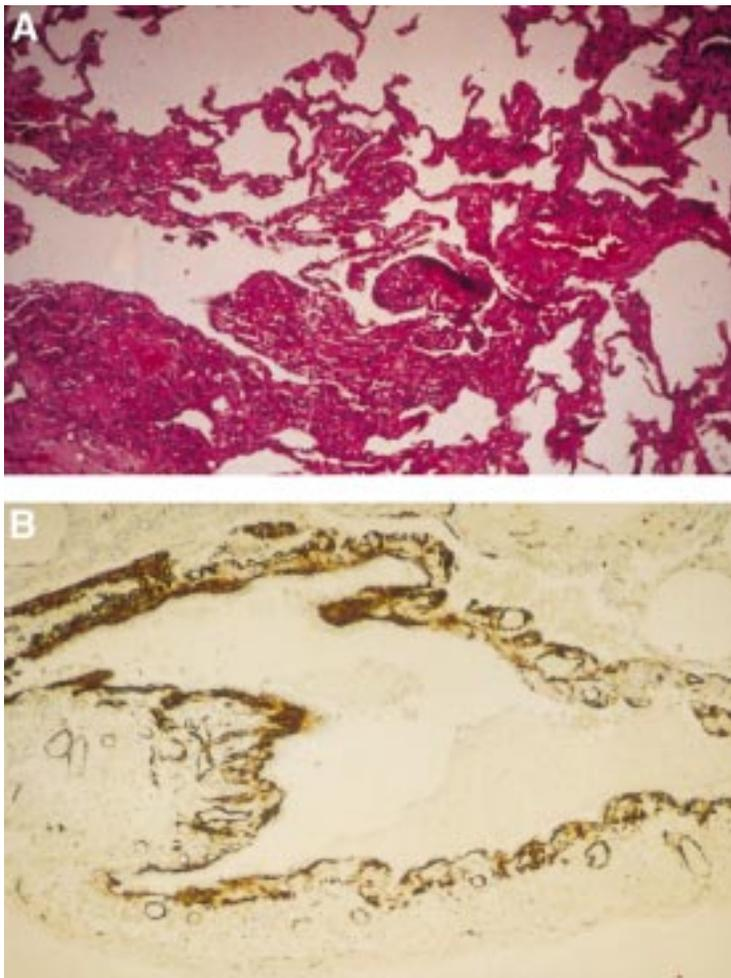

Figure 2 Photomicrographs showing nodular proliferation of abnormal smooth muscle and cysts in (A) a lung biopsy specimen stained with haematoxylin and eosin and (B) brown HMB 45 positive LAM cells lining a cystic space.

pulmonary haemorrhage, haemoptysis, and haemosiderosis.<sup>1</sup>

Microscopically the lungs are characterised by cystic air spaces and a nodular proliferation of abnormal smooth muscle cells (LAM cells). In early lesions LAM cells accumulate in the alveolar walls, collagen and elastic fibres are partially degraded, and oedema, haemorrhage and haemosiderin laden macrophages are seen around the alveoli.<sup>13 14</sup> With more advanced disease the nodules are larger and associated with compact collagen bundles whereas oedema, haemorrhage, and macrophages are less prominent.

The thin walled cysts are lined by flattened epithelial and ciliated bronchiolar epithelial cells<sup>14</sup> and are thought to be formed by the amalgamation of damaged alveoli, probably as a result of uncontrolled proteolytic activity.<sup>13 14</sup> The nodules surround and may jut into the cysts, alveoli, and bronchioles causing thickening of the small airway walls, often in an irregular fashion (fig 2). LAM cells appear to be of smooth muscle origin since they stain for vimentin, desmin, and  $\alpha$ -smooth muscle actin,<sup>15-17</sup> and myofilaments are seen on electron microscopy. The cells also display features that are not typical of muscle cells—namely, multiple indented round nuclei, a prominent

endoplasmic reticulum, microfilament bundles with dense bodies, numerous electron dense membrane bound granules<sup>13 18</sup>—and they characteristically stain with the monoclonal antibody HMB 45.<sup>19 20</sup> There appear to be three forms of LAM cell according to their microscopic appearance, large spindle shaped cells, smaller cells with little cytoplasm, and epithelioid cells.<sup>14</sup> Interestingly, the three cell types also have differing immunophenotypes which suggests that they have different functions.<sup>13 14</sup> Receptors for oestrogen and/or progesterone are found on cells from roughly half the patients.<sup>21-24</sup> The significance of these findings is uncertain and is discussed below.

Angiomyolipomas are rare mesenchymal tumours containing smooth muscle, fat and blood vessels, which also contain HMB 45 positive smooth muscle cells.

#### CLINICAL FEATURES

Patients with lymphangioliomyomatosis present most commonly with dyspnoea (59%), pneumothorax (49%), and cough (39%) according to the larger series.<sup>1 2 3 6 25</sup> Chest pain (22%), chylous pleural effusions (13%), haemoptysis (18%), and wheeze are less common. Chyloptysis, presenting as white, sticky sputum, may occur<sup>7</sup> and, following pleurodesis, patients may complain of occasional gurgling in their chest (possibly due to ruptured cysts). Extrapulmonary features include lymph node masses, cystic soft tissue masses,<sup>26 27</sup> and chylous ascites in up to a third of patients.<sup>1 25</sup> Uterine fibroids (leiomyomas)<sup>8</sup> and renal angiomyolipomas<sup>28 29</sup> are also seen; angiomyolipomas are often asymptomatic although bleeding may occur (see below).

The natural history of lymphangioliomyomatosis is of progressive airflow obstruction leading to respiratory failure and cor pulmonale.<sup>1</sup> The rate of progression is highly variable between patients, ranging from a rapid decline over a few years<sup>1</sup> to a more indolent disease over two or three decades.<sup>2 30</sup> In a review of 47 patients with lymphangioliomyomatosis in the UK the mean fall in forced expiratory volume in one second (FEV<sub>1</sub>) was 118 ml/year although there was marked variability between patients.<sup>4</sup> Two thirds of women will develop a pneumothorax and these were recurrent in more than two thirds of our patients. Chylous pleural effusions occur in a fifth of patients.<sup>5</sup>

Estimates of life expectancy in lymphangioliomyomatosis are still relatively uncertain as previous figures were based on series from tertiary referral centres and the advent of CT scanning may enable the diagnosis to be made earlier. The most recent series reports a 10 year survival of 79%<sup>5</sup> but some caution is needed since case ascertainment will inevitably favour those with a better prognosis.

Lung function tests in patients with lymphangioliomyomatosis show a variety of abnormalities with airflow obstruction and impaired gas transfer the predominant features. Restrictive lung defects are sometimes seen but usually in combination with airflow obstruction and often as the result of pleural

effusions, pleurectomy, or thoracotomy.<sup>1 6 31 32</sup> Lung function is occasionally normal at presentation<sup>6 32</sup> but disease progression is associated with increased airflow obstruction and impaired gas transfer.<sup>25</sup>

#### DIAGNOSIS

Because lymphangioliomyomatosis often presents with dyspnoea and airflow obstruction, the diagnosis is often missed initially. The mean interval between onset of symptoms and diagnosis was over four years in our series (range 0–25 years) and the picture is similar elsewhere.<sup>2</sup> The diagnosis should be suspected in women when dyspnoea or asthma is associated with a pneumothorax, haemoptysis or abnormal chest radiograph, when emphysema has been diagnosed without a history of smoking or  $\alpha_1$ -antitrypsin deficiency, or when interstitial lung disease occurs with airflow obstruction.

Open lung biopsy has been the gold standard for the diagnosis of lymphangioliomyomatosis. The sensitivity and specificity of histological analysis has improved considerably with the use of the monoclonal antibody HMB 45 which, in the lung, will only stain LAM cells<sup>19 20</sup> thus excluding conditions which may mimic lymphangioliomyomatosis such as metastatic endometrial sarcoma.<sup>33</sup> Open lung biopsy can determine the hormone receptor status of LAM cells and whether smooth muscle proliferation or cystic change predominates but, as the clinical significance of these findings is uncertain, they do not alone justify taking open lung biopsy specimens. Transbronchial biopsy specimens in conjunction with HMB 45 staining can be sufficient to make a diagnosis of lymphangioliomyomatosis.<sup>20</sup>

The plain radiograph may be normal initially but, as the disease progresses, reticular shadowing and cystic changes develop whilst lung volumes are either preserved or increased (fig 3).<sup>31 34</sup> The association of large lungs and diffuse shadowing on the plain radiograph may also be seen in Langerhans' cell histiocytosis, sarcoidosis, and extrinsic allergic alveolitis. The appearances on high resolution computerised tomographic (HRCT) scanning are characteristic and striking with thin walled cysts 2–20 mm or more in diameter distributed throughout the lung fields (fig 3).<sup>31 34</sup> Other features include occasional hilar and mediastinal nodes and alveolar shadowing, which may represent haemorrhage, in up to 60% of scans.<sup>6 25 34</sup> The main radiological differential diagnosis is Langerhans' cell histiocytosis which, unlike lymphangioliomyomatosis, usually has a nodular appearance at least in the early stages and it spares the costophrenic angles.<sup>35</sup>

Because the CT findings in lymphangioliomyomatosis are so distinctive, many physicians do not necessarily resort to open lung biopsy to make the diagnosis. This strategy is probably reasonable if the CT appearance is classical and the history is fully consistent with lymphangioliomyomatosis; the finding of renal angiomyolipomas or a chylous effusion obviously strengthens the diagnosis. In prac-

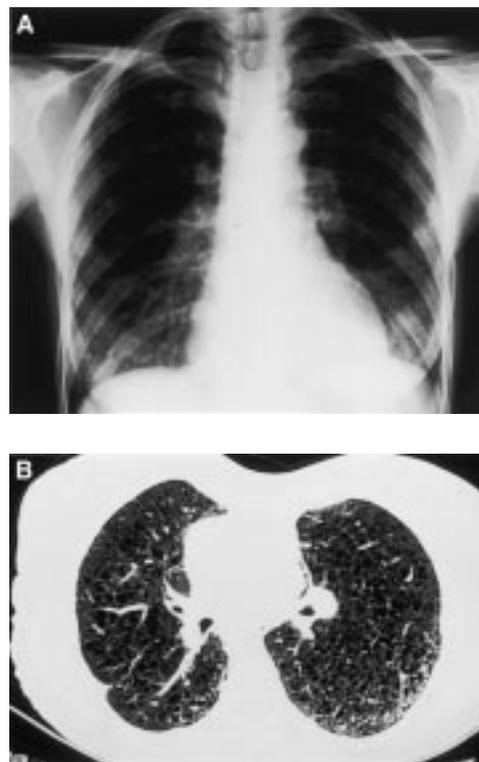

Figure 3 (A) Chest radiograph showing a reticular pattern which appears most prominent at the bases. (B) High resolution CT scan showing the classical findings of multiple thin walled cysts evenly distributed throughout the lung fields; the intervening parenchyma appears normal.

tice, lung tissue often becomes available when patients undergo surgery for pneumothorax or chylous effusion.

#### MANAGEMENT

##### Supportive treatment

Patients with lymphangioliomyomatosis and airflow obstruction are often helped by inhaled  $\beta$  agonists and a trial of treatment is warranted. Half the patients in our study were taking a  $\beta$  agonist and over half of those tested had more than 10% reversibility.<sup>36</sup> Pneumothorax should be managed conventionally but, as it is more likely to be recurrent, bilateral, and less responsive to conservative measures, surgeons should be involved at an early stage. Recurrent pneumothorax will require pleural abrasion, talc or chemical pleurodesis, or pleurectomy. The possibility that patients may be considered for lung transplantation in the future needs to be borne in mind as all three procedures increase the risk of bleeding at the time of transplantation. Most patients now receive single lung transplants and, although full pleurectomy should be avoided if possible, neither pleurodesis nor limited pleurectomy precludes single or double lung transplantation. It may be advisable to consult a transplantation team prior to undertaking surgical pleural procedures, although decisions on treatment for the pneumothorax must be based primarily on the clinical needs of the patient at the time.

Chylous pleural effusions resulting from obstruction of the thoracic duct may require drainage, although this results in loss of protein and lymphocytes. Lymph formation can be

reduced by dietary modification, either substituting dietary fat with medium chain triglycerides (which are carried in venous blood rather than lymphatics<sup>37</sup>) or a low fat diet. In practice a medium chain triglyceride diet is fairly unpalatable and a low fat diet may be more acceptable. Anecdotal reports suggest that patients with chylous collections are more likely to benefit from progesterone treatment.<sup>2</sup> Pleurodesis and pleurectomy have been effective in troublesome cases of recurrent effusions and have been used satisfactorily in combination with thoracic duct ligation in two patients.

Patients often feel isolated when given the diagnosis of a rare disease and patient groups can be a helpful source of information and support, particularly when newly diagnosed. The LAM Trust (UK) and the LAM Foundation (USA) have been set up by and for patients with lymphangioliomyomatosis and contact numbers are given at the end of this article. Both provide fact sheets for patients which may also be of use to doctors looking after patients.

#### *Hormone therapy*

Lymphangioliomyomatosis is thought to be hormonally dependent and hormonal manipulation in the form of progesterone supplementation or anti-oestrogen measures has been widely used. There have been no controlled trials of treatment, however, and approaches vary considerably between countries. Data on the response to therapy come from case reports, a meta-analysis of 12 patients,<sup>38</sup> and a retrospective assessment from three large series covering 128 patients, although only a small proportion had data suitable for analysis and the outcome measures were different in each study.<sup>2 4 6</sup> As case reports are likely to over-represent treatment successes, more weight has been given to data from the larger series.

**Progesterone:** Progesterone is the treatment used most commonly in the UK and is usually given as intramuscular depot medroxyprogesterone 400–800 mg/month or, less frequently, as oral progesterone, 10–20 mg/day. The pharmacokinetics of the two preparations are quite different with plasma progesterone levels showing large fluctuations after each oral dose. Following intramuscular treatment plasma levels are threefold higher than with oral treatment, show little fluctuation, and continue to rise smoothly over the first few months but then plateau.<sup>39 40</sup>

The evidence that progesterone is effective in lymphangioliomyomatosis is probably better than for other forms of treatment but it is still weak. In the three large retrospective studies performed to date<sup>2 4 6</sup> 32 patients had taken a mean daily dose of at least 10 mg progesterone orally or intramuscularly and in 15 patients the disease was thought to have improved or stabilised. In our retrospective review the mean decline in FEV<sub>1</sub> appeared to be less in patients taking progesterone than in those receiving no treatment, although we cannot exclude the possibility that the findings were due to differences in baseline lung function or selection bias. In the meta-analysis of case reports

progesterone treatment was considered successful in four of the eight patients.

**Oophorectomy:** Surgical oophorectomy is used to treat lymphangioliomyomatosis<sup>38 41</sup> although it has often been combined with progesterone<sup>42 43</sup> and/or tamoxifen.<sup>44</sup> Although it appeared to be the most successful intervention in the meta-analysis with some improvement in five of seven evaluable patients,<sup>38</sup> only six patients in two of the larger studies<sup>2 6</sup> had an oophorectomy alone of whom none improved although three appeared to stabilise. Chemical oophorectomy with gonadotrophin releasing hormone agonists<sup>45</sup> has been used alone<sup>46</sup> and in conjunction with other treatments but there are few data to assess its value.

**Tamoxifen:** The evidence for using tamoxifen as a single agent in lymphangioliomyomatosis is weak. It has been found to stabilise the disease in five of 13 cases<sup>2 6</sup> but to exacerbate it in others.<sup>47</sup> Tamoxifen is a partial agonist at the oestrogen receptor and the newer full oestrogen receptor antagonists or aromatase inhibitors which block oestrogen synthesis may be more effective.

Occasional case reports have suggested benefit in response to other treatments including interferon- $\alpha$ <sup>38</sup> and somatostatin<sup>49</sup> but these are difficult to assess.

Trying to assess the value of treatment from retrospective surveys is unsatisfactory and prone to bias. Patients show transient fluctuation in symptoms and lung function when taking no treatment, making assessment of anecdotal reports difficult. Overall the evidence suggests that progesterone is the drug most likely to be of benefit although many patients do not respond. When it should be started and whether it should be given intramuscularly or orally is also uncertain. It is difficult to recommend tamoxifen on the available evidence and too few patients have had surgical oophorectomy alone to justify recommending this treatment. Gonadotrophin releasing hormone agonists are a possible alternative to surgical oophorectomy although there are few data on their use. Although the rarity of lymphangioliomyomatosis makes new treatments difficult to evaluate, a randomised placebo controlled trial of progesterone in women with well preserved lung function would be possible with international collaboration and would seem to be the best way to make progress.

#### *Lung transplantation*

Lung transplantation, mainly of single lungs, has been carried out successfully in patients with end stage lymphangioliomyomatosis and in a review of 59 cases worldwide the actuarial survival at two years (58%) was similar to the figures following transplantation for other lung diseases.<sup>25</sup> The main problems relating to lymphangioliomyomatosis or previous pleurectomy were intraoperative haemorrhage, resulting in one death and two repeat thoracotomies, and postoperative chylothorax and spontaneous pneumothorax in the native lung.<sup>25</sup> Recurrent lymphangioliomyomatosis has occurred in three cases in the donor lung (all male)<sup>50–52</sup> and in one case this was confirmed with HMB

45 (a useful technique to differentiate recurrent disease from obliterative bronchiolitis).

#### Pregnancy

Patients with lymphangioleiomyomatosis are young and many wish to become pregnant. Although some patients have had uncomplicated pregnancies, several case reports suggest that pregnancy can exacerbate lymphangioleiomyomatosis.<sup>10-12</sup> Our findings support this since, amongst the seven pregnancies that occurred when or after the diagnosis of lymphangioleiomyomatosis was made, five were complicated by a pneumothorax or chylous effusion requiring intercostal drainage and three required surgery.<sup>53</sup> Patients should be warned that pregnancy may be associated with a higher incidence of respiratory complications and deterioration in their disease.<sup>53</sup>

#### Renal angiomyolipoma

Although renal angiomyolipomas are present in about 50% of patients with lymphangioleiomyomatosis,<sup>28,29</sup> the majority are small and asymptomatic.<sup>54-56</sup> Those greater than 4 cm in diameter and multiple tumours are more likely to grow more rapidly and cause bleeding, which usually presents as haematuria or flank pain.<sup>54,56,57</sup> The CT appearance of angiomyolipomas is fairly characteristic, making biopsy specimens unnecessary in most cases.<sup>58</sup> A warning, however, since a renal carcinoma can mimic the CT appearance of an angiomyolipoma<sup>59</sup> and two patients with lymphangioleiomyomatosis have developed renal

cancer.<sup>60,61</sup> The findings on renal ultrasound are less specific for angiomyolipomas but can be used to follow progress.

There are no definitive guidelines on the management of angiomyolipomas but small asymptomatic tumours do not require treatment and can be followed by occasional ultrasound or CT scanning. Bleeding, pain and rapid growth are indications for treatment<sup>54</sup> and some would advocate prophylactic treatment of asymptomatic larger tumours.<sup>55</sup> Nephrectomy is sometimes performed when a malignant tumour is suspected but treatment should normally aim to conserve renal tissue as far as possible. Super-selective embolisation is becoming the treatment of choice<sup>55,56</sup> since it conserves renal tissue, reduces rebleeding rates,<sup>62</sup> and does not require general anaesthesia. Whether progesterone inhibits growth of angiomyolipomas is unknown.

#### Screening for tuberous sclerosis

Pulmonary lymphangioleiomyomatosis can occur as part of the tuberous sclerosis complex (TSC) and patients with pulmonary manifestations of TSC may not have the classical features such as epilepsy and mental retardation.<sup>63</sup> TSC is an autosomal dominant condition associated with two genes, TSC-1 on chromosome 9<sup>64</sup> and TSC-2 on chromosome 16.<sup>65</sup> Although the expressivity of TSC is variable, the disease has a high level of penetrance and making the diagnosis has profound implications for the patients and their families. The likelihood of a patient with lymphangioleiomyomatosis having TSC is greater in patients with an angiomyolipoma. The diagnosis of tuberous sclerosis is generally made clinically and criteria have been described by Gomez<sup>66</sup> and the National Tuberous Sclerosis Association (NTSA).<sup>67</sup> The presence of one primary feature, two secondary features, or one secondary and two tertiary features are required for a definite diagnosis of TSC. NTSA criteria are shown in table 1; angiomyolipomas and lymphangioleiomyomatosis are both secondary features and hence such patients would be labelled as having TSC by these criteria. Since none of the women with isolated lymphangioleiomyomatosis with or without renal angiomyolipoma (but with no other features of TSC) has had a child with TSC, they presumably do not have a germ line mutation in either TSC gene and in our view they should not be considered as having TSC. All women with lymphangioleiomyomatosis should, however, undergo a careful family history and clinical examination for stigmata of TSC and, in cases of doubt, should be seen by a clinical geneticist.

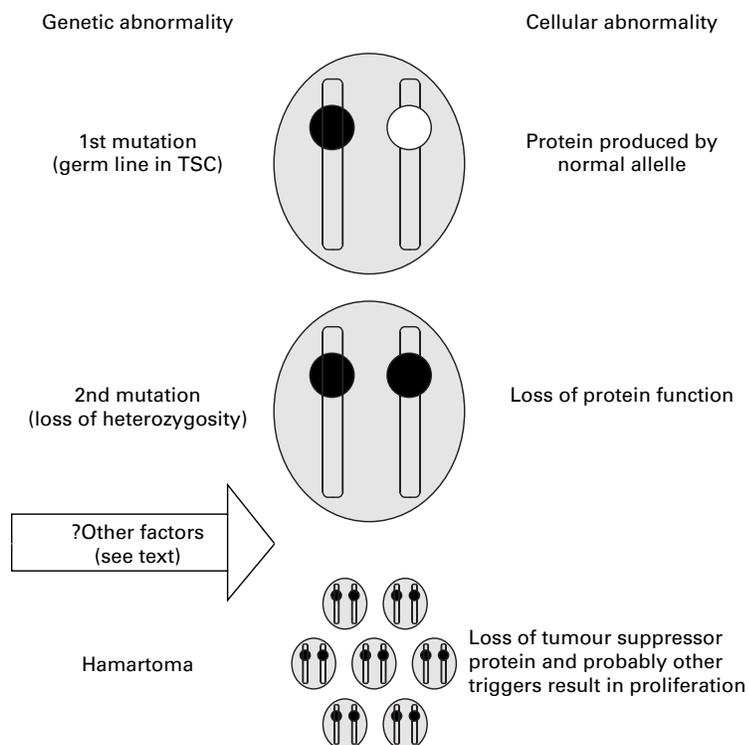

Figure 4 Schematic representation of how loss of heterozygosity for TSC-2 might occur in lymphangioleiomyomatosis. When the cell has one mutant allele (black) normal protein is synthesised by the normal allele (white). A second sequential somatic mutation results in loss of heterozygosity for that allele and loss of protein function. Since TSC-2 is a tumour suppressor gene cellular proliferation results. In tuberous sclerosis the initial mutation is in the germ line; in lymphangioleiomyomatosis the initial mutation is unlikely to be in the germ line and probably represents somatic mosaicism.

#### Aetiology, current research and future directions

An increased awareness of lymphangioleiomyomatosis and the concerted efforts of patients is stimulating both clinical and basic research into the disease. The National Institutes of Health is funding a five year clinical programme at the National Heart, Lung and Blood Institute (Bethesda, Maryland, USA) which will follow women with lymphangiolei-

myomatosis and is likely to provide important information on the natural history and management of the disease. Various groups are carrying out cellular and genetic research although much of this work is still in its early stages and has only been published in abstract form. The current areas of interest are summarised here and, where results are still provisional, future areas of research are suggested

#### RELATIONSHIP BETWEEN LYMPHANGIOLEIOMYOMATOSIS AND THE TUBEROUS SCLEROSIS COMPLEX (TSC)

Lymphangioliomyomatosis and angiomyolipomas can occur as part of TSC and understanding the differences between lymphangioliomyomatosis and TSC may help to elucidate the aetiology of lymphangioliomyomatosis. Although the link between the two diseases has been recognised for some years,<sup>1 28 29 63</sup> the idea that TSC genes may be involved in lymphangioliomyomatosis has only been explored more recently.<sup>68 69</sup> In TSC there is a germ line mutation in one of two genes (TSC-1 or TSC-2).<sup>70-72</sup> A second somatic mutation (or hit) termed loss of heterozygosity results in loss of the gene product in that cell (fig 4).<sup>73</sup> As the TSC genes are tumour suppressors<sup>74</sup> this allows cellular proliferation and the formation of a hamartoma; in TSC multiple second hits (mutations in the normal allele) result in multiple hamartomas.

An important advance in the genetics of lymphangioliomyomatosis was made this year by Smolarek *et al.*<sup>69</sup> They found loss of heterozygosity for TSC-2 (but not TSC-1) in renal angiomyolipomas from seven of 13 patients with lymphangioliomyomatosis but with no cutaneous or neurological features of TSC, and in the lymph nodes of a further patient. Lung tissue was not examined, probably because the diffuse nature of the lung disease makes it difficult to separate the DNA from LAM cells and normal lung tissue to enable loss of heterozygosity to be identified. Loss of heterozygosity for TSC-2 had been shown previously in sporadic angiomyolipomas (without lymphangioliomyomatosis or tuberous sclerosis),<sup>75</sup> but the relatively high incidence of TSC-2 abnormalities in the study by Smolarek *et al.*<sup>69</sup> and the fact that they also occurred in lymph nodes suggest that the findings are relevant to lymphangioliomyomatosis. Since a germ line mutation of TSC-2 is unlikely in lymphangioliomyomatosis, these

patients may be mosaics—that is, they may only carry the TSC-2 mutation in a small population of cells or may have sequential somatic mutations of the TSC-2 gene.

#### CELLULAR ROLE OF THE TUBEROUS SCLEROSIS-2 GENE PRODUCT TUBERIN AND RELATED PROTEINS

The TSC-2 gene product tuberin is constitutively expressed in a large number of tissue and cell types and is therefore likely to perform a function of basic cellular importance. Tuberin is a 180 kDa protein which acts as a tumour suppressor<sup>73</sup>; it has guanine triphosphate (GTP) activating protein (GAP) activity for the GTP binding proteins rap 1<sup>76</sup> and rab 5.<sup>77</sup> GTP binding proteins regulate cellular pathways and are active or inactive according to whether GDP or GTP is bound. GAPs such as rap 1 GAP and tuberin facilitate the hydrolysis (inactivation) of GTP attached to the GTP binding protein (fig 5A). Recent studies are beginning to shed light on the cellular role of tuberin in inhibiting rap 1, a modulator of the ras pathway, an important pathway linking cell surface tyrosine kinase receptors and the production of transcription factors involved in cell proliferation (fig 5B). Activation of tyrosine kinase receptors (by growth factors) results in activation of ras by the phosphorylation of intermediate proteins. This induces activation of raf-1 and thence a protein kinase cascade via mitogen activated protein kinases resulting in the upregulation of transcription factors and cellular proliferation. Rap 1 binds many of the same regulators and effectors as ras<sup>78</sup> and, according to cell type, can either inhibit or stimulate proliferation: it reverses the transformation of NIH3T3 cells by the oncogene vKi ras<sup>79</sup> but induces DNA synthesis when injected into Swiss 3T3 cells.<sup>80</sup> Loss of tuberin may therefore cause cellular proliferation through one or more of the following mechanisms: (1) in cells where rap 1 promotes mitogenesis loss of tuberin would lead to activation of rap and thence proliferation; (2) in cells where rap 1 antagonises ras (is anti-mitogenic), loss of tuberin binding to rap may allow rap to associate with its other effectors to promote mitogenesis; (3) tuberin may have functions other than its rap GAP activity including GAP activity for other proteins or as an effector for non-GAP functions in these or other pathways.

Evidence linking defects in the ras pathway to lymphangioliomyomatosis is at present circumstantial. Depletion of tuberin protein by

Table 1 Diagnostic criteria for tuberous sclerosis complex<sup>67</sup>

Primary features	Secondary features	Tertiary features
Facial angiofibromas*	Affected first degree relative	Hypomelanotic macules*
Multiple ungual fibromas*	Cardiac rhabdomyoma	"Confetti" skin lesions
Cortical tuber (H)	Cerebral tubers	Renal cysts
Multiple calcified subependymal nodules (R)	Other retinal hamartoma or	Randomly distributed dental enamel pits
Multiple retinal astrocytomas*	achromic patch*	Hamartomatous rectal polyps (H)
Subependymal nodule or giant cell astrocytoma (H)	Forehead plaque	Bone cysts (R)
	Renal cysts (H)	Pulmonary lymphangioliomyomatosis (R)
	Pulmonary lymphangioliomyomatosis (H)	Gingival fibromas*
	Renal angiomyolipoma (H or R)	Hamartoma of other organs (H)
	Shagreen patch*	Cerebral white matter "migration tracts" or heterotopias
	Non-calcified subependymal nodules (H)	Infantile spasms

\*Histological confirmation is not required if the lesion is clinically obvious. (H) = histological confirmation required; (R) = radiographic confirmation required.



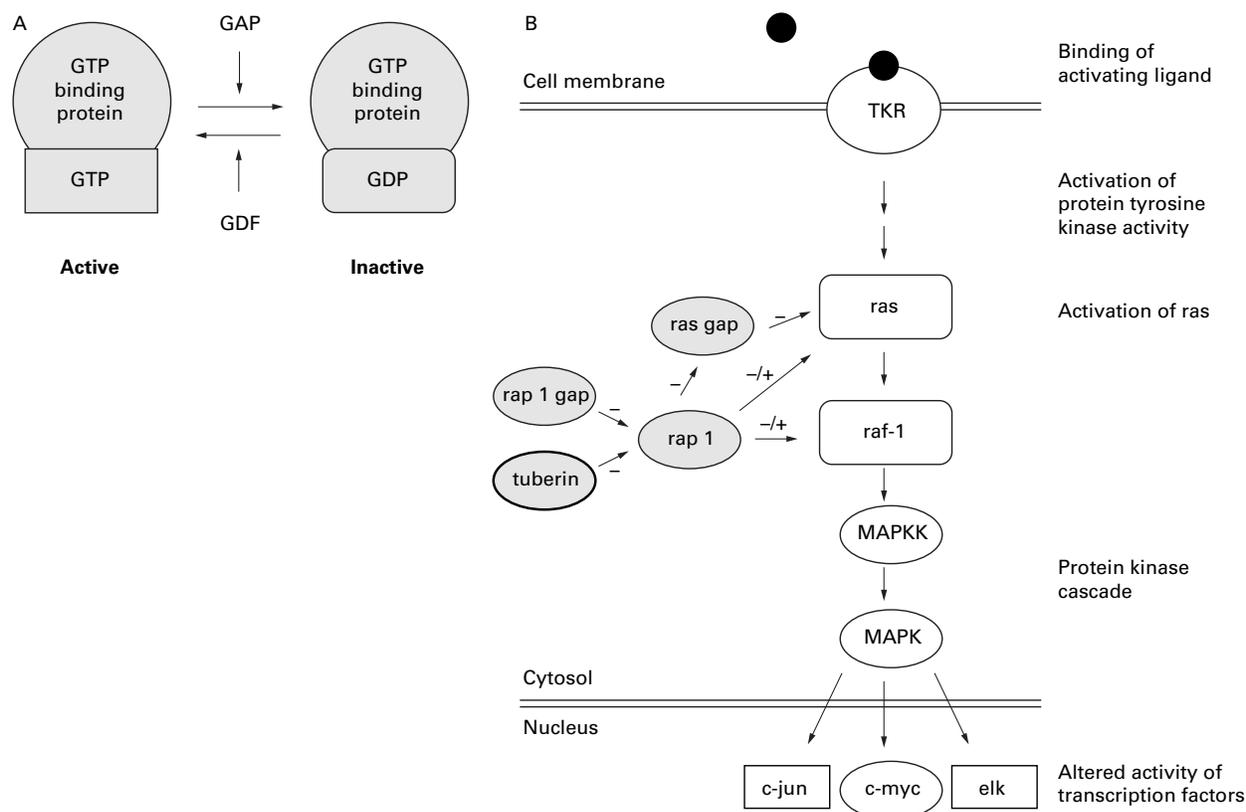

**Figure 5** (A) Regulation of guanylyl triphosphate (GTP) binding proteins. GTP binding proteins act as molecular switches being active when bound to GTP and inactive when bound to guanylyl diphosphate (GDP). GTP hydrolysis to the inactive form is promoted by specific GTP activating proteins (GAPs) including rap 1 GAP and tuberlin. The active form is promoted by antagonistic guanine dissociation factors (GDF). GAPs themselves may also be GTP binding proteins. (B) Simplified representation of how the tyrosine kinase receptor (TKR)/ras/raf/protein kinase cascade leads to the production of transcription factors that are important in cellular proliferation. The figure shows the possible interactions of tuberlin and rap 1 with unproven associations shown shaded. Binding of the TKR ligand activates protein phosphorylation via intermediate proteins to activate ras and thence raf 1. Further phosphorylation events occur downstream via mitogen activated protein kinase kinase (MAPKK) and mitogen activated protein kinase (MAPK) resulting in the upregulation of nuclear transcription factors and proliferation. Tuberlin inhibits rap 1 which in some cells inhibits the ras pathway whereas in others it promotes mitogenesis. — denotes inhibition.

antisense oligonucleotides allowed serum depleted fibroblasts to enter the S phase of the cell cycle unlike tuberlin replete cells. The response was similar to cells maximally stimulated by serum,<sup>81</sup> suggesting that cells depleted of tuberlin may proliferate in the absence of mitogenic stimuli. In the Eker rat, an animal model with a germ line truncating mutation of TSC-2 used to study tuberous sclerosis, homozygous mutants die in utero whilst heterozygotes develop renal and uterine tumours. If wild type TSC-2 is introduced into these tumour cells their ability to proliferate is reduced.<sup>82</sup> It has been argued that the GAP activity of tuberlin for rap 1 is weak,<sup>76</sup> but there seems little doubt that the tumour suppressor activity of tuberlin is due to its rap 1 GAP activity since the region homologous with rap 1 GAP showed similar tumour suppressor activity to the full length protein.<sup>82</sup> There are parallels between this hypothesis and neurofibromatosis (NF) where the NF 1 gene product neurofibromin has GAP activity for ras.<sup>83</sup> NF tumour cells express very little neurofibromin and their ras proteins appear to be constitutively activated as judged by GTP binding.<sup>83</sup>

The other known function of tuberlin is as a GAP for rab 5, one of the rab proteins that regulate intracellular transport. Rab 5 is the rate lim-

iting step in the docking and fusion process of the endocytic pathway<sup>84</sup> and there is evidence to suggest that tuberlin may inactivate rab 5 in vivo, thereby reducing endocytosis. Immune complexes of both recombinant and native tuberlin have rab 5 GAP activity. Rab 5 GAP activity is low in tuberlin deficient cells and increases following the introduction of tuberlin as does the rate of fluid phase endocytosis.<sup>77</sup> Whether tuberlin is a more important GAP for rap 1 or rab 5 in LAM cells and which of these two functions is more relevant to lymphangioliomyomatosis is uncertain. We need to know more about the activities of rap 1 and rab 5 in LAM and normal smooth muscle cells and the relative GTPase activity of tuberlin for these two proteins.

TSC-1 was sequenced in 1997.<sup>64</sup> The predicted protein, named hamartin, also appears to have tumour suppressor activity since most of the genetic abnormalities described in hamartomas of TSC patients with TSC-1 mutations have been truncating mutations which are likely to cause loss of protein function.<sup>64</sup> Hamartin co-localises with tuberlin in cells and the two proteins interact via coiled coil domains<sup>85</sup> so it is possible that a tuberlin/hamartin complex is required for normal cellular function. This could explain the virtually identical phenotypes seen in patients with TSC irrespective of

genotype. Loss of heterozygosity for TSC-1 is seen less frequently in TSC hamartomas and has not been described in lymphangioliomyomatosis,<sup>69</sup> although it might be expected to give rise to lymphangioliomyomatosis in the same way as loss of heterozygosity for tuberlin.

#### ROLE OF OESTROGEN AND PROGESTERONE IN LYMPHANGIOLEIOMYOMATOSIS

Hormonal factors appear to play a part in both the initiation and progression of lymphangioliomyomatosis as evidenced by the female predilection for the disease, the finding of hormone receptors on some LAM cells, and the suggestion that exogenous oestrogens<sup>9</sup> and pregnancy may exacerbate the disease whilst progesterone treatment may reduce its progression. Furthermore, although there is no sex difference in TSC, the 3% of patients with TSC who have lymphangioliomyomatosis are predominantly, if not exclusively, women.<sup>3, 86</sup> The mean age of onset for TSC in these patients was 16 years whereas the onset of lung disease was 33 years, similar to that seen in isolated lymphangioliomyomatosis.<sup>3</sup> These differences suggest that factors in addition to an absence of tuberlin are required for the development of lymphangioliomyomatosis and these may be hormonal.

How sex hormones might affect the development and progression of lymphangioliomyomatosis is speculative. Oestrogen may amplify the effect of a mutant protein by downregulating tuberlin or possibly other proteins with GAP activity which would otherwise compensate for a defect in tuberlin activity. Differential expression of such proteins would explain the predilection of these lesions for certain tissues. Some LAM cells express oestrogen and/or progesterone receptors which may be important in cell growth. LAM cells which express oestrogen receptors also express the protein Bcl-2 which acts as a suppressor of apoptosis.<sup>87</sup> Increasing the ratio of anti-apoptotic proteins such as Bcl-2 to its pro-apoptotic homologue Bax would reduce apoptosis of LAM cells and may represent a way in which oestrogen potentiates lymphangioliomyomatosis. The biological significance of oestrogen and progesterone receptors and why they are not uniformly expressed on LAM cells needs to be explained, however.

#### ROLE OF MELANOMA PROTEINS EXPRESSED IN LAM CELLS

The monoclonal antibody HMB 45 is used by pathologists to diagnose malignant melanoma; the discovery that it stains LAM cells has led to considerable interest in its target proteins and their role in LAM cells.<sup>88</sup> HMB 45 binds to two 10 kDa glycoproteins (Pmel 17 and GP100) which are expressed by malignant melanoma and other cell lines of melanoma origin. HMB 45 positivity and other ultrastructural features suggest a developmental relationship between lymphangioliomyomatosis, angiomyolipoma, and the rare clear cell lung tumour (which can also be associated with TSC and lymphangioliomyomatosis).<sup>18, 89-92</sup> This relationship is not shared by other hamartomas in

TSC, however,<sup>93</sup> which suggests that they have a different aetiology or that lymphangioliomyomatosis and angiomyolipoma require an additional factor for their development. The Pmel 17 gene product controls the synthesis of eumelanin<sup>94</sup> which is localised to pre-melanosomes in melanoma cells and structurally similar electron dense membrane bound vesicles are seen in LAM cells. HMB 45 negative LAM cells stain for proliferating cell nuclear antigen, a marker of proliferation, whereas HMB 45 positive cells do not,<sup>95</sup> which suggests that they may not be actively proliferating and that different populations of LAM cells have different functions. Whether expression of the HMB 45 ligand is important in the pathogenesis of lymphangioliomyomatosis or a bystander phenomenon is uncertain.

#### ABERRANT EXPRESSION OF GROWTH AND TRANSCRIPTION FACTORS

Proliferation of normal cells may be enhanced by growth factors—whether autocrine, paracrine or circulating—and by increased or aberrant receptor expression. The diffuse and widespread nature of the smooth muscle proliferation seen in the lung in lymphangioliomyomatosis and the recurrence of disease in the donor lungs of transplant recipients, including the apparent transformation of male donor cells,<sup>50-52</sup> suggests that circulating factors may be important. Normal airway smooth muscle cells are capable of producing a large number of growth factors and other mitogens<sup>96</sup> and a number of abnormalities in growth and transcription factors have been described in LAM cells in the last two years (at present only in abstract form). These include: (1) increased expression of basic fibroblast growth factor<sup>97</sup> and platelet derived growth factor  $\beta$ -chain and receptors<sup>98</sup> in biopsy specimens from patients with lymphangioliomyomatosis; (2) increased production of angiotensin II in LAM cells<sup>99</sup> and increased circulating levels of angiotensin converting enzyme in patients. This is of interest since angiotensin II upregulates transcription factors that cause hypertrophy of normal airway smooth muscle cells.<sup>100</sup>

High mobility group protein I-C (HMGI-C) was expressed in lung biopsy specimens of four patients with lymphangioliomyomatosis but not in control subjects.<sup>101</sup> The HMG proteins are a family of chromatin associated proteins that regulate gene expression in undifferentiated embryonic cells<sup>102, 103</sup> and they are frequently aberrant or overexpressed in uterine leiomyomas<sup>104</sup> and pulmonary hamartomas.<sup>105</sup> Overexpression of aberrant HMGI-C transcripts in LAM cells may permit uncontrolled cellular proliferation.

Some of these phenomena could be secondary to uncontrolled cellular proliferation resulting from a defect in TSC-2 but where does the TSC-2 hypothesis fit in with the recurrent and widespread smooth muscle proliferation seen in donor lungs after transplantation? One possibility is that clonal expansion of one cell type secreting mitogenic factors leads to recruitment of a second reactive cell population.

### Future directions

The most pressing clinical issue in the management of lymphangioliomyomatosis is to determine the place of hormonal therapy. We need to establish whether progesterone does slow the course of the disease and, if so, should it be instituted at diagnosis? Should it be given orally or intramuscularly and what is the role of other treatment? These questions should be addressed by placebo controlled randomised trials in patients with well preserved lung function. Power calculations suggest that a crossover trial would require 50 to 100 patients to have reasonable power to detect a 50 ml difference in change in FEV<sub>1</sub> over one year.<sup>4</sup> International collaboration would therefore be required but this should now be possible.

At a cellular level confirmation of loss of heterozygosity of TSC-2 in lung tissue is required. Understanding the biology of tuberin in normal smooth muscle and LAM cells and its interaction with hormones and growth factors is clearly important. The products of LAM cells and their effect on neighbouring pulmonary cells may also be a fruitful area of research. Research would be helped considerably if current efforts to produce a pure LAM cell line were successful.

Although there is still much to learn about the clinical management and molecular biology of this rare and fascinating disease, we can expect genuine advances in understanding the aetiology and, hopefully, the management of lymphangioliomyomatosis in the next few years. Because the biological research is focusing on basic cell function, we may also obtain insight into mechanisms that are of relevance to other diseases that involve smooth muscle hyperplasia.

I would like to thank Professor Anne Tattersfield for her helpful comments on the manuscript, Dr Paul Corris for advice on transplantation, Dr Colin Clelland for the pathology slides, Mr W E Morgan for the operative photographs, and the LAM Trust (UK), the LAM Foundation (USA), and the British Lung Foundation for financial support.



39 Breck Hill Road  
Mapperley,  
Nottingham NG3 5JP  
Tel & Fax: 0115 9245052



10105 Beacon Hills Drive,  
Cincinnati, Ohio 45241.  
Tel: 513-777-6889.  
Fax: 513-777-4109.  
E Mail LAMFoundtn@juno.com  
Website <http://lam.uc.edu/LAM.htm>

- 1 Corrin B, Liebow AA, Friedman PJ. Pulmonary lymphangioliomyomatosis. *Am J Pathol* 1975;79:348-82.
- 2 Taylor JR, Ryu J, Colby TV, et al. Lymphangioliomyomatosis, clinical course in 32 patients. *N Engl J Med* 1990;323:1254-60.
- 3 Castro M, Shepherd CW, Gomez MR, et al. Pulmonary tuberous sclerosis. *Chest* 1995;107:189-95.
- 4 Johnson SR, Tattersfield AE. Rate of decline of lung function in patients with lymphangioliomyomatosis: effect of menopause and progesterone treatment. *Am J Respir Crit Care Med* 1999 (submitted for publication).
- 5 Urban T, Lazor R, Lacroque M, et al. Pulmonary lymphangioliomyomatosis in France: a retrospective study of 69 cases. *Am J Respir Crit Care Med* 1998;157:A806.
- 6 Kitaichi M, Nishimura K, Itoh H, et al. Pulmonary lymphangioliomyomatosis: a report of 46 patients including a clinicopathologic study of prognostic factors. *Am J Respir Crit Care Med* 1995;151:527-33.
- 7 Silverstein EF, Ellis K, Wolff M, et al. Pulmonary lymphangioliomyomatosis. *Am J Roentgenol* 1974;120:832-50.
- 8 Wahedna I, Cooper S, Williams J, et al. Relation of pulmonary lymphangioliomyomatosis to use of the oral contraceptive pill and fertility in the UK: a national case control study. *Thorax* 1994;49:910-4.
- 9 Shen A, Iseman MD, Waldron JA, et al. Exacerbation of pulmonary lymphangioliomyomatosis by exogenous estrogens. *Chest* 1987;91:782-5.
- 10 Warren SE, Lee D, Martin V, et al. Pulmonary lymphangioliomyomatosis causing bilateral pneumothorax during pregnancy. *Ann Thorac Surg* 1993;55:998-1000.
- 11 Brunelli A, Catalini G, Fianchini A. Pregnancy exacerbating unsuspected mediastinal lymphangioliomyomatosis and chylothorax. *Int J Gynecol Obstet* 1996;52:289-290.
- 12 Hughes E, Hodder RV. Pulmonary lymphangioliomyomatosis complicating pregnancy. A case report. *J Reprod Med* 1987;32:553-7.
- 13 Fukuda Y, Kawamoto M, Yamamoto A, et al. Role of elastic fibre degradation in emphysema-like lesions of pulmonary lymphangioliomyomatosis. *Hum Pathol* 1990;21:1252-61.
- 14 Hayashi T, Flemming MV, Stetler-Stevenson WG, et al. Immunohistochemical study of matrix metalloproteinases (MMPs) and their tissue inhibitors in pulmonary lymphangioliomyomatosis. *Hum Pathol* 1997;28:1071-8.
- 15 Peyrol S, Gindre D, Corder JF, et al. Characterisation of the smooth muscle cell infiltrate and associated connective tissue matrix of lymphangioliomyomatosis. Immunohistochemical and ultrastructural study of two cases. *J Pathol* 1992;168:387-95.
- 16 Popper HH, Gamperi R, Pongratz MG, et al. Chromosome typing in lymphangioliomyomatosis of the lung with and without tuberous sclerosis. *Eur Respir J* 1993;6:753-9.
- 17 Yoshimatsu T, Tsuda T, Abe Y, et al. Immunohistochemical studies of pulmonary lymphangioliomyomatosis and UIP. *Am J Respir Crit Care Med* 1996;153:A274.
- 18 Chan JKC, Tsang WYW, Pau MY, et al. Lymphangioliomyomatosis and angiomyolipoma: closely related entities characterised by hamartomatous proliferation of HMB-45 positive smooth muscle. *Histopathology* 1993;22:445-55.
- 19 Tanaka H, Imada A, Morikawa T, et al. Diagnosis of pulmonary lymphangioliomyomatosis by HMB 45 in surgically treated spontaneous pneumothorax. *Eur Respir J* 1995;8:1879-82.
- 20 Bonetti F, Chiodera P, Pea M, et al. Transbronchial biopsy in lymphangioliomyomatosis of the lung: HMB 45 for diagnosis. *Am J Surg Pathol* 1993;17:1092-102.
- 21 Berger U, Khaghani A, Pomerance A, et al. Pulmonary lymphangioliomyomatosis and steroid receptors: an immunocytochemical study. *Am J Clin Pathol* 1990;93:609-14.
- 22 Barberis M, Monti GP, Ziglio G, et al. Oestrogen and progesterone receptors, detection in pulmonary lymphangioliomyomatosis. *Am J Respir Crit Care Med* 1996;153:A272.
- 23 Brock ET, Votto JJ. Lymphangioliomyomatosis: treatment with hormonal manipulation. *NY State J Med* 1986;86:533-6.
- 24 Brentani MM, Carvalho CRR, Saldiva PH, et al. Steroid receptors in pulmonary lymphangioliomyomatosis. *Chest* 1984;85:96-9.
- 25 Boelher A, Speich R, Russi EW, et al. Lung transplantation for lymphangioliomyomatosis. *N Engl J Med* 1996;335:1275-80.
- 26 Ernst JC, Sohaey R, Cary JM. Pelvic lymphangioliomyomatosis: atypical precursor to pulmonary disease. *Chest* 1994;106:1267-9.
- 27 Wolff M. Lymphangiomyoma: clinicopathologic study and ultrastructural confirmation of its histogenesis. *Cancer* 1973;31:988-1007.
- 28 Maziak DE, Kesten S, Rappaport DC, et al. Extrathoracic angiomyolipomas in lymphangioliomyomatosis. *Eur Respir J* 1996;9:402-5.
- 29 Bernstein SM, Newell JD, Adamczyk D, et al. How common are renal angiomyolipomas in patients with lymphangioliomyomatosis? *Am J Respir Crit Care Med*. 1995;152:2138-43.
- 30 Sawicka EH, Morris AJR. A report of two long surviving cases of pulmonary lymphangioliomyomatosis and the response to progesterone therapy. *Br J Dis Chest* 1985;79:400-6.
- 31 Muller NL, Chiles C, Kullnig P. Pulmonary lymphangioliomyomatosis: correlation of CT with radiographic and functional findings. *Radiology* 1990;175:335-9.

- 32 Burger CD, Hyatt RE, Staats BA. Pulmonary mechanics in lymphangioliomyomatosis. *Am Rev Respir Dis* 1991;143:1030-3.
- 33 Itoh T, Mochizuki M, Kumazaki S, et al. Cystic pulmonary metastases of endometrial stromal sarcoma of the uterus mimicking pulmonary lymphangioliomyomatosis: a case report with immunohistochemistry of HMB 45. *Pathol Int* 1997;47:725-9.
- 34 Sherrier RH, Chiles C, Roggli V. Pulmonary lymphangioliomyomatosis CT findings. *Am J Radiol* 1989;153:937-40.
- 35 Brauner MW, Grenier P, Tijani K, et al. Pulmonary Langerhans cell histiocytosis: evolution of lesions on CT scans. *Radiology* 1997;204:497-502.
- 36 Johnson SR, Tattersfield AE. Treatment and outcome of lymphangioliomyomatosis in the UK. *Am J Respir Crit Care Med* 1997;155:A327.
- 37 Calvo E, Amarillas L, Mateos MA, et al. Lymphangioliomyomatosis chylos ascites and diet. *Dig Dis Sci* 1996;41:591-3.
- 38 Eliasson AH, Phillips YY, Tenholder MF. Treatment of lymphangioliomyomatosis: a meta-analysis. *Chest* 1989;196:1352-5.
- 39 Cammagni CM, Strocchi E, Giovannini M, et al. Medroxyprogesterone acetate plasma levels after multiple high dose administration in advanced cancer. *Cancer Chemother Pharmacol* 1983;11:19-22.
- 40 Hesselius I, Johansson EDB. Medroxyprogesterone acetate plasma levels after oral and intramuscular administration in a long term study. *Acta Obstet Gynecol Scand* 1981;101s:65-70.
- 41 Viskum K. Pulmonary lymphangioliomyomatosis. *Monaldi Arch Chest Dis* 1993;48:233-6.
- 42 van Milligen de Wit AW, Meilof-Planteydt MN. Successful treatment of pulmonary lymphangioliomyomatosis with oophorectomy and medroxy-progesterone acetate: report of a case and brief review of the literature. *Neth J Med* 1990;36:246-51.
- 43 Adamson D, Heinrichs WL, Raybin DM, et al. Successful treatment of pulmonary lymphangiomyomatosis with oophorectomy and progesterone. *Am Rev Respir Dis* 1985;132:916-21.
- 44 Logan RF, Fawcett IW. Oophorectomy for pulmonary lymphangioliomyomatosis: a case report. *Br J Dis Chest* 1985;79:98-100.
- 45 Cutler GB, Hoffman AR, Severdloff RS, et al. Therapeutic applications of LHRH and its analogues. *Ann Intern Med* 1985;102:643-57.
- 46 Rossi GA, Balbi B, Oddera S, et al. Response to treatment with an analogue of luteinizing hormone releasing hormone in a patient with pulmonary lymphangioliomyomatosis. *Am Rev Respir Dis* 1991;143:174-6.
- 47 Svendson TL, Viskum K, Hansborg N, et al. Pulmonary lymphangioliomyomatosis: a case of progesterone receptor lymphangioliomyomatosis treated with medroxyprogesterone, oophorectomy and tamoxifen. *Br J Dis Chest* 1984;78:267-71.
- 48 Klein M, Krieger O, Ruckser R, et al. Treatment of lymphangioliomyomatosis by ovariectomy, interferon alpha 2b and tamoxifen: a case report. *Arch Gynecol Obstet* 1992;252:99-102.
- 49 De Bove P, Murriss-Espin M, Buscail L, et al. Somatostatin receptors in pulmonary lymphangioliomyomatosis: therapeutic relevance. *Eur Respir J* 1997;10(Suppl 25):297s.
- 50 O'Brien JD, Lium JH, Parosa JF, et al. Lymphangioliomyomatosis: recurrence in the allograft after single lung transplantation. *Am J Respir Crit Care Med* 1995;151:2033-6.
- 51 Bittman I, Dose TB, Muller C, et al. Lymphangioliomyomatosis: recurrence after single lung transplantation. *Hum Pathol* 1997;28:1420-3.
- 52 Nine JS, Yousem SA, Paradis IL, et al. Lymphangioliomyomatosis: recurrence after lung transplantation. *J Heart Lung Transplant* 1994;13:714-9.
- 53 Johnson SR, Knox AJ, Tattersfield AE. Pregnancy in lymphangioliomyomatosis. *Thorax* 1998;52(Suppl 6):A65.
- 54 Steiner MS, Goldman SM, Fishman EK, et al. The natural history of renal angiomyolipoma. *J Urol* 1993;150:1782-6.
- 55 Van Baal JG, Smits NJ, Keeman JN, et al. The evolution of renal angiomyolipomas in patients with tuberous sclerosis. *J Urol* 1994;152:35-8.
- 56 Kennelly MJ, Grossman HB, Cho KJ. Outcome and analysis of 42 cases of renal angiomyolipoma. *J Urol* 1994;152:1988-91.
- 57 Lemaitre L, Yann R, Dubrulle F, et al. Renal angiomyolipoma: growth followed up with CT and/or US. *Radiology* 1995;197:598-602.
- 58 Bosniak MA. Angiomyolipoma (hamartoma) of the kidney: a preoperative diagnosis is possible in virtually every case. *Urol Radiol* 1981;3:135-42.
- 59 Hammadeh MY, Thomas K, Philip T, et al. Renal cell carcinoma containing fat mimicking angiomyolipoma: demonstration with CT scan and histopathology. *Eur Radiol* 1998;8:228-9.
- 60 Conrad S, Wagner B, Hamper K, et al. Renal-cell carcinoma and angiomyolipoma with lymphangiomyomatosis. *Urologe-Ausgabe* 1994;33:76-9.
- 61 Peccatori I, Pitingolo F, Battini G, et al. Pulmonary lymphangioliomyomatosis and renal papillary cancer: incomplete expression of tuberous sclerosis? *Nephrol Dialysis Transplant* 1997;12:2740-3.
- 62 Han YM, Kim JK, Roh BS, et al. Renal angiomyolipoma: selective arterial embolization—effectiveness and changes in angiogenic components in long-term follow-up. *Radiology* 1997;204:65-70.
- 63 Valensi QJ. Pulmonary lymphangiomyoma, a probable forme fruste of tuberous sclerosis. *Am Rev Respir Dis* 1973;108:1411-5.
- 64 The TSC1 Consortium. Identification of the TSC1 gene on chromosome 9q34. *Science* 1997;277:805-8.
- 65 European Chromosome 16 Tuberous Sclerosis Consortium. Identification and characterisation of the tuberous sclerosis gene on chromosome 16. *Cell* 1993;75:1305-15.
- 66 Gomez MR. Phenotypes of the tuberous sclerosis complex with a revision of the diagnostic criteria. In: Johnson WG, Gomez MR, eds. *Tuberous sclerosis and allied disorders*. New York: The New York Academy of Sciences, 1991: 1-7.
- 67 Roach ES, Smith M, Huttenlocher P, et al. Report of the diagnostic criteria committee of the National Tuberous Sclerosis Association. *J Child Neurol* 1992;7:221-4.
- 68 Johnson SR, Pitt A, Tattersfield AE, et al. The tuberous sclerosis 2 gene product tuberlin is expressed in human airway smooth muscle and upregulated by airway smooth muscle mitogens. *Am J Respir Crit Care Med* 1997;4:A902.
- 69 Smolarek TA, Wessner LL, McCormack FX, et al. Evidence that lymphangioliomyomatosis is caused by TSC2 mutations: chromosome 16p13 loss of heterozygosity in angiomyolipomas and lymph nodes from women with lymphangiomyomatosis. *Am J Hum Genet* 1998;62:810-5.
- 70 Vrtel R, Verhoef S, Bouman K, et al. Identification of a nonsense mutation at the 5' end of the TSC2 gene in a family with a presumptive diagnosis of tuberous sclerosis complex. *J Med Genet* 1996;33:47-51.
- 71 Gilbert JR, Kumar A, Kandt RS, et al. Mutation analysis of the tuberous sclerosis-2 gene. *Am J Hum Genet* 1995;57:1228.
- 72 Wilson PJ, Ramesh V, Kristiansen A, et al. Novel mutations detected in the TSC2 gene from both sporadic and familial TSC2 patients. *Hum Mol Genet* 1996;5:249-56.
- 73 Green AJ, Smith M, Yates JRW. Loss of heterozygosity on chromosome 16p13.3 in hamartomas from tuberous sclerosis patients. *Nature Genet* 1994;6:193-6.
- 74 Green AJ, Johnson PH, Yates JRW. The tuberous sclerosis gene on chromosome 9q34 acts as a growth suppressor. *Hum Mol Genet* 1994;3:1833-4.
- 75 Henske EP, Neumann HPH, Scheitauer BW, et al. Loss of heterozygosity in the tuberous sclerosis (TSC-2) region of chromosome band 16p13 occurs in sporadic as well as TSC-associated renal angiomyolipomas. *Genes Chromosomes Cancer* 1995;13:295-98.
- 76 Wienecke R, Koenig A, DeClue JE. Identification of tuberlin, the tuberous sclerosis-2 product poses specific rap1gap activity. *J Biol Chem* 1995;270:16409-14.
- 77 Xiao G, Shoarinejad F, Jin F, et al. The tuberous sclerosis 2 gene product tuberlin functions as a rab5GTPase activating protein (GAP) in modulating endocytosis. *J Biol Chem* 1997;272:6097-100.
- 78 Vossler MR, Yao H, York RD, et al. cAMP activates MAP kinase and Elk-1 through a B-Raf and Rap1-dependent pathway. *Cell* 1997;89:73-82.
- 79 Kitayama H, Sugimoto Y, Matsuzaki T, et al. A ras-related gene with transformation suppressor activity. *Cell* 1989;56:77-84.
- 80 Yoshida Y, Kawata M, Miura Y, et al. Microinjection of smg/rap1/Krev-1 p21 into Swiss 3T3 cells induces DNA synthesis and morphological changes. *Mol Cell Biol* 1992;12:3407-14.
- 81 Soucek T, Pusch O, Wienecke R, et al. Role of the tuberous sclerosis gene-2 product in cell cycle control. *J Biol Chem* 1997;272:29301-8.
- 82 Jin F, Wienecke R, Xiao GH, et al. Suppression of tumorigenicity by the wild type tuberous sclerosis 2. *Proc Natl Acad Sci USA* 1996;93:9154-9.
- 83 Basu TN, Gutmann DH, Fletcher JA, et al. Aberrant regulation of ras proteins in malignant tumour cells from type 1 neurofibromatosis patients. *Nature* 1992;356:713-5.
- 84 Buccì C, Parton RG, Mather IH, et al. The small GTPase rab5 functions as a regulatory factor in the early endocytic pathway. *Cell* 1992;70:715-28.
- 85 Van Slegtenhorst M, Nellist M, Nagelkerken B, et al. Interaction between hamartin and tuberlin, the TSC1 and TSC2 gene products. *Hum Mol Genet* 1998;7:1053-7.
- 86 Stovin PGI, Lim LC, Flower CDR, et al. The lungs in lymphangioliomyomatosis and in tuberous sclerosis. *Thorax* 1975;30:497.
- 87 Usuki J, Horiba K, Chu SC, et al. Immunohistochemical analysis of proteins of the BCL-2 family in pulmonary lymphangioliomyomatosis. *Arch Pathol Lab Med* 1998;122:895-902.
- 88 Kalassian KG, Doyle R, Kao P, et al. Lymphangioliomyomatosis: new insights. *Am J Respir Crit Care Med* 1997;155:1183-6.
- 89 Pea M, Bonetti F, Zamboni G, et al. Melanocyte marker HMB-45 is regularly expressed in angiomyolipoma of the kidney. *Pathology* 1991;23:185-8.
- 90 Hoon V, Thung SN, Kaneko M, et al. HMB 45 reactivity in renal angiomyolipoma and lymphangioliomyomatosis. *Arch Pathol Lab Med* 1994;118:732-4.
- 91 Flieder DB, Travis WD. Clear cell "sugar" tumour of the lung: association with lymphangioliomyomatosis and multifocal micronodular pneumocyte hyperplasia in a 32 year old woman with tuberous sclerosis. *Am J Surg Pathol* 1997;21:1242-7.
- 92 Bonetti F, Pea M, Martignoni G, et al. Clear-cell (sugar) tumor of the lung is a lesion strictly related to angiomyolipoma: the concept of a family of lesions characterized by the presence of the perivascular epithelioid cells (PEC). *Pathology* 1995;26:230-6.

- 93 Kimura N, Watanabe M, Date F, *et al.* HMB-45 and tuberin in hamartomas associated with tuberous sclerosis. *Mod Pathol* 1997;10:952-9.
- 94 Adema GJ, de Boer AJ, Vogel AM, *et al.* Molecular characterisation of the melanocyte lineage specific antigen gp100. *J Biol Chem* 1994;269:20126-33.
- 95 Usuki J, Horiba K, Matsumoto Y, *et al.* Inverse correlation between markers of cell proliferation and expression of melanosomal antigens in smooth muscle cells in lymph-angioliomyomatosis and in cultured melanoma cell lines. *Am J Respir Crit Care Med* 1998;157:A806.
- 96 Johnson SR, Knox AJ. Synthetic functions of airway smooth muscle in asthma. *TIPS* 1997;18:288-92.
- 97 Inoue Y, Barker EA, King Jr. TE, *et al.* Immunohistochemistry of basic fibroblast growth factor receptors in idiopathic pulmonary fibrosis and lymphangioliomyomatosis. *Am J Respir Crit Care Med* 1998;157:A74.
- 98 Glassberg MK, Alexis J, Krieger BP, *et al.* Platelet derived growth factor  $\beta$  receptor and B chain are more abundant in LAM. *Am J Respir Crit Care Med* 1997;155:A327.
- 99 Yoshimatsu T, Abe Y, Tsuda T, *et al.* The tissue angiotensin system in pulmonary lymphangioliomyomatosis and UIP. *Am J Respir Crit Care Med* 1997;155:A327.
- 100 McKay S, de Jongste JC, Saxena PR, *et al.* Angiotensin II induces hypertrophy of human airway smooth muscle cells: expression of transcription factors and transforming growth factor  $\beta_1$ . *Am J Respir Cell Mol Biol* 1998;18:823-33.
- 101 D'Armiento CT, Chen M, Selman A, *et al.* Specific expression of an embryonic transcription factor in the spindle cells of lymphangioliomyomatosis. *Am J Respir Crit Care Med* 1998;157:A806.
- 102 Hess JL. Chromosomal translocations in benign tumors: the HMGI proteins. *Am J Clin Pathol* 1998;109:251-61.
- 103 Chiappetta G, Avantaggiato V, Visconti R, *et al.* A High-level expression of the HMGI(y) gene during embryonic-development. *Oncogene* 1996;13:2439-46.
- 104 Williams AJ, Powell WL, Collins T, *et al.* HMGI(Y) expression in human uterine leiomyomata: involvement of another high-mobility group architectural factor in a benign neoplasm. *Am J Pathol* 1997;150:911-18.
- 105 Xiao S, Lux ML, Reeves R, *et al.* HMGI(Y) activation by chromosome 6p21 rearrangements in multilineage mesenchymal cells from pulmonary hamartoma. *Am J Pathol* 1997;150:901-10.