

Commentary

David M Hansell

The common feature of the reports by Franco *et al*¹ and Oliver *et al*² is the use of spiral (or volumetric) computed tomography to demonstrate features which would not be readily identifiable on conventional computed tomographic (CT) scanning. The advantages of spiral CT over conventional CT scanning are twofold: increased speed of data acquisition and volumetric (rather than slice by slice) data acquisition. The attribute of speed means that most thoracic examinations can be performed within a single breath hold and the timing of intravenous contrast administration can be precisely tailored, thus allowing reproducible enhancement of any desired part of the vasculature—for example, the pulmonary arteries in cases of suspected pulmonary embolism. Because an entire volume of data is acquired (with almost equal spatial resolution in the three axes) it is possible to reconstruct images in any plane, including three-dimensional (3-D) reconstructions.³ Most examinations acquired with spiral CT scanning are presented as a series of transaxial slices, reflecting the traditional presentation of conventional CT images.

In the report by Franco *et al*¹ the clarity with which the anomalous arteries feeding the sequestered lung are shown on the 3-D reconstructions is striking. In the past a separate preoperative examination (either aortography or possibly magnetic resonance angiography) to identify the vascular supply would have been regarded as mandatory. Other imaging tests such as radionuclide scintigraphy or ultrasound may answer specific questions in cases of pulmonary sequestration, but the wealth of information now available from a single spiral CT examination is remarkable. Quite apart from their aesthetic appeal, the main benefit of these readily produced 3-D reconstructions is an easy appreciation of what can be complex anatomy. Nevertheless, claims for the increased diagnostic gain from these 3-D reconstructions should not be too extravagant: the anomalous vessels would be identifiable on images presented in the standard transaxial format, although without such immediacy. Furthermore, demonstration of the venous drainage into the pulmonary circulation (for the classic intralobar sequestrations) may not be so readily obtained with a single spiral CT examination. However, the ability to extract so much information from a spiral CT examination represents a substantial advance on conventional CT scanning.

Spiral CT pulmonary angiography is an effective way of demonstrating pulmonary embolism in segmental and larger arteries.⁴ The basic sign of a filling defect within a well opacified pulmonary artery is straightforward enough. The case report by Oliver *et al*² highlights the fact that there may be ancillary signs of pulmonary embolism on spiral CT scanning—in this case shift of the interventricular septum—which corroborates the diagnosis and, more controversially, provides prognostic information. Shift of the interventricular septum and other signs of right ventricular dysfunction are readily demonstrated on echocardiography, but in cases of suspected pulmonary embolism echocardiography does not provide the breadth of information of a spiral CT examination. For example, additional signs of pulmonary embolism, including a mosaic perfusion pattern of the lung parenchyma and radiographically cryptic pleural effusions or small pulmonary infarcts, can be readily picked up on spiral CT scanning. Conversely, because spiral CT scanning provides the “big picture”, an alternative diagnosis may be shown by spiral CT scanning in up to one third of patients investigated for suspected pulmonary embolism.⁵

The application of image processing to volumetric spiral CT data can be broadly divided into graphic 3-D realisations—for example, virtual reality bronchoscopy⁶—and the rendering of data so that it is suitable for quantitative analysis. However, progress towards routine volumetric (3-D) depictions of spiral CT data is likely to be slow.⁷ Even at this early stage of development it is possible to extract very precise volumetric measures of abnormal lung; the most obvious application is in the quantification of low attenuation lung (corresponding to emphysema) on inspiratory and expiratory spiral CT scans. Early results have shown remarkably good correlation between the extent of low attenuation lung derived from 3-D reconstructions of the lungs with functional indices of air flow obstruction and air trapping.⁸ With this new technique the entire lungs are evaluated, unlike the conventional “density mask” approach which can be applied only to individual CT sections, (which introduces problems with sampling). With the powerful combination of volumetric data from spiral CT scanning and advanced image processing, the excitement has only just begun.

1 Franco J, Aliaga R, Domingo ML, *et al*. Diagnosis of pulmonary sequestration by spiral CT angiography. *Thorax* 1998;53:1089–92.

2 Oliver TB, Reid JH, Murchison JT. Interventricular septal shift due to massive pulmonary embolism shown by CT pulmonary angiography: an old sign revisited. *Thorax* 1998;53:1092–4.

3 Remy J, Remy-Jardin M, Artaud D, *et al*. Multiplanar and three-dimensional reconstruction techniques in CT: impact on chest diseases. *Eur Radiol* 1998;8:335–51.

- 4 Remy-Jardin M, Remy J, Deschildre F, *et al.* Diagnosis of pulmonary embolism with spiral CT: comparison with pulmonary angiography and scintigraphy. *Radiology* 1996;200:699–706.
- 5 Cross JJ, Kemp PM, Walsh CG, *et al.* A randomized trial of spiral CT and ventilation perfusion scintigraphy for the diagnosis of pulmonary embolism. *Clin Radiol* 1998;53:177–82.
- 6 Chinn RJS, Mellor J, Yang GZ, *et al.* Three dimensional computed tomography bronchoscopy using clinical

datasets: a comparison with fiberoptic bronchoscopy. *Clin Radiol* 1997;52:837–41.

- 7 Rubin GD, Napel S, Leung AN. Volumetric analysis of volumetric data: achieving a paradigm shift. *Radiology* 1996;200:312–7.
- 8 Mergo PJ, Williams WF, Gonzalez-Rothi R, *et al.* Three-dimensional volumetric assessment of abnormally low attenuation of the lung from routine helical CT: inspiratory and expiratory quantification. *AJR* 1998;170:1355–60.

Thorax 1998;53:1089–1092

Diagnosis of pulmonary sequestration by spiral CT angiography

José Franco, Roberto Aliaga, María L Domingo, Pedro Plaza

Abstract

The diagnosis of pulmonary sequestration traditionally requires arteriography to identify abnormal systemic vessels feeding the abnormal portion of the lung. Non-invasive imaging techniques have recently been used to replace arteriography. Conventional computed tomographic (CT) scanning is, however, at a disadvantage because of its inability to obtain multiplanar images. The combination of slip ring CT scanning and computerised three-dimensional reconstruction (spiral CT angiography) can be used to visualise the anatomical detail of a wide range of vessels within the lung. Four cases of pulmonary sequestration are reported which were successfully diagnosed using spiral CT angiography. Spiral CT scanning allows simultaneous imaging of anomalous vessels and lung parenchyma in a single examination and is particularly useful in the diagnosis and assessment of pulmonary sequestration.

(*Thorax* 1998;53:1089–1092)

Keywords: pulmonary sequestration; spiral computed tomography

Pulmonary sequestration is a rare congenital pulmonary disorder defined as an area of dysplastic and non-functioning pulmonary tissue with an anomalous systemic blood supply.¹ It has been classically described in two forms— intralobar sequestrations located within the visceral pleura and surrounded by normal lung, and extralobar sequestrations which have a separate pleural covering. Both types are supplied with blood from the aorta or its branches. The venous return of the intralobar sequestration is usually via the pulmonary veins while extralobar sequestrations generally have systemic venous drainage. Nevertheless, many variations and combinations of these classical patterns have been described.²

Traditionally, the diagnosis of pulmonary sequestration requires arteriography to identify abnormal systemic vessels feeding the abnor-

mal portion of the lung. More recently, other procedures have been advocated as a less invasive means of identifying the anomalous artery. Although conventional computed tomographic (CT) scanning can show both abnormal lung parenchyma and the systemic arterial supply,³ it lacks the multiplanar images which limits its usefulness in the diagnosis of sequestration. With the advent of helical technology, spiral CT angiography is able to delineate the aorta and its branches. The role of CT scanning in evaluating suspected pulmonary sequestration should therefore be re-evaluated.⁴

In this report we describe the use of spiral CT angiography to image the aberrant systemic artery in four cases of pulmonary sequestration.

Methods

We performed four CT angiography studies with a PQ2000S helical scanner (Picker International Inc, Highlands Heights, Ohio, USA). Spiral volumetric CT scanning was performed with 4 mm slice thickness, 4 mm table speed, 3 mm reconstruction index, and smooth reconstruction algorithm. A non-ionic contrast medium (120 ml, iodine 300 mg/ml) was administered at a rate of 3 ml/s via the antecubital vein.

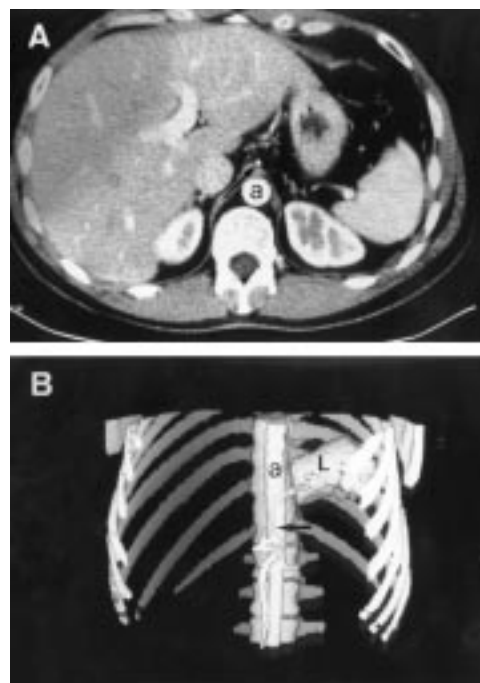

Figure 1 Spiral CT scan of case 1. (A) Contrast enhanced CT axial image showing the small aberrant artery (arrow) adjacent to the upper abdominal aorta (a). (B) Anterior view of helical CT angiogram. The anomalous artery (arrow) feeding the pulmonary lesion (L) arises from the coeliac axis.

Department of Pneumology

J Franco
P Plaza

Department of Radiology

R Aliaga
M L Domingo

University Hospital Dr. Peset, Valencia, Spain

Correspondence to:
Dr J Franco, Centro de Especialidades de Alzira, Hort dels Frares 60, E-46600 Alzira, Valencia, Spain.

Received 23 February 1998
Returned to author
13 May 1998
Revised manuscript received
8 July 1998
Accepted for publication
20 August 1998

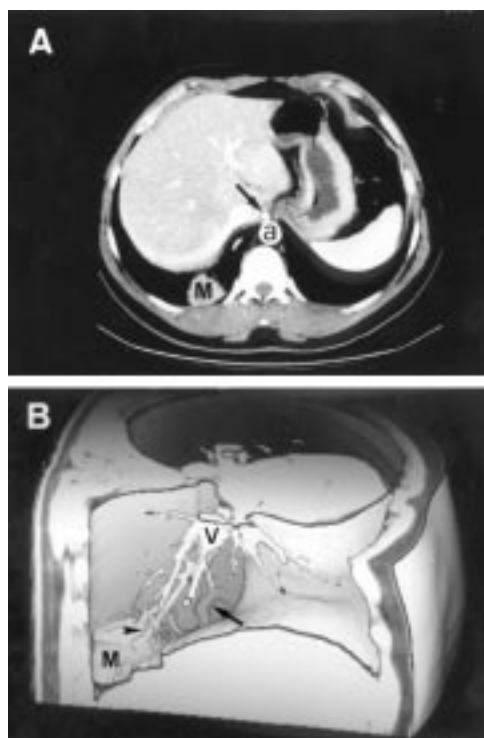

Figure 2 Spiral CT scan of case 2. (A) Contrast enhanced CT axial image showing the pulmonary mass (M) supplied by an anomalous systemic artery (arrow) arising from the upper abdominal aorta (a). (B) Right view of helical CT angiogram showing the course of the arterial vessel (arrow) to the pulmonary mass (M). Note the venous drainage (arrowhead) to the pulmonary veins (V).

A 25 second scan delay was used in order to optimise contrast in the systemic arterial phase of the study. Three-dimensional reconstruction (3D) was performed with a Voxel Q work station using a shaded surface display (SSD) program with segmentation option.

Case reports

CASE 1

A 32 year old man with a 34 pack-year history of cigarette smoking who still smoked two packs a day was admitted to the smoking cessation programme at our hospital. There was a history of pneumonia at the age of 14. A chest radiograph showed localised air trapping in the left lower lobe. A spiral CT scan (fig 1) revealed a multicystic lesion in the posterior basal segment of the left lower lobe supplied by an artery derived from the coeliac axis; venous return to the pulmonary veins was also demonstrated. The presence of the anomalous systemic artery and venous drainage were confirmed by aortography. The patient was asymptomatic and refused surgery.

CASE 2

A 28 year old man presented with a one month history of recurrent haemoptysis. He smoked one pack of cigarettes daily. Chest radiography showed a mass, 4 cm in diameter, in the right lower lobe. Bronchoscopic examination indicated that the source of bleeding was the right lower lobe but no endobronchial lesions were seen. A spiral CT scan (fig 2) revealed a homogeneous mass in the right lower lobe contigu-

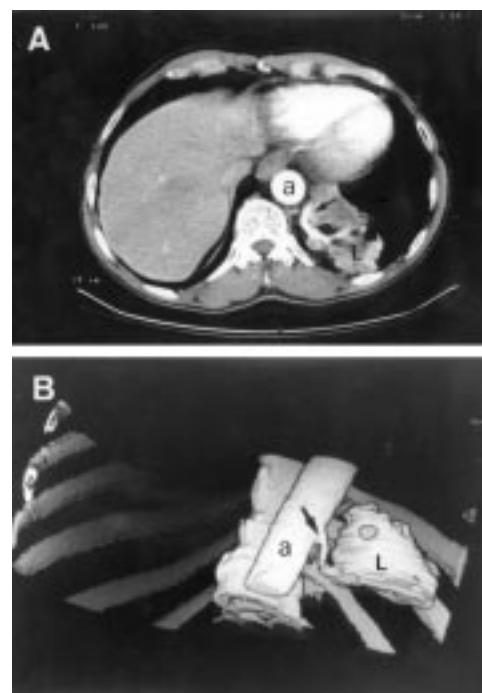

Figure 3 Spiral CT scan of case 3. (A) Contrast enhanced CT axial image showing an anomalous systemic artery (arrow) feeding the pulmonary lesion (L) in the left lower lobe. (B) Left oblique view of helical CT angiogram demonstrating the anomalous artery (arrow) originating from the left wall of the thoracic aorta (a).

ous to the diaphragm and identified its anomalous arterial supply derived from the upper abdominal aorta just above the coeliac artery; venous drainage into the pulmonary veins was also visualised. Intralobar pulmonary sequestration was confirmed by aortography and thoracic surgery.

CASE 3

A 65 year old male cigarette smoker had a two week history of productive cough and fever. The patient improved with antibiotic therapy but a persistent cough developed. Radiography of the chest showed partial collapse of the left lower lobe and a mass like opacity with an air-fluid level. A CT scan demonstrated a non-homogeneous mass with multiple cystic appearing spaces and cavitation involving the posterior basal segment of the left lower lobe. Fibreoptic bronchoscopic examination disclosed no abnormality. A percutaneous fine needle aspiration biopsy specimen of the lesion revealed non-diagnostic findings. Spiral CT angiography (fig 3) showed a feeding systemic artery arising from the descending thoracic aorta and venous drainage to the pulmonary veins. At surgery an infected intralobar sequestration was found.

CASE 4

A 41 year old man was admitted to hospital with a 48 hour history of fever and pleuritic chest pain. There was no history of use of tobacco. Chest radiography revealed a homogeneous density in the right lower lobe. He was diagnosed as having pneumonia and treated with clarithromycin. One month later he was

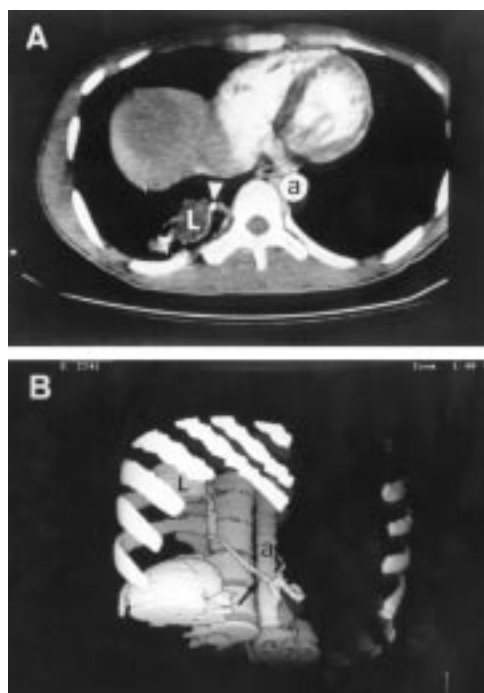

Figure 4 Spiral CT scan of case 4. (A) Contrast enhanced CT axial image showing a systemic artery (arrowhead) feeding the pulmonary lesion (L) in the right lower lobe. (B) Right oblique view of helical CT angiogram showing the anomalous systemic artery (arrow) arising from the coeliac axis. a = aorta.

readmitted with clinical deterioration, unproductive cough, weakness, anorexia, weight loss, and fever. Chest radiography showed a diffuse and bilateral micronodular pattern with persistence of the right lower lobe density. Miliary tuberculosis was confirmed by histopathological examination of a transbronchial biopsy specimen and positive culture of bronchial aspirate. A spiral CT angiogram (fig 4) revealed a focal area of increased density in the right lower lobe supplied by an artery originating from the coeliac axis. An abdominal aortogram showed the anomalous artery and the venous return via the pulmonary veins. Because the lower pulmonary veins were not included in the upper sections of pre-established contrast enhanced helical CT acquisition, in this case spiral CT angiography could not identify the venous drainage. Surgery was not considered at the time this case was presented.

Discussion

Both intralobar and extralobar sequestration characteristically involves the lower lobes of the lungs. Intralobar pulmonary sequestration accounts for 73% of all sequestrations and has a predilection for the posterior basal segment of the lower lobes. It occurs slightly more often in the left lung than in the right.² The blind ending bronchi, which may become distended trapping mucus, are prone to infection. In about two thirds of the cases reported the first symptoms occur after the age of 10 years and are usually secondary to a superimposed infection. Productive cough, fever, haemoptysis, recurrent pneumonia, and chest pain are typical presenting complaints. Extralobar se-

questrations are frequently discovered during the neonatal period in infants with other congenital anomalies. The clinical picture is usually dominated by the associated anomalies although infection can occur, especially if there is a communication with the oesophagus or the stomach. Extralobar sequestrations that are not diagnosed in newborn infants are often asymptomatic and detected on routine radiography.

In case 1 pulmonary sequestration was detected by routine radiography, while in case 2 haemoptysis was the presenting symptom of an intralobar sequestration. Case 3 had an intralobar sequestration typically manifested by symptoms of infection and case 4 had concomitant disseminated tuberculosis.

Plain radiographs of the chest often show a single homogeneous opacity or, less commonly, a cystic mass in the base of one lung that can sometimes suggest the diagnosis of sequestration.¹ Less specific findings include recurrent pneumonia and focal bronchiectatic changes. The principal objective for diagnosis of pulmonary sequestration is to identify the systemic artery supply. With this information, imaging can distinguish sequestration from other causes of lung opacity. Because accessory arteries, pleural investment, and venous drainage are adequately determined intraoperatively, at some institutions only the presence and location of an aberrant systemic artery are considered essential for preoperative assessment for any symptomatic pulmonary sequestration.⁴

Imaging strategies for suspected pulmonary sequestration are based on case reports or small series since it is a rare congenital disorder and no study exists that objectively compares imaging techniques for detection, definition, or cost effectiveness.⁴ Since the definitive step in the diagnosis of sequestration is the demonstration of the systemic arterial supply, for a long time diagnosis was made by conventional angiography. More recently all imaging techniques capable of showing the artery have been implicated in evaluating sequestration. Magnetic resonance (MR) imaging and MR angiography can be used together to diagnose pulmonary sequestration in a single non-invasive examination.⁵ Nevertheless, MR cannot accurately evaluate lung parenchyma and the airways and must be considered in terms of cost and availability. Sonography requires a favourable acoustic window and is ideally suited for evaluating the chest prenatally and postnatally.⁶ Other non-invasive techniques for evaluation of sequestration such as scintigraphy are only rarely necessary.

In all four cases described in this report spiral CT angiography successfully delineated the origin and course of the anomalous systemic artery. Axial images were enough to make the diagnosis but three-dimensional reconstruction aided both radiologists and referring clinicians by demonstrating anatomical relationships, particularly for vessels orientated in the z axis.⁷ On the other hand, venous drainage was also identified in the three cases in which lower pulmonary veins were included in contrast enhanced helical CT scans. We have performed

three-dimensional reconstruction (3D-SSD) segmentation for a better understanding of the anatomy of the abnormal systemic arteries. However, as shown in case 2, three-dimensional imaging dedicated to the venous drainage can also be made.⁸

Spiral CT angiography is a minimally invasive technique for vascular imaging that is made possible by combining slip ring CT scanning and computerised three-dimensional reconstruction.⁹ Spiral CT angiography has several advantages over other non-invasive vascular imaging techniques.⁴⁻¹⁰ CT scanning, with its superior spatial resolution, yields the most information about the bronchial anatomy and the pulmonary parenchymal lesion. Sonography and MRI cannot evaluate lung abnormalities accurately although MRI can reveal the cystic nature of many intralobar sequestrations as well as the variable solid, fluid, haemorrhagic, and mucus-containing components. MR angiography is hampered by artefacts caused by respiratory motion whereas this problem is generally avoided in helical CT scanning. CT angiography is less expensive than MR angiography and can be used on patients with a metallic device or who do not tolerate the MR examination. Furthermore, helical CT scanning is faster resulting in less sedation and reduced amount of contrast medium. The disadvantages of helical CT scanning are minor and arise from exposure of

the patient to ionising radiation and the administration of intravenous contrast material.

In summary, we report four cases of pulmonary sequestration successfully diagnosed using spiral CT angiography. By allowing simultaneous imaging of anomalous vessels and parenchymal lesions in a single examination, spiral CT angiography is a particularly efficacious technique and has the potential to become the procedure of choice in the diagnosis and assessment of pulmonary sequestration.

- 1 Felker RE, Tonkin ILD. Imaging of pulmonary sequestration. *AJR* 1990;154:241-9.
- 2 Savic B, Birtel FJ, Tholen W, et al. Lung sequestration: report of seven cases and review of 540 published cases. *Thorax* 1979;34:96-101.
- 3 Ikezoe J, Muruyama S, Godwin JD, et al. Bronchopulmonary sequestration: CT assessment. *Radiology* 1990;176:375-9.
- 4 Frush DP, Donnelly LF. Pulmonary sequestration spectrum: a new spin with helical CT. *AJR* 1997;169:679-82.
- 5 Doyle AJ. Demonstration of blood supply to pulmonary sequestration by MR angiography. *AJR* 1992;158:989-90.
- 6 May DA, Barth RA, Yeager S, et al. Perinatal and postnatal chest sonography. *Radiol Clin North Am* 1993;31:499-516.
- 7 Johnson PT, Fischman EK, Duckwall JR, et al. Interactive three-dimensional volume rendering of spiral CT data: current applications in the thorax. *Radiographics* 1998;18:165-87.
- 8 Rémy J, Rémy-Jardin M. Spiral CT angiography of pulmonary vessels. In: Rémy-Jardin M, Rémy J, eds. *Spiral CT of the chest*. Berlin: Springer-Verlag, 1996: 231-64.
- 9 Dillon EH, van Leeuwen MS, Fernandez MA, et al. Spiral CT angiography. *AJR* 1993;160:1273-8.
- 10 Amitai M, Konen E, Rozenman J, et al. Preoperative evaluation of pulmonary sequestration by helical CT angiography. *AJR* 1996;167:1069-70.

Thorax 1998;53:1092-1094

Interventricular septal shift due to massive pulmonary embolism shown by CT pulmonary angiography: an old sign revisited

T B Oliver, J H Reid, J T Murchison

Department of Clinical Radiology, University Hospital of Wales, Cardiff, UK
T B Oliver

Department of Radiology, Borders General Hospital, Melrose, UK
J H Reid

Department of Clinical Imaging, Royal Infirmary of Edinburgh, Edinburgh, UK
J T Murchison

Correspondence to:
Dr JT Murchison,
Department of Clinical Imaging, Royal Infirmary of Edinburgh, Lauriston Place, Edinburgh. EH3 9YW, UK.

Received 5 March 1998
Returned to author
13 May 1998
Revised manuscript received
3 July 1998
Accepted for publication
20 August 1998

Abstract

The computed tomographic (CT) pulmonary angiogram appearances of acute right ventricular dysfunction due to massive pulmonary embolus in a patient are described. Abnormal findings comprised right ventricular dilatation, interventricular septal shift, and compression of the left ventricle. These changes resolved following thrombolysis. Use of CT pulmonary angiography to diagnose pulmonary emboli is increasing. Secondary cardiac effects are established diagnostic features shown by echocardiography. These have not been previously described but are important to recognise as they may carry important prognostic and therapeutic implications.

(*Thorax* 1998;53:1092-1094)

Keywords: pulmonary embolism; right ventricular dysfunction; spiral computed tomography; pulmonary angiography

A 43 year old man collapsed while out walking. On admission to hospital he was dyspnoeic and cyanosed. On direct questioning he admitted to right leg pain. Examination showed that his heart rate was 105 beats/min, respiratory rate was 28 breaths/min, and blood pressure was 100/60 mm Hg. His jugular venous pressure was raised but examination was otherwise normal. Electrocardiography demonstrated sinus tachycardia; the chest radiograph was normal. Measurement of arterial blood gas tensions confirmed hypoxaemia with hypocapnia (PO₂ 8 kPa on 6 l/min oxygen, Pco₂ 4 kPa). An echocardiogram demonstrated dilatation of the right ventricle. The clinical features of syncope, cyanosis and dyspnoea with engorged neck veins in a patient with a normal chest radiograph and clinical suspicion of deep venous thrombosis led to a presumptive diagnosis of pulmonary embolus.

A computed tomographic (CT) pulmonary angiogram was performed. A 3 mm spiral scan, reconstructed at 1.5 mm intervals, was undertaken on a Hi Speed Advantage scanner (General Electric Medical Systems, Milwaukee, Wisconsin, USA) using 150 ml of contrast (200 mg I/ml) at 4 ml/s. This showed multiple pulmonary emboli within the main and segmental pulmonary arteries. In addition there was dilatation of the right ventricle and atrium with normal wall thicknesses, the interven-

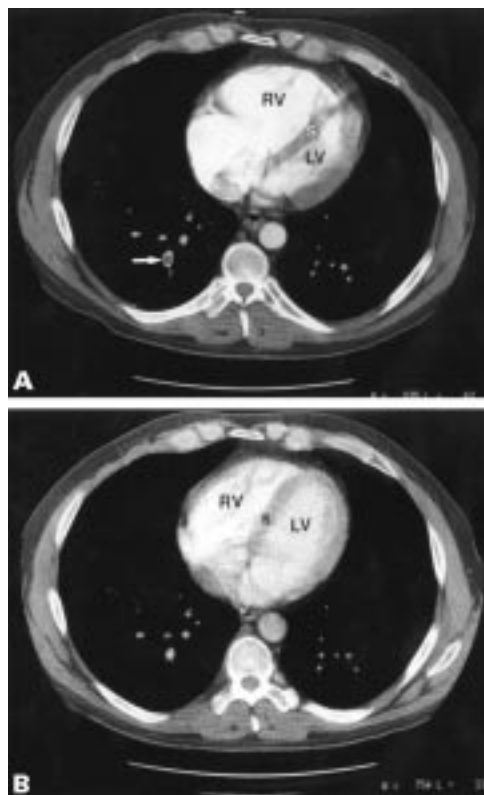

Figure 1 Computed tomographic (CT) pulmonary angiograms at the level of the interventricular septum in a patient with massive pulmonary embolism. (A) The scan at presentation shows right ventricular dilatation and septal displacement which results in compression of the left ventricle. A filling defect due to an embolus is seen within a segmental branch of the descending right pulmonary artery (arrow). (B) Five days after thrombolysis the pulmonary embolus has resolved. The associated reduction in pulmonary artery pressure has allowed normal septal and ventricular appearances to return. The long axis of the heart now occupies a more normal position. RV = right ventricle, LV = left ventricle, S = interventricular septum.

tricular septum was displaced to the left, and there was compression of the left ventricle (fig 1A). These features persisted throughout the cardiac cycle. A central venous catheter was placed and tissue plasminogen activator was infused into the central pulmonary arteries. Immediately before treatment the central venous pressure was 22 mm Hg, right atrial pressure was 30 mm Hg, right ventricular pressure was 33/13 mm Hg, and pulmonary artery pressure was 33/20 mm Hg. Five hours after treatment the pulmonary artery pressure had reduced to 20/10 mm Hg and systemic blood pressure had increased to 160/70 mm Hg. A continuing anticoagulation regime was commenced. A venogram showed thrombus within the right popliteal vein. A repeat CT angiogram five days after treatment showed considerable reduction in the load of embolic material within the pulmonary arteries together with a return of the interventricular septum to its normal position and resumption of normal right and left ventricular morphologies (fig 1B).

Discussion

Massive pulmonary embolism sets in sequence a chain of physiological events that ultimately lead to reduced systemic cardiac output.¹ The

initial abrupt rise in pulmonary artery pressure causes increased right ventricular afterload which results in right ventricular dilatation and dyskinesia. Secondary effects of this are tricuspid regurgitation, right atrial enlargement, and loss of respiratory variation in calibre of the great veins. Increased right ventricular wall tension may reduce local coronary blood flow, resulting in ischaemia which impairs right ventricular function further. As the right ventricle dilates, the interventricular septum is displaced towards the left ventricle, the right ventricle assuming a circular axial configuration and the left ventricle a crescentic appearance more typical of the normal right ventricle. This septal shift, combined with the constraining influence of the pericardium, results in reduced left ventricular filling which is already compromised by reduced preload. The cardiac output falls.

Signs documenting this sequence such as right ventricular dilatation and hypokinesis (which may spare the apex), abnormal interventricular septal motion, pulmonary artery dilatation, tricuspid regurgitation, and loss in respiratory variation in inferior vena caval diameter can be detected at echocardiography. Echocardiographic assessment of the right ventricle has been recommended as an integral part of the investigative algorithm for suspected acute pulmonary embolus published recently by the British Thoracic Society working party.² "Right ventricular dysfunction" is an umbrella term which also includes more subjective echocardiographic findings such as abnormalities of the motion of the right ventricular wall. These findings are often encountered in lesser degrees of pulmonary embolus and have led to debate over the significance of the more objective signs. Acute right ventricular dilatation and interventricular septal shift have been associated specifically with massive pulmonary embolism^{3,4} and reversible septal displacement has been described in a series of patients requiring aggressive treatment for circulatory failure due to massive pulmonary embolism.³ Thrombolysis is an accepted treatment in massive life threatening pulmonary embolus and its administration in the case described here was associated with a rapid return of pulmonary and systemic arterial pressures towards normal. Recognition of the signs presented by CT scanning or echocardiography allows more aggressive therapy to be targeted to individuals at greatest risk.

CT pulmonary angiography is increasingly used to diagnose pulmonary embolus. It is non-invasive and quick to perform. In the case described the patient was imaged directly after initial assessment in the emergency room and spent less than 15 minutes in the imaging suite. Comparative studies have shown excellent correlation between CT and conventional pulmonary angiography in the detection of emboli in segmental or larger vessels and in many centres the technique has largely replaced conventional pulmonary angiography.^{5,6} Secondary signs of pulmonary embolus have not, to our knowledge, been described at CT pulmonary angiography. The interventricular septum is usually

clearly visualised by thoracic CT scanning following intravenous contrast. We have observed interventricular septal shift in several patients with acute pulmonary embolus. Septal shift may also be identified by CT scanning or MRI in patients with chronic pulmonary hypertension due to a variety of causes; however, an important distinguishing feature in such cases is co-existing thickening of the right ventricular wall, which is not observed in acute pulmonary embolus and was not apparent in the case presented here. A typical CT pulmonary angiogram will include in its acquisition time two or three cardiac cycles and some normal variation in the appearance of the cardiac chambers is to be anticipated over the length of the scan. Nevertheless, the constellation of CT findings of proximal emboli, enlargement of the right ventricle with normal wall thickness, interventricular septal shift, and crescentic axial left ventricular morphology which persists

throughout the CT scan is likely to be a reliable indication that an embolus of major proportions has occurred.

- 1 Goldhaber SZ. Pulmonary embolism. In: Braunwald E, ed. *Heart disease: a textbook of cardiovascular medicine*. Vol 2. 2nd ed. Philadelphia: WB Saunders, 1997: 1582–603.
- 2 British Thoracic Society, Standards of Care Committee. Suspected acute pulmonary embolism: a practical approach. *Thorax* 1997;52(Suppl 4).
- 3 Jardin F, Dubourg O, Gueret P, et al. Quantitative two-dimensional echocardiography in massive pulmonary embolism: emphasis on ventricular interdependence and leftward septal displacement. *J Am Coll Cardiol* 1987;10: 1201–6.
- 4 Kasper W, Geibel A, Tiede N, et al. Distinguishing between acute and subacute massive pulmonary embolism by conventional and Doppler echocardiography. *Br Heart J* 1993;70:352–6.
- 5 Blum AG, Delfau F, Grignon B, et al. Spiral computed tomography versus pulmonary angiography in the diagnosis of acute massive pulmonary embolism. *Am J Cardiol* 1994;74: 96–8.
- 6 Remy-Jardin M, Remy J, Deschildre F, et al. Diagnosis of pulmonary embolism with spiral CT: comparison with pulmonary angiography and scintigraphy. *Radiology* 1996; 200:699–706.

LETTERS TO THE EDITOR

Cardiac risks with β agonists

Martin *et al*¹ suggest that caution should be exercised when prescribing long acting oral β agonists to patients at risk of cardiac failure, based on results from a prescription event monitoring (PEM) study.

Firstly, all β_2 agonists (short and long acting, oral and inhaled) should be used with caution in patients with severe cardiovascular disease, as is pointed out in the package insert for all drugs of this class.

Secondly, the study does not provide any evidence on this issue. PEM studies are not designed to study causal relations but to generate new hypotheses. Although the authors have made an attempt to consider several potential biases in the analyses, the study design is inappropriate compared with, for

example, a prospective randomised controlled trial, and the results must be interpreted with great caution.

Thirdly, no support for an association between bambuterol and an increased risk for cardiac failure has been found in our review of preclinical studies, clinical studies (including >3000 patients/healthy volunteers), or post-marketing surveillance (based on >130 million treatment days).

Fourthly, according to the authors there have been no spontaneous reports of cardiac failure with bambuterol to the Committee on Safety of Medicines. This is in agreement with the WHO database Intdis, with no reports of cardiac failure for bambuterol.

Finally, the paper suggests a doubled asthma mortality in patients receiving salmeterol. In our opinion the reported higher relative risk for non-fatal cardiac failure for bambuterol and the doubled asthma mortality for salmeterol both appear equally explicable by factors other than direct causality, such as confounding by concomitant diseases and disease severity.

Thus, PEM data may be of help in identifying signals with new drugs, but there is little if any merit in comparing drugs used in different populations and introduced to the market at different times.

BERTIL LINDMARK
Department of Clinical Drug
Safety and Epidemiology,
Clinical R&D,
Astra Draco,
S221 00 Lund,
Sweden

- 1 Martin RM, Dunn NR, Freemantle SN, et al. The risk of non-fatal cardiac failure and ischemic heart disease with long acting β_2 agonists. *Thorax* 1998;53:558–62.

AUTHORS' REPLY Bertil Lindmark of Astra Draco makes five points about our study on the risk of non-fatal cardiac failure and ischaemic heart disease with long acting β_2 agonists. Firstly, he points out that all β_2 agonists should be used with caution in patients with severe cardiovascular disease. The cardiac effects of β_2 agonists are well described,¹ but there is limited evidence available on whether or not the risks of adverse cardiac effects differ depending on the dose and method of administration of the drug. Clearly, these are important questions for prescribing doctors faced with treating asthmatic patients with concomitant cardiac disease. An observational cohort study formed from health insurance databases from the Province of Saskatchewan, Canada found an increased relative risk of death from cardiovascular disease in users of β_2 agonists taken orally or by nebuliser, but not in users of β_2 agonists administered by metered dose inhaler.² The deaths occurred in patients with significant cardiac disease, suggesting that β_2 agonists taken orally or by nebuliser should be avoided in patients at high risk of cardiovascular events. We found that the oral β_2 agonist bambuterol, but not the inhaled β_2 agonist salmeterol, was associated with an increased risk of non-fatal cardiac failure. The results from both these studies are plausible as oral β agonists provide a greater systemic dose than that achieved with metered dose inhalers¹ and tachycardia and prolonged Q-T interval have been reported principally with nebulised or oral β agonists.² The advised total daily dose of oral bambuterol

Table 1 Rates of cardiac failure during the first month of exposure to bambuterol or a cardiovascular drug studied by prescription event monitoring (PEM)

Drug* (ranked by rate)	No. of patients with reported cardiac failure during month 1	No. of patient-months of exposure during month 1	Rate (events per 1000 months of exposure)	Mean (SD) age	Males (%)
Xamoterol	97	4 463	21.7	70.8 (13.9)	53.0
Nicorandil	73	11 578	6.3	66.9 (11.2)	61.1
Bambuterol	29	5 891	4.9	58.5 (18.6)	44.8
Losartan	53	12 990	4.1	63.5 (12.1)	40.2
Diltiazem	24	8 808	2.7	62.3 (13.9)	59.3
Enalapril	33	13 544	2.4	61.2 (14.9)	46.1
Perindopril	17	8 368	2.0	61.8 (12.7)	45.0
Nicardipine	17	9 517	1.8	62.9 (13.9)	48.4
Lisinopril	18	11 574	1.6	60.9 (14.3)	44.0
Ramipril	2	1 277	1.6	60.5 (12.4)	45.1
Amlodipine	12	12 085	1.0	61.8 (14.7)	46.9

*Betaxolol, doxazosin, isradipine not shown as number of patients with event was <2, or rate was <1.0 per 1000 patient-months of exposure.

(20 mg) is 200 times that of inhaled salmeterol (100 µg).³

Secondly, Dr Lindmark reiterates our point that the results must be interpreted with caution because the study was observational, and more definitive evidence would come from a prospective randomised trial. Nevertheless, hypotheses about drug safety concerns are often generated from observational studies.⁴ Such studies drive further research because they provide an "a priori" hypothesis and allow the formulation of a clinically relevant end point. Until results from prospective trials become available, observational research using cohort or case-control techniques remains an important source of evidence about the safety of drugs.

Thirdly, he states that a review by Astra Draco has found no evidence from pre-marketing or post-marketing studies of an association between bambuterol and cardiac failure. In general, pre-marketing studies have their own limitations,⁵ as evidenced by the recent withdrawal on safety grounds of two newly launched drugs.⁶ Similarly, different types of post-marketing surveillance studies, including PEM, have different advantages and disadvantages and, in general, one system cannot be relied upon to provide all the evidence needed.⁷ This point also applies in response to the fourth comment. In particular, it should be noted that there is gross under-reporting of suspected adverse drug reactions to the Committee on Safety of Medicines⁸ and other regulatory authorities, and there are many difficulties associated with interpreting data from spontaneous reporting schemes.⁹

Finally, as is stated clearly in our paper, it is possible that the association may be explained by factors such as confounding by concomitant disease and disease severity. Interestingly, the rate of cardiac failure associated with bambuterol in the first month of treatment was higher than for 11 cardiovascular drugs previously studied by PEM (table 1). Only two cardiac drugs, including the inotropic sympathomimetic xamoterol (licensed for use in mild heart failure) had higher rates of cardiac failure. Since it is highly unlikely that the rate of cardiovascular disease in the bambuterol cohort was higher than in cohorts of patients taking cardiac drugs, and the bambuterol cohort was the youngest, these data provide further evidence that an association cannot be discounted. Our findings require confirmation, but we remain concerned about the size and biological plausibility of the association.

RICHARD M MARTIN
NICHOLAS R DUNN
RONALD D MANN
SHAYNE N FREEMANTLE
*Drug Safety Research Unit,
Bursledon Hall,
Blundell Lane,
Southampton SO31 1AA,
UK*

- 1 Nelson HS. β -adrenergic bronchodilators. *N Engl J Med* 1995;333:499–506.
- 2 Suissa S, Hemmelgarn B, Blais L, et al. Bronchodilators and acute cardiac death. *Am J Respir Crit Care Med* 1996;154:1598–602.
- 3 Joint Formulary Committee. *British National Formulary Number 33*. London: British Medical Association and Royal Pharmaceutical Society of Great Britain, 1997:125–6.
- 4 Olsen JH. Interpretation in drug epidemiology. *Lancet* 1998;352:162–3.
- 5 Waller PC, Coulson RA, Wood SM. Regulatory pharmacovigilance in the United Kingdom: current principles and practice. *Pharmacoepidemiol Drug Safety* 1996;5:363–75.

- 6 Li Wan Po A, Zhang WY. What lessons can be learnt from withdrawal of mifepridil from the market? *Lancet* 1998;351:1829–30.
- 7 Lawson DH. Pharmacovigilance in the 1990s. *Br J Clin Pharmacol* 1997;44:109–10.
- 8 Martin RM, Kapoor KV, et al. Underreporting of adverse drug reactions to newly marketed, black triangle drugs in general practice in England: observational study. *BMJ* 1998;317:119–20.

Genetics and tuberculosis

Dr Richard Bellamy alludes to the important fact, frequently ignored by immunologists, geneticists and epidemiologists, that tuberculosis has several different clinical forms.¹ Physicians have emphasised the difference between primary tuberculosis, which is comparable to Lurie's susceptible rabbits with disseminated disease, and post primary tuberculosis, best characterised by smear positive pulmonary tuberculosis and Lurie's "resistant" rabbits. HLA associations with tuberculosis have indeed been inconsistent when all forms of tuberculosis are included. However, the HLA association with DR2, and particularly with its subtype DR15 in linkage disequilibrium with DQ5, was found only in patients with smear positive pulmonary tuberculosis.^{2,3} These observations have been refined using DNA based HLA typing and have confirmed a link with the genes *DRB1*1501* and *DQB1*0502*.⁴ Antibody levels to epitopes of the 38kDa antigen of *Mycobacterium tuberculosis* restricted antigens were higher, suggesting an enhanced immune responsiveness in those with HLA-DR15.³ The relative importance of the genes involved in susceptibility can be assessed by the gene frequency, but also by the attributable risk—that is, how much of the disease can be attributed to the presence or absence of a particular gene (34% with 95% confidence intervals of 16 to 43% were suggested for DR15 in one population³).

The Lurie experiment suggests that a comparison between patients with different forms of tuberculosis, matched by ethnic origin, may be valuable in identifying candidate genes for susceptibility to tuberculosis. Since smear positive pulmonary tuberculosis is responsible for transmission of the disease, an understanding of its pathogenesis will be especially important in finding new ways to control tuberculosis.

GRAHAM H BOTHAMLEY
*East London Tuberculosis Service,
Homerton Hospital,
London E9 6SR, UK*

- 1 Bellamy R. Genetic susceptibility to tuberculosis in human populations. *Thorax* 1998;53:588–93.
- 2 Brahmajothi V, Pitchappan RM, Kakkanaiah VN, et al. Association of pulmonary tuberculosis and HLA in South India. *Tubercle* 1991;72:123–32.
- 3 Bothamley GH, Schreuder GMT. Human leukocyte antigen, tuberculosis and *Mycobacterium tuberculosis*-specific antibody. *J Infect Dis* 1992;165:598.
- 4 Meyer CG, May J, Stark K. Human leukocyte antigens in tuberculosis and leprosy. *Trends Microbiol* 1998;6:148–54.

Chlamydia pneumoniae and asthma

The paper by Cook *et al*¹ examines the possible association between *Chlamydia pneumoniae* infection and asthma. The authors conclude that their data do not support this association. However, we feel that the sero-

logical tests performed give important information on the prevalence of infection, but are not sufficiently complete to make definitive conclusions on the incidence of acute *C pneumoniae* infection in the populations under study. The major pitfall in the study, as pointed out by the authors, is the small proportion of patients from whom a convalescent serum sample was drawn. Moreover, the arbitrary exclusion of IgM positive patients for the diagnosis of acute *C pneumoniae* infection may have been misleading since the possibility of cross reactivity with rheumatoid factor could have been effectively ruled out by using IgG absorption prior to IgM microimmunofluorescence determination.² Notwithstanding these facts, the authors conclude that the study does not support "an association between *C pneumoniae* antibody titres and the incidence of acute asthma attacks".

Analysis of table 1 indicates that the acute asthma and control populations appear to be significantly different in terms of age and sex distribution, the control population being significantly older and showing a male predominance. Both these factors are associated with increased *C pneumoniae* incidence and prevalence. The authors report using a logistic regression modelling method in which the age value is implemented as "± 10 years", which is roughly equivalent to the difference in mean age between the acute asthma and control populations.

This study is certainly noteworthy in that it underlines an association between *C pneumoniae* infection and severe chronic asthma, particularly "brittle" asthma, which will require further investigation in the future.

FRANCESCO BLASI
LUIGI ALLEGRA
PAOLO TARSIA
*Istituto di Tisiologia e Malattie dell'Apparato
Respiratorio,
Università degli Studi di Milano,
Pad. Litt, a
IRCCS Ospedale Maggiore di Milano,
Italy*

- 1 Cook PJ, Davies P, Tunnicliffe W, et al. *Chlamydia pneumoniae* and asthma. *Thorax* 1998;53:254–9.
- 2 Verkooyen RP, Hazenberg MA, Van Haaren GH, et al. Age-related interference with *Chlamydia pneumoniae* microimmunofluorescence serology due to circulating rheumatoid factor. *J Clin Microbiol* 1992;30:1287–90.

Chlamydia pneumoniae and asthma

I read with interest the recent report by Cook *et al*¹ in which they report that, compared with hospital controls, outpatients with chronic severe asthma had significantly more *C pneumoniae* antibody titres (IgG 64–256 and/or IgA ≥ 8) indicating previous infection, whereas unselected patients admitted to hospital for acute asthma attacks had titres similar to controls. They also found that serological evidence of acute (re)infection (presence of IgM, a fourfold change in titre, and/or IgG titre ≥ 1:512) was equal among groups.

These data are in accord with previous evidence suggesting an important role for chronic *C pneumoniae* infection as a promoter of asthma symptoms but a lesser role for acute infection as a cause for asthma exacerbations.² An additional recent report of positive therapeutic responses to antibiotics

in severe steroid dependent asthmatic patients (aged 13–65) further supports the possibility that antibody titres indicative of “previous infection” may also indicate persistent chronic infection.³

Acute primary (presence of IgM) or secondary (fourfold change in titre without IgM) *C pneumoniae* infection has been reported to initiate asthma in previously non-asthmatic individuals.⁴ Since the incidence of asthma in adults is very small (around one per 1000 per year) it is likely that most of the acute exacerbations occurred in patients who had had previous wheezing episodes. It would be interesting to know whether Cook *et al* can retrospectively identify any patients who had their very first wheezing episode; this might be easier in general practice than in a hospital based study.

DAVID L HAHN
Arcand Park Clinic,
Dean Medical Center,
3434 E Washington Avenue,
Madison,
WI 53704, USA

- 1 Cook PJ, Davies P, Tunnicliffe W, *et al*. *Chlamydia pneumoniae* and asthma. *Thorax* 1998;53:254–9.
- 2 Hahn DL. Intracellular pathogens and their role in asthma: *Chlamydia pneumoniae* in adult patients. *Eur Respir Rev* 1996;6:224–30.
- 3 Hahn D, Bulstein D, Luskin A, *et al*. Evidence for *Chlamydia pneumoniae* infection in steroid-dependent asthma. *Ann Allergy Asthma Immunol* 1998;80:45–9.
- 4 Hahn D. Incident wheezing and prevalent asthma have different serologic patterns of “acute” *Chlamydia pneumoniae* antibodies in adults. *Proceedings of the Third Meeting of the European Society for Chlamydia Research, Vienna, Austria*. Bologna: Societa Editrice Esculapio, 1996: 226.

Non-Hodgkin’s lymphoma with CFA

We read with interest the case report by Orchard *et al* on non-Hodgkin’s lymphoma arising in cryptogenic fibrosing alveolitis (CFA).¹ Although the authors state that this has not been described previously, we recently reported six cases of pulmonary B cell non-Hodgkin’s lymphomas arising in patients with autoimmune disorders, three of whom had CFA.² As in the case described by Orchard *et al*, prognosis in these three patients was much poorer than that in the patients with high grade pulmonary non-Hodgkin’s lymphomas unassociated with CFA, presumably due to the combined effects of the two diseases.

ANDREW NICHOLSON
BRYAN CORRIN
Department of Histopathology,
Royal Brompton Hospital,
Sydney Street,
London SW3 6NP
UK

- 1 Orchard TR, Eraut CD, Davison AG. Non-Hodgkin’s lymphoma arising in cryptogenic fibrosing alveolitis. *Thorax* 1998;53:228–9.
- 2 Nicholson AG, Wotherspoon AC, Jones AL, *et al*. Pulmonary B-cell non-Hodgkin’s lymphoma associated with autoimmune disorders: a clinicopathological review of six cases. *Eur Respir J* 1996;9:2022–5.

AUTHOR’S REPLY We are grateful to Dr Nicholson and Professor Corrin for pointing out their very interesting report, which was published after the original writing of our case report.

In the patient we reported the association with cryptogenic fibrosing alveolitis (CFA) alone whereas, interestingly, the three patients they report had CFA associated with other systemic autoimmune disorders. The fact that CFA alone may be associated with B cell lymphomas, and the poorer prognosis seen by Nicholson and Corrin in their patients, as well as ours, supports the hypothesis that chronic local stimulation of the lymphoid system may play an important part in the aetiology and prognosis of these tumours.

T R ORCHARD
C D ERAUT
A G DAVISON
Southend Hospital,
Westcliff on Sea,
Essex SS0 0RY
UK

BOOK REVIEWS

Respiratory Measurement. Göran Hedenstierna. (Pp 184, paperback; £19.95 (UK), £22.00 (overseas)). London: BMJ Books, 1998. ISBN 0 7279 1207 0.

A large amount of information has been packed into the 184 pages of this new guidebook in the Principles and Practice Series. This is a comprehensive review of the principles of ventilation and gas exchange with special emphasis on the application of pulmonary function measurement during anaesthesia. The book details physiological principles and gives practical measurement guidance, with common sources of error, in the normal circumstances and during anaesthesia. The content is concise, the style direct and occasionally hard going. The text is clear and the diagrams are worth a special mention for their clarity and simplicity. This is not a textbook for beginners and requires a moderate familiarity with the principles of respiratory physiology, and the rules which govern respiratory mechanics and gas measurement. This guide represents excellent value for money and would be equally at home in the pulmonary function laboratory as well as the anaesthetics department.—SR

Asthma: Basic Mechanisms and Clinical Management. 3rd Edition. Barnes PJ, Rodger IW, Thomson NC, eds.

(Pp 942; hardback; \$150.00). London: Academic Press, 1998. 0 12 079027 0.

This is the third edition of an established book. Aiming to bring together all the recent information on basic mechanisms of asthma and also cover clinical aspects and therapy in depth, this is achieved successfully. The scope of the book provides accessible reviews of all facets of asthma, from epidemiology and physiology to allergen avoidance, including recent developments in these fields. Modifications to the popular second edition include separate chapters on mediator antagonists and immunomodulators with consideration of the potential therapeutic benefits of intervening in the complex inflammatory and pharmacological pathways systematically covered in previous chapters. A new chapter on the pharmacoeconomics of asthma treatments provides a pertinent reminder that, after the wonders of basic science and the development of beneficial interventions, a wider perspective is required to successfully deliver benefits to those who require them. The addition of colour plates provides a welcome change to the previous black and white prints of the old edition which look a little drab in retrospect.

Well written by authorities in their fields and uniformly edited with an attractive presentation, this is an excellent book which succeeds in linking the rapidly developing body of knowledge on asthma with current treatment, while keeping the future constantly in mind.—AF

CORRECTION

Clinical features of non-smokers with α_1 -antitrypsin deficiency

The authors of the paper entitled “Clinical features and prognosis of life time non-smokers with severe α_1 -antitrypsin deficiency” by N Seersholm and A Kok-Jensen, which appeared on pages 265–8 of the April issue of *Thorax*, regret that some errors occurred in the text and in table 3. On page 267 the first line of column 1 should have read: “. . . 50 years at entry was **56%** compared with **50%** for the subjects over 50 years . . .”. Table 3 is reproduced here with the corrections shown in bold italics.

Table 3 Mean (SD) FEV₁ % predicted and FEV₁/FVC of index and non-index cases stratified by age at entry

	Index cases	Non-index cases	p value (t test)
All age groups	n = 27	n = 40	
FEV ₁ (% predicted)	54 (25)	100 (21)	<0.001
FEV ₁ /FVC	0.57 (0.18)	0.79 (0.13)	<0.001
N (%) with FEV ₁ % pred ≤70%	20 (74%)	3 (8%)	<0.001
Age at entry <50 years	n = 8	n = 26	
FEV ₁ (% predicted)	56 (37)	100 (19)	<0.001
FEV ₁ /FVC	0.53 (0.20)	0.80 (0.12)	<0.001
N (%) with FEV ₁ % pred ≤70%	4 (50%)	2 (8%)	<0.001
Age at entry ≥50 years	n = 19	n = 14	
FEV ₁ (% predicted)	50 (20)	101 (24)	<0.001
FEV ₁ /FVC	0.58 (0.17)	0.78 (0.14)	<0.001
N (%) with FEV ₁ % pred ≤70%	16 (84%)	1 (7%)	<0.001