

# Allergic aspergillosis: review of 32 cases

A. H. HENDERSON<sup>1</sup>

From the United Bristol Hospitals, Bristol 2, and the Royal Devon and Exeter Hospital, Exeter

The clinical, radiographic, and laboratory findings have been reviewed in a series of 22 patients with definite and 10 with probable allergic aspergillosis. Episodes of segmental shadowing occurred most frequently in the upper lobes and tended to recur in the same segment. Radiologically visible mucoid impaction of a large bronchus was demonstrated in eight cases, and saccular bronchiectasis in six cases, in the affected segments. Two patients have recovered, eight continued to experience episodic symptoms and shadows for up to 13 years, and 11 are on steroid therapy with relief of airways obstruction and prevention of further lung shadows. Four, together with five others who probably represent a late stage of the disease, have upper lobe contraction. One patient developed aspergillomas and one died with invasive aspergillosis. Sputum has remained positive in all except one patient. Precipitins were present in all cases. They varied widely in strength and appeared to be more closely related to the amount of antigenic exposure than to the severity of the allergic manifestations. Allergy to *Aspergillus fumigatus* probably plays a dominant role in the symptomatology of those with asthma of late onset; evidence of underlying atopic diathesis and of increased spore exposure could usually be adduced in these patients. A quantitative interaction of atopic diathesis and contact with a growing source of fungal antigens will result in a locally florid bronchial reaction, with plugging and subsequent dilatation. The peripheral shadows are consistent with areas of collapse distal to bronchial occlusion. The frequency and distribution of mucoid impaction found in this series suggest that allergic aspergillosis may be a major cause of this uncommon syndrome, which could represent an exaggerated form of bronchial plugging.

It has become increasingly apparent in recent years that allergic aspergillosis is one of the commoner causes of pulmonary eosinophilia and that it may cause permanent lung damage. An association between asthma and aspergillosis was noted in 1925 by van Leeuwen, Bien, Kremer, and Varekamp, and this has been confirmed by the finding of *Aspergillus* species more commonly in the sputum of patients with asthma than with other lung diseases (Pepys, Riddell, Citron, Clayton, and Short, 1959; Chakravarty, 1964). Conant, Smith, Baker, Callaway, and Martin (1944) described the occurrence of transient lung shadowing with sensitization to *Aspergillus* species, and in 1952 Hinson, Moon, and Plummer reported three patients who had experienced recurrent attacks of wheezy bronchitis with fever, lung shadows, eosinophilia, and bronchial plugging by viscid secretions containing scanty *Aspergillus fumigatus* hyphae. Immediate skin and bronchial hypersensitivity and precipitating serum antibodies to *A. fumigatus* extracts were demon-

strated by Pepys *et al.* (1959) and by Longbottom and Pepys (1964) in groups of similar patients. Campbell and Clayton (1964) reported positive skin tests in 99% and precipitins in 69% of patients with allergic aspergillosis, and Pepys (1966a) has emphasized the possible role of precipitins in its pathogenesis.

Allergic aspergillosis is not an uncommon condition, but there have been few comprehensive clinical accounts (Hinson *et al.*, 1952; Citron and Pepys, 1958; Hinson, 1958; Plummer, 1958; Golberg, 1962; Ellis, 1965; Scadding, 1967) or studies of its natural history. A series of 22 typical patients, together with 10 others who showed some features of allergic aspergillosis, is therefore here reported to illustrate the clinical spectrum of the disease.

## SUBJECTS

Five patients with allergic aspergillosis were seen in Bristol, forming part of a survey of 107 consecutive patients with chronic lung disease seen in one year

<sup>1</sup>Present address: Peter Bent Brigham Hospital, Boston, Mass., U.S.A.

(Henderson, English, and Vecht, 1968), and 17 were seen in Exeter during a period of eight months. Two of the Bristol and seven of the Exeter patients were newly diagnosed during the periods of study. The 10 other patients with probable allergic aspergillosis were drawn from the same sources.

#### DIAGNOSTIC CRITERIA

**ALLERGIC ASPERGILLOSIS** The diagnosis of allergic aspergillosis was regarded as established only if a positive skin test was associated with episodic airways obstruction (forced expiratory volume in one second less than 70% of vital capacity), transient lung shadows in different sites, eosinophilia (shown by an absolute blood eosinophil count of more than 500/cu. mm. at any time), and sputum containing 'abundant fungus' (see Methods).

**PROBABLE ALLERGIC ASPERGILLOSIS** All patients in this group had airways obstruction, a positive skin test, one or more but not all of the other listed criteria, and serum precipitins.

**ASPERGILLOMA** This diagnosis was established on the typical radiological appearance (Golberg, 1962), with supporting evidence that the mass was due to *Aspergillus* species.

**INVASIVE ASPERGILLOSIS** This diagnosis was established on the histological features with cultural identification of the fungus.

#### METHODS

Sputum and precipitins were investigated by a medical mycologist (Mary P. English) using the methods described by English and Henderson (1967).

**SPUTUM** Three specimens from each patient were examined. In an attempt to discount atmospheric contamination, sputum was regarded as positive only if 'abundant fungus' was present, defined thus: *A. fumigatus* cultured from more than one specimen or growing more than two colonies from one specimen. The finding of abundant, but not of scanty, fungus in the sputum has been shown to be associated with the presence of precipitins (English and Henderson, 1967).

**PRECIPITINS** Positive sera were arbitrarily graded into groups A to D, in descending order of strength, by 'reactivity', the maximum number of precipitation lines produced with any of the antigenic extracts tried, and 'range', the number of antigenic extracts with which a reaction occurred out of the number tried (Table I).

**SKIN TESTS** Intradermal tests using control and *A. fumigatus* antigens (Bencard) were performed. To

TABLE I  
CLASSIFICATION OF PRECIPITINS

Group	Reactivity (max. no. of lines)	Range (no. of antigens)
A	3-7	All of 6 or more
B	3-4	> 75% of 6 or more
C	1-2	> 75% of 7 or more
D	1-2	< 75% of 7 or more

avoid doubtful results, a positive result was recorded only when the test produced an immediate wheal greater than 12 mm. in diameter with erythema (++++) by the manufacturers' definition).

#### RESULTS

The clinical, radiological, and laboratory findings in patients with allergic aspergillosis are shown in Table II and those in patients with probable allergic aspergillosis in Table III.

**CLINICAL ANALYSIS** The series contained 168 female and seven male patients with allergic aspergillosis, and seven female and three male patients with probable allergic aspergillosis, thus showing a significant sex difference with a ratio of two females to one male ( $\chi^2$ - $P < 0.05$  for the total series, assuming equal sex ratio in community). Two patients were siblings (cases 5 and 6).

Eleven patients (cases 1 to 11) with allergic aspergillosis gave a history of lifelong asthma. The other 11 (cases 12 to 22) first experienced respiratory symptoms later, at ages ranging from 11 to 49 years (average 33 years).

Of the patients with late onset asthma, Table IV shows that eight (cases 12, 13, 15, 18 to 22) also showed other evidence of atopic diathesis. In addition, four (cases 12, 13, 17, 20) had had attacks of pneumonia or pertussis in infancy; only two (cases 14 and 16) gave no history of any of these features.

Pulmonary shadows were first demonstrated at ages ranging from 11 to 55 years. The average age of onset in patients with lifelong asthma was 24 years ( $\pm 4.2$  standard error of means) which is significantly different from the average age of 39 years ( $\pm 3.7$ ) in patients with late onset asthma (Student's *t* test  $P < 0.025$ ). The interval between the onset of symptoms and the appearance of shadows was at least 10 years in all of the former group but averaged less than one year in the latter, except three patients (cases 13, 17, 19) in the latter group, one of whom (case 17) had not previously attended hospital.

TABLE II

PATIENTS WITH ALLERGIC ASPERGILLOSIS: CLINICAL, RADIOGRAPHIC, AND LABORATORY DATA

Case No.	Age	Sex	Respiratory Symptoms			Lung Shadows					Bronchogram (year)	Pre-cipitins (group)	Steroid Treatment (years)	Exposure
			Age of Onset	Years now Symptom-free	Haemoptysis	Age of Onset	Duration of Intermittent Shadows (years)	Years since Last Shadow	Mucoid Impaction	Chronic Upper Lobe Contraction				
1	20	M	c. 2	0		20	1	0				D		
2	21	F	c. 2	0	+	18	3	0			Bronchiectasis 1967	A		
3	23	F	c. 2	0		22	1	0				A	5	
4	24	F	c. 2	0	+	17	4	3				D		
5	29	M	c. 2	0	+	15	?	?	+		Bronchiectasis 1967	A		
6	30	F	c. 2	0	+	16	13	1	+		Bronchiectasis 1964	D	3	
7	30	F	c. 2	0		13	10	7		+	Bronchiectasis 1952	A	5	Bird seed
8	37	F	c. 2	0		28	9	0	+		Normal 1959	A		
9	40	M	c. 2	0		16	7	7		+		C	7	
10	52	F	c. 2	0	+	49	3	0		+		A		
11	54	F	c. 2	0		54	1	0				A		
12	20	F	11	0		11	8	1	+		Bronchiectasis 1967	A		
13	57	F	15	0		47	9	1				A	8	
14	33	M	31	0		31	1	1			Normal 1966	D		Grain
15	34	M	31	0	+	32	1	2				D	2	Farmer
16	37	M	31	0	+	34	3	0	+		Normal 1964	A		Farmer
17	52	F	33	0		45	7	0	+			A		Farmer
18	36	F	35	0		35	1	0				D		Farm
19	55	F	35	0		55	1	0	+	+		A		
20	46	F	44	0	+	44	2	0		+		A		
21	51	F	46	2		46	3	2		+		C		
22	64	M	49	6	+	49	9	6			Bronchiectasis 1962	D		Farmer

All 32 patients with definite or probable allergic aspergillosis had airways obstruction, but not all gave a history of asthmatic attacks. Eighteen also had intermittent productive cough. Eleven (cases 2, 4 to 6, 10, 15, 16, 20, 22, 26, 28) had experienced scanty haemoptysis. Only four (cases 7, 10, 15, 22) gave a clear history of expectorating plugs in the sputum. Eleven (cases 1, 2, 9, 10, 12, 14, 16 to 18, 21, 22) were pyrexial with one or more episodes of pulmonary shadowing. New shadows were generally associated with an exacerbation of dyspnoea, and one patient had pleuritic pain; however, in some cases with current asthma (cases 14 and 18) there was no associated change in symptoms. The onset of the disease in previously healthy adults was characterized by a febrile illness with wheezy dyspnoea and a productive cough (cases 14 to 22).

**ENVIRONMENTAL FACTORS** Seven patients with definite and two with probable allergic aspergillosis gave a history suggesting contact with heavy doses of *A. fumigatus* spores. Five patients (cases 15 to 17, 19, 22) lived or worked on farms. One patient (case 7) kept pet birds, and two (cases 14 and 26) came into contact with straw or grain at work, *A. fumigatus* being cultured from the suspected source in each of these last three cases.

One patient (case 32) developed constant respiratory symptoms and lung shadowing after her bed had been moved close to the debris from birds' nests. One of the farmers (case 15) noted that his symptoms were exacerbated on several occasions after dealing with stored hay. One of the patients who worked with grain (case 14) developed symptoms for the first time within one month of starting this work. Increased environmental risk was present in six cases with late onset asthma and in only one with asthma since childhood (Table III).

**RADIOGRAPHIC ANALYSIS** The distribution of the radiographic lesions is shown in Table V.

The peripheral lesions consisted of segmental shadowing of variable extent with some deflation (Figs 1 and 2). They occurred significantly more commonly in the upper lobes (excluding the lingula) than in all the other lobes together (including the lingula) and were seen especially in the apical segments. The same segment was affected more than once in 17 patients. The recorded duration of the shadows ranged from one week to six months.

Mucoid impaction of large bronchi was seen in eight patients (cases 5, 6, 8, 12, 16, 17, 19, 20) (Figs 2, 3, and 4). These shadows were continuous

**TABLE III**  
**PATIENTS WITH PROBABLE ALLERGIC ASPERGILLOSIS: CLINICAL, RADIOGRAPHIC, AND LABORATORY DATA**

Case No.	Age	Sex	Respiratory Symptoms		Lung Shadows				Skin Test	Sputum	Eosinophilia (past or present)	Pre-cipitins (group)	Steroid Treatment (years)	Exposure	Comments
			Age of Onset	Haemoptysis	Age of Onset	Duration (years)	Years since Last Shadow	Chronic Upper Lobe Contraction							
23	25	F	c. 2	-	22	2	8	-	+	+	C	8	Straw	Necropsy: no <i>Aspergillus</i> , 1966	
24	32	F	c. 2	-	36	7	0	-	-	+	D			Bronchoscopy: constricted middle lobe bronchus, 1960	
25	42	M	c. 2	+	41	7	5	-	+	+	B			Pneumothorax and lung cyst with fluid level, 1966	
26	42	M	10	-	41	7	5	-	+	+	A			Bronchogram: upper lobe bronchiectasis, 1962	
27	51	F	31	+	41	7	5	-	+	+	D, A	5	Birds' nests	Progressive upper lobe fibrosis 10 years. Necropsy: upper lobe bronchiectasis and invasive aspergillosis, 1966	
28	52	F	c. 2	-	41	9	6	-	+	+	D, B			Bilateral aspergillomas, 4 years	
29	53	F	c. 2	-	41	9	6	-	+	+	D	2			
30	55	F	20	-	-	-	-	-	+	+	D				
31	50	M	c. 2	-	-	-	-	-	+	+	D				
32	55	F	14	-	-	-	-	-	+	+	A				

**TABLE IV**

PATIENTS WITH ALLERGIC ASPERGILLOSIS AND LATE ONSET RESPIRATORY SYMPTOMS: POSSIBLE CONTRIBUTORY FACTORS

Case No.	Features Suggesting Atopic Diathesis			Respiratory Illness in Childhood	Occupational Exposure
	Family History of Asthma	Atopic Eczema	Allergic Rhinitis		
12	-	-	-	-	-
13	+	+	-	++	-
14	-	-	-	-	+
15	-	-	+	-	+++
16	-	-	-	-	+
17	-	-	-	+	+
18	-	-	+	+	+
19	+	-	+	-	+
20	+	-	-	+	-
21	+	-	+	-	+
22	+	-	-	-	+
Total no. 11	4	1	4	4	6
	8				

with the hilum proximally and blunt-ended distally. Some incorporated a bronchial bifurcation. Their calibre varied widely from patient to patient. Some dilated bronchi appeared opaque one time and thick-walled with radiolucent contents at another. All except one of the affected bronchi supplied the upper lobes, a significant association. The segment supplied was in all cases the site of a previous peripheral opacity. The lesions persisted for several months and in two patients recurred.

Bronchograms, performed at some time in nine patients (Table II), showed saccular bronchiectasis involving mainly upper lobe segmental and smaller bronchi in six patients (cases 2, 5, 6, 12, 16) (Figs 2 and 4) and normal appearances in three (cases 7, 14, 22). In some segments which had been the sites of peripheral shadowing, dilated bronchi appeared truncated distally, as if still occluded. Saccular bronchiectasis was demonstrated in all cases with mucoid impaction where bronchography was subsequently performed.

Nine patients (cases 7, 9, 10, 19, 26, 29 to 32) (Fig. 5), probably all with long-standing allergic aspergillosis, showed some degree of chronic contraction of the upper lobes with linear opacities

**COURSE OF THE DISEASE** Two patients (cases 2 and 22) have been free of respiratory symptoms and shadows for two and six years respectively. Eleven patients (cases 1, 4, 6, 7, 9, 13 to 16, 19) are on steroid treatment for relief of airway obstruction, with prevention of new lung shadows when given in adequate doses. One patient (case

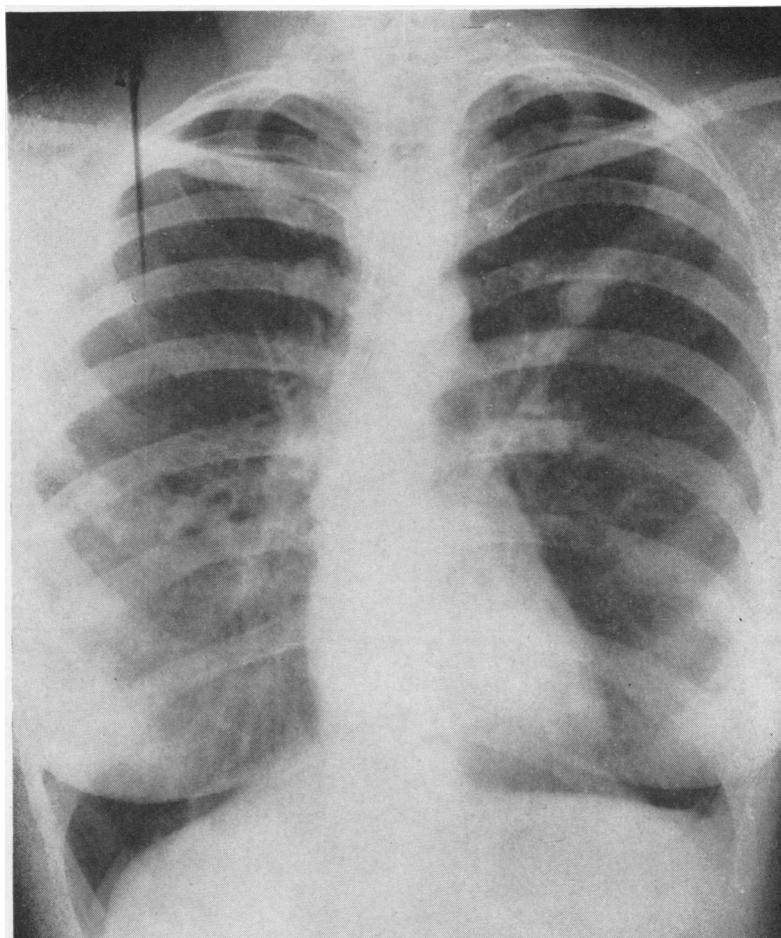

FIG. 1. Case 3. Chest radiograph showing bilateral shadows.

TABLE V

DISTRIBUTION OF LUNG SHADOWS IN PATIENTS WITH ALLERGIC ASPERGILLOSIS

Lobe/Segment	Sites of Peripheral Shadows (20 patients)			Sites of Mucoïd Impaction (8 patients)		
	No. of Patients <sup>1</sup>		Mean per Patient	No. of Patients <sup>1</sup>		Mean per Patient
	Right	Left		Right	Left	
Upper lobe Apical segment .. .. .	12	} 15		1	} 5	
Posterior segment .. .. .	7			0		
Anterior segment .. .. .	6			0		
Middle lobe/lingula .. .. .	5	6	0	0		
Lower lobe .. .. .	9	5	0	0		
Total .. .. .	39	31		1	8	
Total upper lobe (excluding lingula) .. .. .		45	2.25 ± 0.26 <sup>2</sup>		9	1.125 ± 0.125 <sup>2</sup>
Total other (including lingula) .. .. .		25	1.25 ± 0.20 <sup>2</sup>		0	0
Significance, Student's <i>t</i> test .. .. .			P < 0.005			P < 0.05

<sup>1</sup> In 17 patients peripheral shadows also recurred in the same segment, 10 in the upper lobes. In 2 patients mucoïd impaction also recurred in the same segment.

<sup>2</sup> Standard error of means.

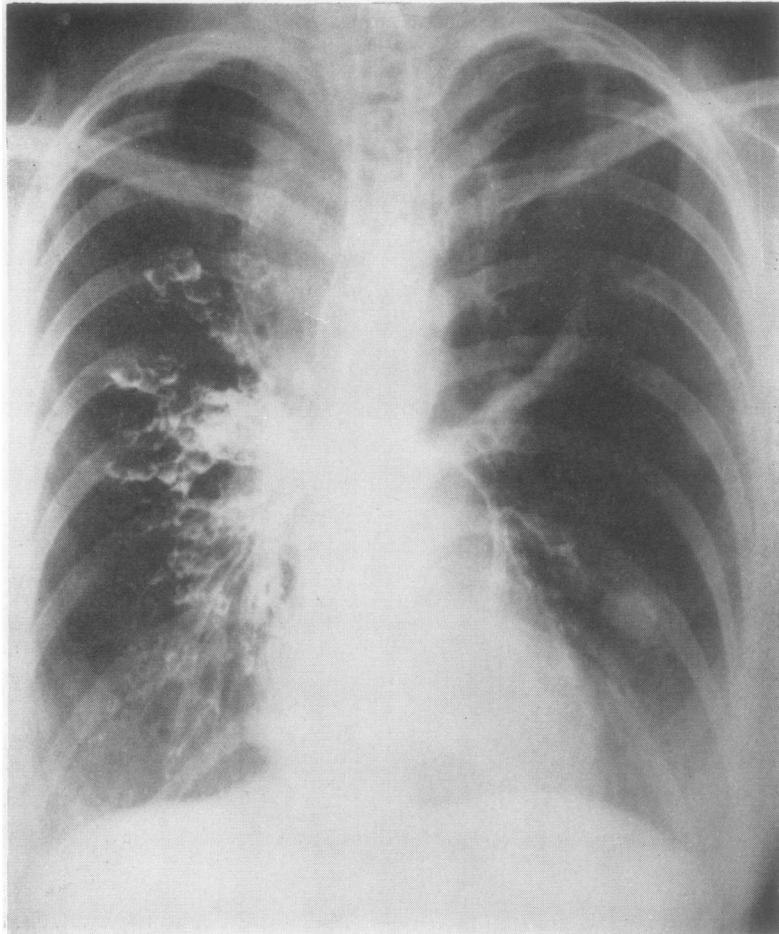

FIG. 2. Case 12. Chest radiograph with bronchogram showing right apical collapse, saccular bronchiectasis, and mucoid impaction of left apical bronchus.

5), who was first shown to have lung shadows 14 years ago, has experienced only minor episodes of asthma or infective bronchitis; no radiographs were taken in the intervening years, but there is now mucoid impaction without peripheral shadows (Fig. 3). The remaining eight patients are still subject to respiratory symptoms and recurrent shadows. The maximum recorded duration of intermittent shadowing in any patient was 13 years (case 6).

Of the nine patients with chronic upper lobe contraction and fixed airways obstruction, six were over the age of 50 years. Four had definite allergic aspergillosis, of long standing in two patients (cases 7 and 9), and with a history sug-

gestive of long-standing disease in the other two (cases 10 and 19). The five with probable allergic aspergillosis all showed evidence of chronic fungal infection and hypersensitivity, with positive skin test and precipitins; three (cases 30, 31, 32) had positive sputum, and three (cases 26, 30, 32) had had eosinophilia; lung shadows had been shown in two patients (cases 26 and 30), and upper lobe sacular bronchiectasis was demonstrated by bronchography in one (case 30) and necropsy in another (case 31). One (case 30) showed radiographic evidence of developing upper lobe fibrosis and then bilateral aspergillomas. Four patients (cases 7, 9, 30, 31) had been on steroids; one of these (case 31) (Fig. 5) was



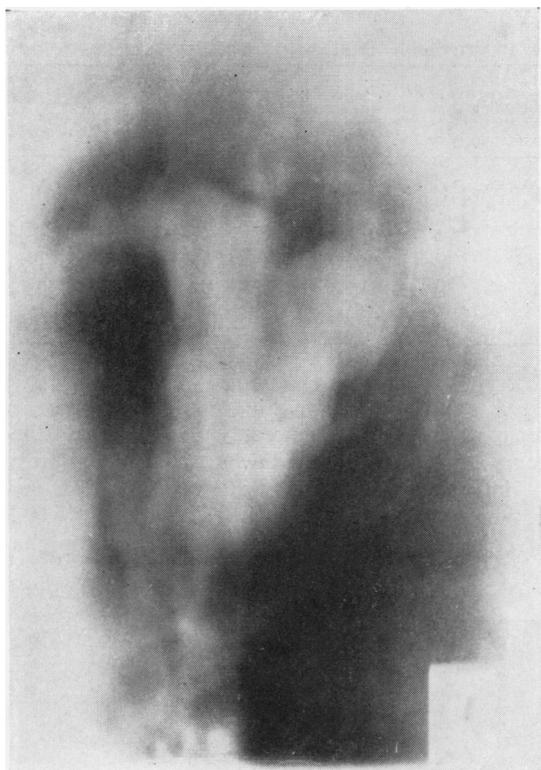

FIG. 3. Case 5. Left upper and middle zones of chest tomogram showing mucoïd impaction.

found at necropsy to have invasive aspergillosis with giant-cell granulomata containing hyphae of *A. fumigatus*.

**PRECIPITINS** Serum precipitins were present in all patients with allergic aspergillosis and ranged from strong (group A) to weak (group D). Table VI compares the clinical features, in patients not on steroids, of those with strong precipitins and those with weak precipitins. The possibility that steroids depress precipitins is supported by the finding that all patients with radiographic evidence of mucoïd impaction had strong precipitins except the one on steroid therapy (case 6), and by the fact that strong precipitins were found in only two patients on steroid therapy (cases 7 and 13), although no statistically significant conclusions could be drawn from this small series.

Strong precipitins were associated with every feature indicating heavier or more prolonged fungal growth. Patients with strong precipitins had a significantly earlier onset and longer dura-

tion of respiratory symptoms. They also had an earlier onset, longer duration, and, during the last five years, a higher frequency of demonstrated shadows, and a more recently continuing history of respiratory symptoms and pulmonary shadows, than the patients with weak precipitins, although these differences were not in this series separately of statistical significance. Conversely, the two patients (cases 21 and 22) who had been free of symptoms and shadows for some years both had weak precipitins.

Allergic episodes with lung shadows occurred both in patients with weak precipitins (cases 1 and 18) and in patients with precipitins as strong as are typically found in patients with aspergil-

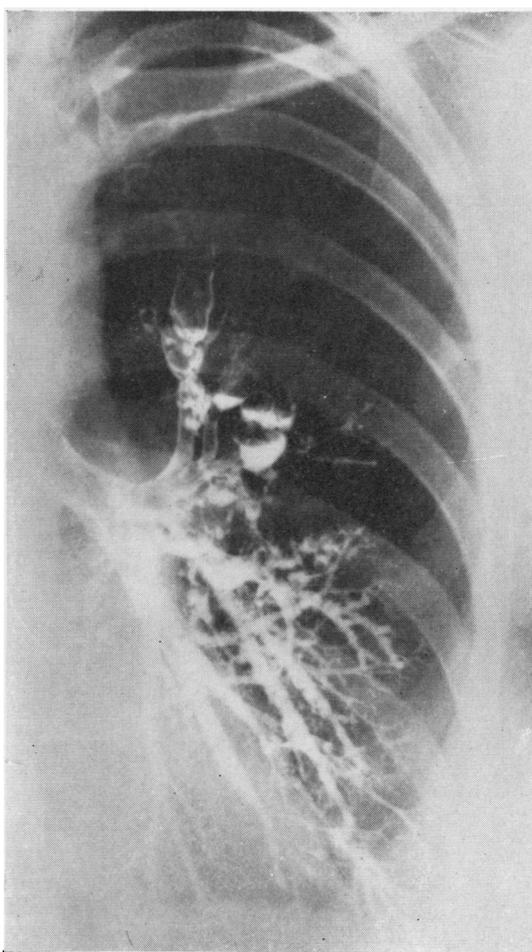

FIG. 4. Case 6. Left bronchogram showing characteristic saccular bronchiectasis and site of previous mucoïd impaction.

TABLE VI

ALLERGIC ASPERGILLOSIS: COMPARISON OF CLINICAL FEATURES AND STRENGTH OF PRECIPITINS

	Precipitins (excluding data from patients on steroids) <sup>3</sup>		Statistical Significance (Student's <i>t</i> test)
	Strong (group A or B)	Weak (group C or D)	
Asthma in childhood (no. of patients)	6 (7)	1 (4)	
Respiratory symptoms	15 ± 5.1 <sup>1</sup> (14)	33 ± 8.3 <sup>1</sup> (22)	P < 0.05 <sup>2</sup>
Average age of onset (yrs.)	24 ± 4.9 <sup>1</sup> (25)	7 ± 3.2 <sup>1</sup> (14)	P < 0.025
Average duration (yrs.)	0 (0)	1.6 (0.9)	
Average period now symptom-free (yrs.)	34 (33)	36 (29)	
Intermittent shadowing	4 (5)	3 (4)	
Average age of onset (yrs.)	0.1 (0.75)	2 (2)	
Average duration (yrs.)	5 (5)	4 (3.5)	
Average period now free of shadows (yrs.)	7 (7)	0 (1)	
Mucoid impaction (no. of patients)	7 (7)	0 (1)	
Total (no. of patients)	11 (13)	5 (9)	

<sup>1</sup> Standard error of means<sup>2</sup> One tailed test<sup>3</sup> Data from total patients in brackets.

loma. The strongest precipitins recorded were in fact those in cases 2 and 12, who both experienced current episodes of pulmonary eosinophilia: their sera reacted with all of six antigenic extracts tried, producing a maximum of seven

precipitation lines. Indirect evidence that the occurrence of a new shadow was associated with an immunological reaction was provided by another patient (case 8) with strong precipitin in whom the shadow and increased eosinophil

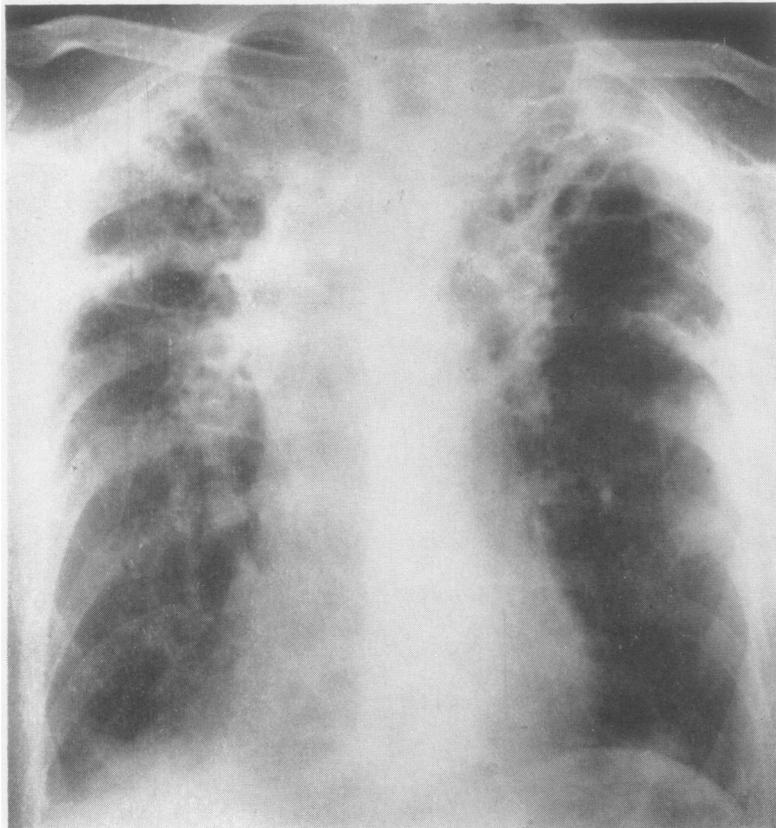

FIG. 5. Case 31. Chest radiograph showing bilateral upper lobe fibrosis.

coincided with the spontaneous recurrence of a wheal at the site of the intradermal test performed three weeks earlier.

**SPUTUM** All patients with allergic aspergillosis except case 22 were shown to have abundant *A. fumigatus* in the sputum during the period of this study, although this coincided with a pulmonary shadow in only 15 patients. The fungus was found in every case after examination of no more than three random specimens, in which sputum plugs were not noted. Case 22 with previously positive sputum had been symptom-free in recent years, and no sputum was available.

**EOSINOPHILIA** The blood eosinophil count, where it had been measured while the patient was not on steroid therapy, was above 500 per cu. mm. during all episodes of pulmonary shadowing, and above 1,000 per cu. mm. at some time in all cases and during all except three observed episodes of pulmonary shadowing. It was also raised in most cases during the intervals between episodes. A count of more than 4,000 per cu. mm. was recorded in two cases (cases 6 and 16), above 3,000 per cu. mm. in one other (case 15), and above 2,000 per cu. mm. in five others (cases 3, 7, 12, 14, 21).

**DIFFERENTIAL DIAGNOSIS** The pulmonary shadows had at some stage of the illness been attributed to tuberculosis in five patients, to bacterial pneumonia in two, and to carcinoma of the bronchus in two. Two siblings (cases 5 and 6) had missed over a year of school because the lung shadows of aspergillosis had been interpreted as tuberculous.

#### DISCUSSION

Positive skin tests to *A. fumigatus* antigens are present in about a quarter of all patients attending hospital in Britain with asthma (Pepys *et al.*, 1959; Henderson *et al.*, 1968), and it is possible that specific bronchial allergy to *A. fumigatus* is responsible for symptoms in many of these (Pepys, 1966a). About a quarter of them develop the full syndrome of allergic aspergillosis with pulmonary eosinophilia (Henderson *et al.*, 1968). Its diagnosis is here regarded as established only when all of the five defined criteria were fulfilled. These diagnostic features are intermittent and moreover may be characteristic only of one phase of the natural history of the condition. Ten additional patients with 'probable allergic aspergillosis', all with evidence of fungal infection and

hypersensitivity, were therefore included in this series in an attempt to broaden the time scale of the study.

**EPIDEMIOLOGY** No epidemiological data about the geographical distribution of atmospheric concentrations of *A. fumigatus* spores or of aspergillosis are available. However, it may be noted that more than three times as many cases of allergic aspergillosis were seen in Exeter as during a longer period in Bristol, whether the total number of cases or only new cases are considered; although these studies were not comparable, a real difference in prevalence might exist. In two similar surveys of 107 patients with chronic chest disease in Bristol and 52 patients in the more industrial city of Sheffield, slightly higher proportions of patients with established aspergillosis of all types and of patients with precipitins were found in Bristol, but these differences were not statistically significant (Henderson, English, and Vecht, unpublished data).

The aetiological importance of an environment rich in *A. fumigatus* spores has repeatedly been adduced in individual cases of invasive and allergic aspergillosis and is again apparent in this series (Coe, 1945; Hinson *et al.*, 1952; Robinson and McPherson, 1962; Stelling, Rhaney, Simmons, and Thomson, 1966). Aspergillosis is probably commoner in certain agricultural regions, where exposure to higher atmospheric spore concentrations may occur, but further epidemiological studies are needed to confirm this impression.

**EARLY AND LATE ONSET ASTHMA** Patients with allergic aspergillosis with early and late onset asthma were compared. While it is difficult to date the onset of allergic aspergillosis, it is apparent that shadows were first demonstrated at an earlier age in patients with asthma since childhood. This suggests that these patients are more susceptible to the disease. Acquired allergy to *A. fumigatus* is probably but one of many factors in the aetiology of their respiratory symptoms. In contrast, the short average interval of less than a year between the onset of symptoms and shadows in most patients with late onset asthma, when compared with an average interval of over 20 years in the former group, suggests that specific fungal allergy plays a more dominant role in this group. Evidence of a large infecting dose, such as an environment rich in spores, or previous lung disease where localized fungal growth might develop, was found more frequently in those in

whom asthma developed in adult life; most of these also showed features of underlying atopic diathesis. The data imply that the disease results from a quantitative interaction between atopic diathesis and contact with the fungal antigens.

**LUNG SHADOWS** The radiographic lesions reviewed in this series consisted of episodic segmental shadowing with deflation. This accords with the original description of lobar or segmental collapse and consolidation in different parts of the lung (Hinson *et al.*, 1952; Golberg, 1962), although total lung collapse has also been reported (Ellis, 1965). The lesions occurred significantly more frequently in the upper lobes; their tendency to recur in the same segment suggests that previous bronchial damage predisposes locally to further episodes.

**BRONCHIAL DILATATION** Saccular bronchiectasis was demonstrated in the segmental or smaller bronchi of an affected segment in six of the nine cases in whom bronchograms had at some time been performed. The appearances were similar to those described by Scadding (1967), who pointed out that a normal bronchiolar pattern is usually present distal to the lesions, in contradistinction to those found after tuberculosis or bacterial pneumonia, and who has also adduced evidence that they follow rather than precede the allergic episodes.

Opaque dilated bronchi, radiating from the hilum and characteristic of mucoid impaction of the bronchi as described by Shaw (1951) and by Harvey, Blacket, and Read (1957), were seen in over a third of the present cases. They were found in areas of previous peripheral shadowing associated with distal saccular bronchiectasis; locally impaired bronchial drainage from prior lung damage may therefore have contributed to their formation.

The distribution of these lesions was similar to that of the lung shadows. In previous reviews of mucoid impaction (Shaw, 1951; Harvey *et al.*, 1957) and of pulmonary eosinophilia and asthma (Crofton, Livingstone, Oswald, and Roberts, 1952; Young, 1955), the opacities were also found to occur most commonly in the upper lobes; earlier reports of these conditions may well have included unrecognized cases of allergic aspergillosis.

**SECONDARY INFECTION** Lung shadows may occur without fever or change of symptoms. However, secondary bacterial infection probably accounts

in some patients for the fever which is often associated and may respond to antibiotics, for the pleurisy which sometimes occurs, and for the sudden release of pus and resolution of the shadow following expectoration of a plug that has been reported in cases of allergic aspergillosis and of mucoid impaction (Plummer, 1958; Harvey *et al.*, 1957). Cystic areas were noted in the affected segments in some of the present cases; Shaw (1951) has described abscess cavities distal to mucoid impaction.

**HAEMOPTYSIS** Haemoptysis, a characteristic symptom of aspergillomas, occurred in half the present series but was always scanty; it may have been due to infected bronchiectasis or specifically to infection by *A. fumigatus*.

**COURSE OF DISEASE** Plummer (1958) noted that the manifestations of the disease gradually died out after a few years in most of his cases despite persistently positive sputum. All except one of our definite cases still had positive sputum, and only two had become free of all symptoms. Four of the older patients with established allergic aspergillosis had some contraction of the upper lobes with fixed airways obstruction, as had five similar patients with probable allergic aspergillosis who, it is suggested, might have had unobserved episodes of pulmonary eosinophilia earlier in the course of the disease. Some of the patients with upper lobe contraction had been on steroids and had no episodes of pulmonary eosinophilia for over five years, but upper lobe contraction occurred equally in patients not on steroids. Its presence did not preclude further episodes of lung shadowing. It probably represents a late stage of the condition, although proof of this requires more prolonged observation of known cases. It is of interest that Harvey *et al.* (1957) observed apical fibrosis in a number of asthmatic patients following mucoid impaction.

**PRECIPITINS AND PATHOGENESIS** The nature of the lung shadows and the significance of precipitins in allergic aspergillosis remain uncertain. It has been reported that all patients with episodic pulmonary eosinophilia can be shown, if the test is carried out with concentrated serum, to have precipitins as well as reagins, and that a precipitin-mediated Arthus-type skin reaction can often be produced. This has led to the suggestion that an analogous Arthus-type reaction underlies the development of the bronchial dilatation or lung shadows (Pepys, 1966a, b).

A bronchial reaction may, however, be mediated by reagins alone. Allergic aspergillosis differs from other examples of allergy to inhaled antigens in that the antigenic source can grow in the bronchial lumen. Locally, high concentrations of antigen may then provoke a florid reaction which allows continued growth of the trapped fungus; the resultant bronchial plugging will then lead to the development of distal areas of collapse; similar, more peripheral lesions are found in many patients dying with severe asthma (Dunnill, 1960). The presence of precipitins in non-allergic patients probably reflects the amount and duration of contact with the antigen (Henderson *et al.*, 1968). It has been said that the precipitins in allergic aspergillosis are usually weak, so providing conditions of antigen excess appropriate to the most vigorous reactions (Pepys, 1966b). The present data do not show an inverse relationship between the strength of precipitins and the frequency or severity of episodes of pulmonary eosinophilia. Allergic episodes were observed as commonly in those with strong precipitins as in those with weak precipitins. The strength of precipitins appeared rather to be directly related to the amount of antigen exposure. The occurrence of precipitins only in those asthmatic patients with positive skin tests who also experience pulmonary shadows would be a measure of the greater antigen exposure to be expected in these patients, both to initiate a reaction sufficiently florid to cause bronchial plugging and as a result of the vicious circle so set up.

The radiological features of the peripheral lung shadows and the few available pathological studies (Hinson *et al.*, 1952; Belcher and Plummer, 1960) do not exclude the possibility that most, if not all, of these are due simply to areas of non-specific collapse. The bronchiectasis that develops is peculiarly characteristic; that a bronchial Arthus-type reaction contributes to its pathogenesis remains an intriguing possibility, although bronchial dilatation may follow prolonged occlusion from many causes, and peripheral saccular bronchiectasis related to bronchial plugging is found in other cases of severe asthma (Leopold, 1961).

The predominantly upper lobe distribution of tuberculosis (Royal College of Physicians, 1948) has been considered to be related to poor perfusion of the upper lobes (Boyd, 1965); relative underventilation is probably a more relevant factor in determining the similar distribution of aspergillomas (Villar, Pimentel, and Costa, 1962; Golberg, 1962; Campbell and Clayton, 1964) and

of the lesions in allergic aspergillosis, where the fungus is growing within a lung cavity or bronchial lumen. Bronchiectasis of the upper lobes was found in only 1% of patients with known bronchiectasis by Perry and King (1940); although this may underestimate the real prevalence, since gravitational drainage tends to prevent the chronic bacterial infection which usually leads to its recognition, it is generally considered to be uncommon. In contrast, it is typical of allergic aspergillosis, where the secretions are viscid and not easily drained.

It is likely that host response to the fungal antigens becomes modified with the course of time and treatment so that episodes of asthma and pulmonary eosinophilia no longer occur. If there is little permanent lung damage, the nidus of fungal infection will be expectorated as the asthma is relieved (case 24). If permanent lung damage has resulted from earlier episodes, fungal colonization of the diseased air spaces will probably persist. It may then remain occult, or it may cause chronic lung contraction, attributable to persistent bronchial occlusion or to damage caused by hypersensitivity reactions in the lung parenchyma or by fungal endotoxins. The fungus may become invasive if host resistance is lowered (case 31), or it may form an aspergilloma (case 32). Aspergillomas are thought usually to arise in pre-existing lung cavities or necrotic lesions. Small fungal masses have, however, been demonstrated radiographically in bronchiectatic sacs (Vantrappen, Simons, Woestijne, and Gyselen, 1959), enlargement of aspergillomas and their cavities is well documented (Golberg, 1962; Macartney, 1964), and it is probable that they result from localized fungal growth in any poorly drained lung space (Pesle and Monod, 1954; Segretain, 1962; Villar *et al.*, 1962).

I should like to express my gratitude to all who have helped in the preparation of this paper: to Mary P. English for the mycological studies and for her continued encouragement; to Dr. Peter Watts for his assistance in the review of the radiographs; to Dr. J. E. G. Pearson and all the other physicians, surgeons, and general practitioners who have encouraged me to study patients under their care, including Dr. G. E. Adkins, Dr. D. R. Coles, Dr. M. Cranna, Dr. A. J. Daly, Dr. B. Finzel, Dr. J. A. S. Forman, Dr. P. W. Foster, Mr. J. L. Griffiths, Dr. G. H. Hall, Dr. B. R. Hillis, Dr. F. J. D. Knights, Dr. D. Mattingly, and Dr. D. B. Shaw. I am most grateful to Professor J. Pepys and Dr. J. Longbottom for their helpful criticism of the manuscript.

## REFERENCES

- Belcher, J. R., and Plummer, N. S. (1960). Surgery in bronchopulmonary aspergillosis. *Brit. J. Dis. Chest*, **54**, 335.
- Boyd, W. (1965). *Pathology for the Physician*. 7th ed., p. 307. Kimpton, London.
- Campbell, M. J., and Clayton, Y. M. (1964). Bronchopulmonary aspergillosis. A correlation of the clinical and laboratory findings in 272 patients investigated for bronchopulmonary aspergillosis. *Amer. Rev. resp. Dis.*, **89**, 186.
- Chakravarty, S. C. (1964). Incidence and significance of fungi in sputum in bronchopulmonary disease. *Acta tuberc. scand.*, **45**, 295.
- Citron, K., and Pepys, J. (1958). In *Fungous Diseases and Their Treatment*, ed. Riddell, R. W., and Stewart, G. T. p. 134. Butterworth, London.
- Coe, G. C. (1945). Primary bronchopulmonary aspergillosis, an occupational disease. *Ann. intern. Med.*, **23**, 423.
- Conant, N. F., Smith, D. T., Baker, R. D., Callaway, J. L., and Martin, D. S. (1944). *Manual of Clinical Mycology*. 1st ed. Saunders, Philadelphia and London.
- Crofton, J. W., Livingstone, J. L., Oswald, N. C., and Roberts, A. T. M. (1952). Pulmonary eosinophilia. *Thorax*, **7**, 1.
- Dunnill, M. S. (1960). The pathology of asthma, with special reference to changes in the bronchial mucosa. *J. clin. Path.*, **13**, 27.
- Ellis, R. H. (1965). Total collapse of the lung in aspergillosis. *Thorax*, **20**, 118.
- English, M. P., and Henderson, A. H. (1967). The significance and interpretation of laboratory tests in pulmonary aspergillosis. *J. clin. Path.*, **20**, 832.
- Golberg, B. (1962). Radiological appearances in pulmonary aspergillosis. *Clin. Radiol.*, **13**, 106.
- Harvey, C., Blacket, R. B., and Read, J. (1957). Mucoid impaction of the bronchi. *Aust. Ann. Med.*, **6**, 16.
- Henderson, A. H., English, M. P., and Vecht, R. J. (1968). Pulmonary aspergillosis: a survey of its occurrence in patients with chronic lung disease and a discussion of the significance of diagnostic tests. *Thorax*, **23**, 513.
- Hinson, K. F. W. (1958). In *Fungous Diseases and their Treatment*, ed. Riddell, R. W., and Stewart, G. T. p. 123. Butterworth, London.
- Moon, A. J., and Plummer, N. S. (1952). Broncho-pulmonary aspergillosis; a review and a report of eight new cases. *Thorax*, **7**, 317.
- Leeuwen, W. Storm van, Bien, Z., Kremer, W., and Varekamp, H. (1925). Ueber die Bedeutung kleinsporiger Aspergillus-Arten (Typus *Aspergillus fumigatus*) für die Aetiologie des Asthma bronchiale. *Z. Immun.-Forsch.*, **44**, 1.
- Leopold, J. G. (1961). Allergic pneumonia in chronic asthmatics. *Thorax*, **16**, 400.
- Longbottom, J. L., and Pepys, J. (1964). Pulmonary aspergillosis: diagnostic and immunological significance of antigens and C-substance in *Aspergillus fumigatus*. *J. Path. Bact.*, **88**, 141.
- Macartney, J. N. (1964). Pulmonary aspergillosis: a review and a description of three new cases. *Thorax*, **19**, 287.
- Pepys, J. (1966a). Pulmonary hypersensitivity disease due to inhaled organic antigens. *Postgrad. med. J.*, **42**, 698.
- (1966b). Pulmonary hypersensitivity disease due to inhaled organic antigens. *Ann. intern. Med.*, **64**, 943.
- Riddell, R. W., Citron, K. M., Clayton, Y. M., and Short, E. I. (1959). Clinical and immunologic significance of *Aspergillus fumigatus* in the sputum. *Amer. Rev. resp. Dis.*, **80**, 167.
- Perry, K. M. A., and King, D. S. (1940). Bronchiectasis; a study of prognosis based on a follow-up of 400 patients. *Amer. Rev. Tuberc.*, **41**, 531.
- Pesle, G. D., and Monod, O. (1954). Bronchiectasis due to aspergilloma. *Dis. Chest*, **25**, 172.
- Plummer, N. S. (1958). In *Fungous Diseases and Their Treatment*, ed. Riddell, R. W., and Stewart, G. T. p. 234. Butterworth, London.
- Robinson, C. L. N., and McPherson, A. R. (1962). Bronchopulmonary aspergilloma. *Canad. J. Surg.*, **5**, 411.
- Royal College of Physicians (1948). *Tuberculosis in Young Adults. Report on the Prophit Tuberculosis Survey 1935-1944* (1956). Lewis, London.
- Scadding, J. G. (1967). The bronchi in allergic aspergillosis. *Scand. J. resp. Dis.*, **48**, 372.
- Segretain, G. (1962). Pulmonary aspergillosis. *Lab. Invest.*, **11**, 1046.
- Shaw, R. R. (1951). Mucoid impaction of the bronchi. *J. thorac. Surg.*, **22**, 149.
- Strelling, M. K., Rhaney, K., Simmons, D. A. R., and Thomson, J. (1966). Fatal acute pulmonary aspergillosis in two children of one family. *Arch. Dis. Childh.*, **41**, 34.
- Vantrappen, G., Simons, C., Woestijne, K. P. van de, and Gyselen, A. (1959). Intracavitary and intrabronchial fungus masses. *Dis. Chest*, **35**, 528.
- Villar, T. G., Pimentel, J. C., and Freitas e Costa, M. (1962). The tumour-like forms of aspergillosis of the lung (pulmonary aspergilloma). A report of five new cases and a review of the Portuguese literature. *Thorax*, **17**, 22.
- Young, R. D. (1955). Prolonged pulmonary eosinophilia. *Brit. J. Tuberc.*, **49**, 129.