



IMAGES IN THORAX

Oleothorax

Till Plönes, Clemens Aigner

Department of Thoracic Surgery
and Thoracic Endoscopy,
Ruhrlandklinik, West German
Lung Center, University Hospital,
University Duisburg-Essen,
Essen, Germany

Correspondence to

Dr Till Plönes, Department of
Thoracic Surgery and Thoracic
Endoscopy, Ruhrlandklinik,
West German Lung Center,
University Hospital, University of
Duisburg-Essen, Essen D-40539,
Germany;
till.ploenes@rlk.uk-essen.de

Received 24 May 2017

Revised 10 January 2018

Accepted 15 January 2018

Published Online First

29 January 2018

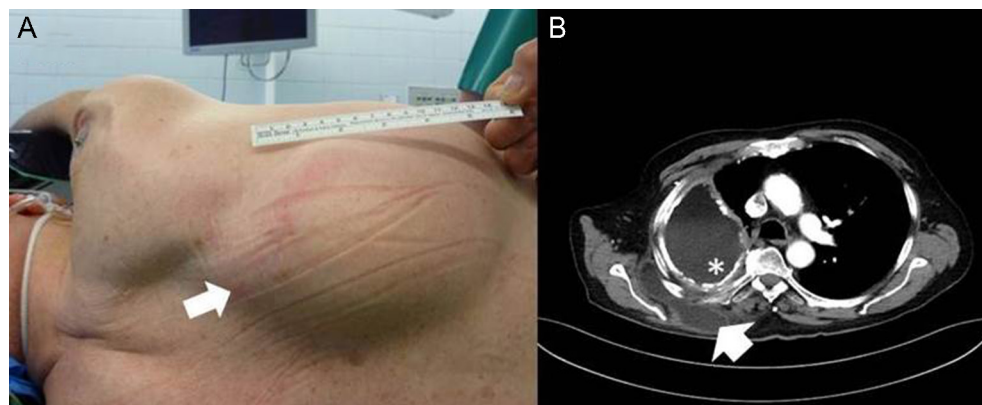

Figure 1 (A) Progressive swelling of the right hemithorax; (B) CT of the chest showing the oleothorax with pleural calcifications (marked by asterisk (*)) and the extrathoracic collection of fluid (marked by an arrow). The intracavitary fluid has different densities.

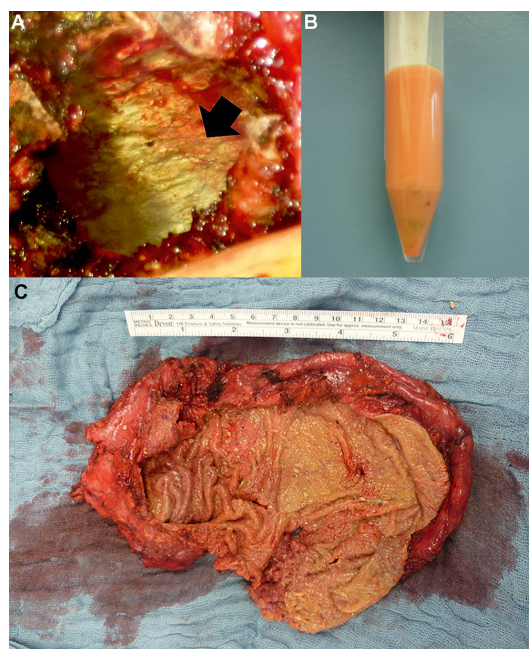

Figure 2 Intraoperative findings: (A) calcified chest cavity; (B) intrathoracic collected yellow oily fluid; (C) resected extrathoracic capsule containing intrathoracic collected yellow oily fluid.

We report the case of an afebrile 85-year-old patient with progressive swelling of the right hemithorax (figure 1A). The patient was previously treated in the early 1950s for pulmonary tuberculosis with plombage therapy using extrapleural injection of paraffin oil. A CT revealed an extrathoracic leak of oleothorax (figure 1B). Intraoperative findings showed a calcified chest cavity with extrathoracic expansion of yellow oily fluid (figure 2A–C). Following exclusion of infection, treatment consisted of the temporary application of negative intrapleural pressure with subsequent intrathoracic transposition of the latissimus dorsi muscle.

Contributors TP wrote the MS. CA supervised the work.

Funding This research received no specific grant from any funding agency in the public, commercial, or not-for-profit sectors.

Competing interests None declared.

Patient consent Obtained.

Provenance and peer review Not commissioned; externally peer reviewed.

© Article author(s) (or their employer(s) unless otherwise stated in the text of the article) 2018. All rights reserved. No commercial use is permitted unless otherwise expressly granted.



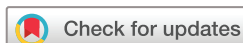

To cite: Plönes T, Aigner C. *Thorax* 2018;**73**:791.