

On treatment, the lesions disappear completely in the majority of cases, whereas occasionally they may regress with scarring constituted by linear opacities and bronchiectasis.<sup>2</sup> The post-treatment extensive cystic change was also considered to be rare.

**Takayuki Takimoto, Osamu Morimura, Takako Inoue, Haruko Terada, Kinya Abe**

Department of Internal Medicine, Toyonaka Municipal Hospital, Toyonaka City, Osaka, Japan

**Correspondence to** Dr Takayuki Takimoto, Department of Internal Medicine, Toyonaka Municipal Hospital, 4-14-1 Shibahara-cho, Toyonaka City, Osaka 560-8565, Japan; taka2003@chp.toyonaka.osaka.jp

**Correction notice** This article has been corrected since it was published Online First. The title has been amended to 'Granulomatosis with polyangitis (Wegener's)'.<sup>1</sup>

**Competing interests** None.

**Patient consent** Obtained.

**Provenance and peer review** Not commissioned; externally peer reviewed.

Accepted 19 April 2010

Published Online First 29 July 2010

*Thorax* 2012;**67**:563–564. doi:10.1136/thx.2009.133496

## REFERENCES

1. **Lohrmann C**, Uhl M, Kotter E, *et al.* Pulmonary manifestations of Wegener granulomatosis: CT findings in 57 patients and a review of the literature. *Eur J Radiol* 2005;**53**:471–7.
2. **Attali P**, Begum R, Romdhane HB, *et al.* Pulmonary Wegener's granulomatosis: changes at follow-up CT. *Eur Radiol* 1998;**8**:1009–113.

## Pulmonary puzzle

### All that wheezes is not asthma: the value of curves



#### CLINICAL PRESENTATION

A 64-year-old woman, never smoker, with a history of fully treated tuberculosis at 20 years of age attended our department for lung function testing.



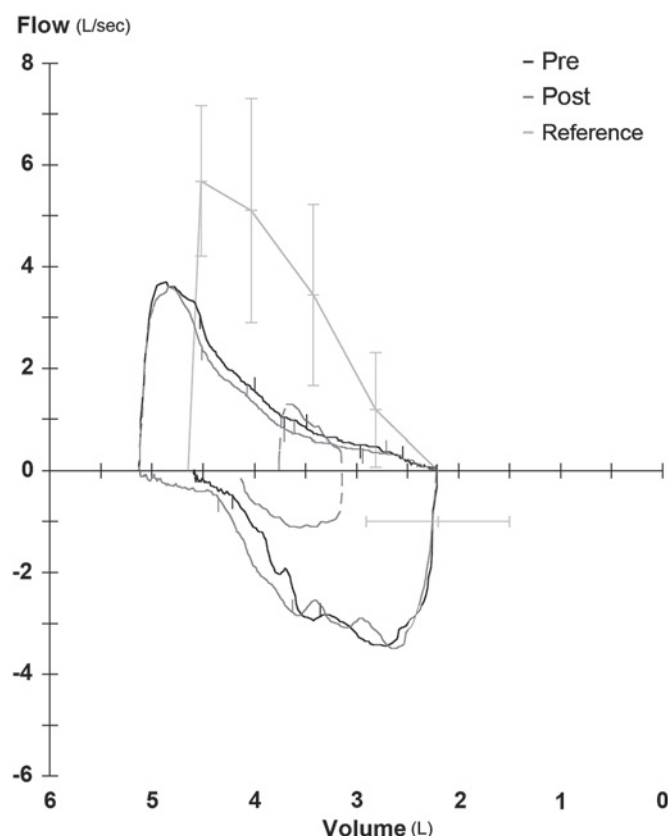

**Figure 1** Maximal flow-volume loops before ('Pre') and after ('Post') bronchodilator. Reference lines (with SD bars) are linked to plethysmographic total lung capacity. There is a long expiratory tail with marked reduction in the end inspiratory flow.

She had recently experienced several episodes of intermittent breathlessness and wheeze presumed to be due to asthma and was referred to a respiratory physician following an emergency department visit during one of these episodes. She did not have any recent weight loss, night sweats, purulent sputum or haemoptysis. Her dyspnoea and wheeze (inspiratory and expiratory) had been refractory to inhaled corticosteroids and both short and long acting  $\beta_2$  agonists.

Lung function using American Thoracic Society criteria<sup>1</sup> (Sensormedics, Yorba Linda, California, USA) showed mild air flow obstruction with forced expiratory volume in one second ( $FEV_1$ ) of 1.67 l (82% predicted), forced vital capacity (FVC) of 2.92 l (120% predicted) and a  $FEV_1/FVC$  ratio of 57%. Total lung capacity was normal (110% predicted). Her maximum flow-volume curves had a peculiar and reproducible appearance, particularly in the inspiratory phase (figure 1). There was no change following the use of a bronchodilator.

#### QUESTION

What is the diagnosis and which specific clinical sign might she have had?

*See page 567 for the answer*

**Leigh M Seccombe,<sup>1,2</sup> Liam Polley,<sup>1</sup> Peter G Rogers,<sup>1</sup> Alvin J Ing<sup>1,2</sup>**

<sup>1</sup>Department of Thoracic Medicine, Concord Repatriation General Hospital, Sydney, New South Wales, Australia; <sup>2</sup>Australian School of Advanced Medicine, Macquarie University, Sydney, New South Wales, Australia

**Correspondence to** Ms Leigh M Seccombe, Department of Thoracic Medicine, Level 7 West, Concord Repatriation General Hospital, Hospital Rd., Concord, Sydney, NSW 2139, Australia; leigh.seccombe@sswahs.nsw.gov.au

**Competing interests** None.

**Patient consent** Obtained.

**Ethics approval** Ethics approval was provided by the Sydney Local Health District Human Research Ethics Committee.

**Contributors** All authors contributed to the conception, design, analysis and interpretation of data, carried out critical appraisal of the manuscript, and approved the final version to be published.

**Provenance and peer review** Not commissioned; externally peer reviewed.

Published Online First 23 November 2011

*Thorax* 2012;**67**:564. doi:10.1136/thoraxjnl-2011-201097

**ANSWER**

From the question on page 564

Examination revealed a unilateral monophonic wheeze on the right. A CT chest showed severe narrowing of the right main bronchus (RMB) at its origin, confirmed at subsequent bronchoscopy, where a short segment stricture and web in the RMB stem were evident. Active tuberculosis and malignancy were excluded. The RMB web was resected using endobronchial laser therapy and then the bronchial orifice was dilated with a balloon dilator (figure 2).

Bronchial obstruction, however, remained evident on spirometry 3 months following the initial procedure and bronchoscopy revealed that the original stenosis had returned. This was treated with balloon dilatation (figure 3), and spirometry within 2 weeks of dilation is presented in figure 4. There was significant improvement in both inspiratory and expiratory flow-volume curves. Total lung capacity remained unchanged (108% predicted); however, FEV<sub>1</sub> had normalised to 100% predicted with an improved FEV<sub>1</sub>/FVC ratio of 65%.



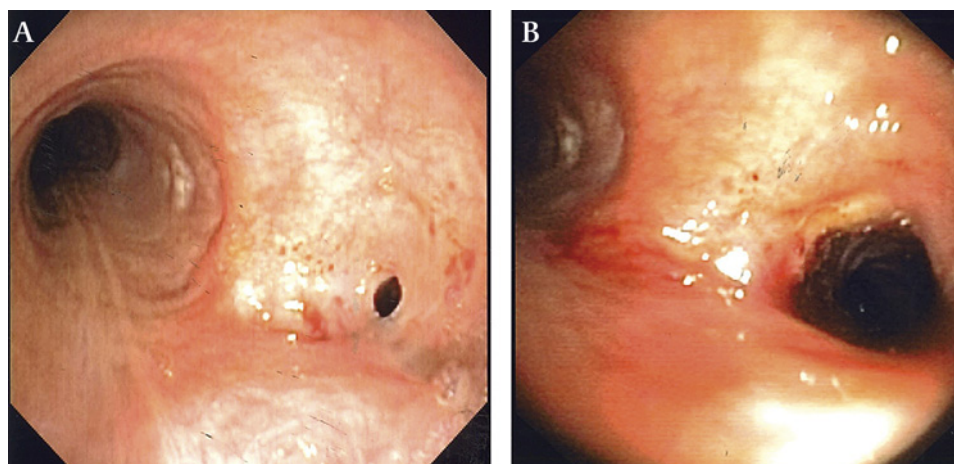

**Figure 2** Bronchoscopic images of main bronchi and carina taken (A) before and (B) after laser therapy (intervention 1).



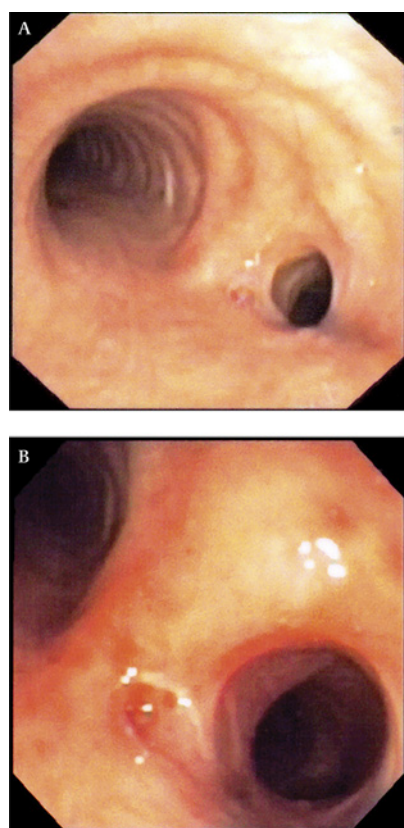

**Figure 3** Bronchoscopic images of main bronchi and carina taken (A) before and (B) after balloon dilatation (intervention 2).



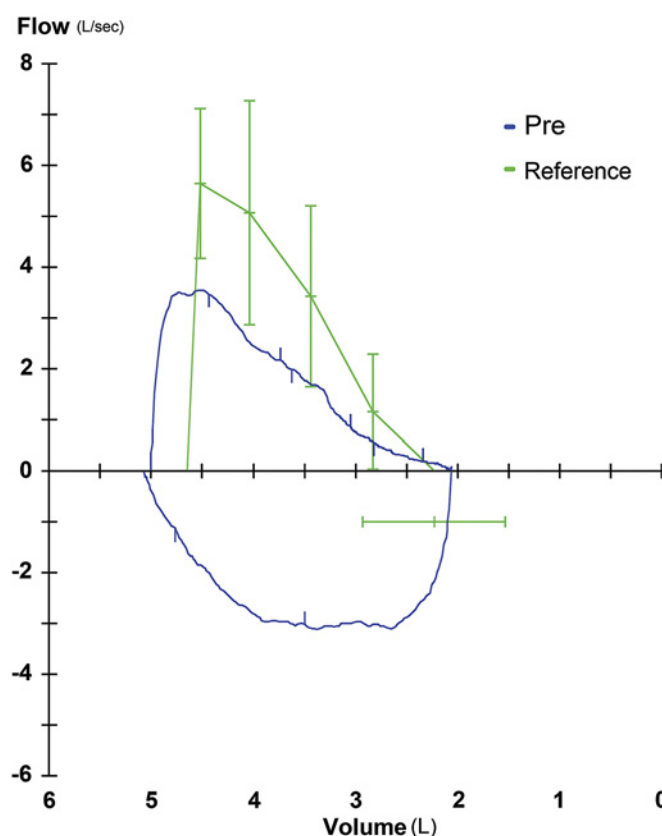

**Figure 4** Maximal flow-volume loops following balloon dilatation. Reference lines (with SD bars) are linked to plethysmographic total lung capacity.

## DISCUSSION

The shape of the initial flow-volume loop is characteristic of 'two compartment' filling and emptying, where one lung is normal and the other severely obstructed. The 'biphasic' pattern reflects asynchronous filling and emptying of the affected lung. The normal lung dominates the early part of the curve, with the contribution of the slowly ventilated lung becoming evident in the second half of the manoeuvre.<sup>2 3</sup>

Causes of bronchial stenosis include tumour, single lung transplants, developmental anomalies such as cartilaginous rings and granulomatous disease.<sup>2 4 5</sup>

The expiratory spirogram may also be biphasic in bronchial obstruction. Constant flow from a fixed resistance becomes apparent as a straight line spirogram in later expiration, once

emptying of the normal lung is virtually complete.<sup>2</sup> Notably, we did not record this in our case.

*Thorax* 2012;**67**:567–568. doi:10.1136/thoraxjnl-2011-201097

## REFERENCES

1. **Miller MR**, Hankinson J, Brusasco V, *et al*. Standardisation of spirometry. *Eur Respir J* 2005;**26**:319–38.
2. **Gascoigne AD**, Corris PA, Dark JH, *et al*. The biphasic spiogram: a clue to unilateral narrowing of a mainstem bronchus. *Thorax* 1990;**45**:637–8.
3. **Pride NB**. Maximal effort flow-volume curves. In: Hughes JMB, Pride NB, eds. *Lung Function Tests: Physiological Principles and Clinical Applications*. London: Saunders, 2000:14.
4. **Villaran Y**, Sekela ME, Burki NK. Maximal expiratory flow patterns after single-lung transplantation in patients with and without chronic airways obstruction. *Chest* 2001;**119**:163–8.
5. **Wilson K**, Widdowson M, Swanney M, *et al*. Chronic dyspnea and wheezing in a 46-year-old nonsmoker. *Chest* 2008;**133**:1034–7.