

Correspondence

of Denison and colleagues are not major (see below). Our technique is based on a general evaluation of gas behaviour during the several phases of respiration.¹ Hence all equations are absolute closed solutions for each phase of breathing. Like the approach of Denison and colleagues, we correct for uneven volume to function by dividing instantaneous absorbable gas concentrations (carbon monoxide, acetylene) by simultaneous inert gas (helium) concentration. Mild to moderate maldistribution does not affect the accuracy of the technique. In the nine patients in whom single breath nitrogen values were measured the mean (SD) values were 4.11% (2.84%)/1 (range 0.5–8.4%) in seven (of 20) who had reproducible values and 6.8% and 16.4%/1 in two (of three) who did not have reproducible values.

Secondly, while it is quite true that high inspiratory flow rates lead to more even distribution of boluses of gas inspired at several lung volumes,^{2,3} the effects of this phenomenon on gas absorption test results may not be easy to predict for near vital capacity breaths, particularly in the presence of "normal" regional non-uniformity of blood flow.⁴ In fact, the mean (SD) inspiratory flow rate of our patients was 0.60 (0.22) l/s. This flow rate is moderately low when compared with the data in the reference.^{2,3}

Thirdly, we apologise for the typographical error in the equation on p 108 of our article. The first α_1 should read α_0 (Bunsen coefficient for blood).

Finally, the article by Dr Corris and his associates, unfortunately, has not, as yet, reached California. We look forward to reading this work with great interest.

We wish to thank Professor Denison and Dr Waller for their comments. They have highlighted several interesting and important points which we would like to try to address. After carefully reading the paper of Denison and colleagues⁵ we agree that their technique has a large number of similarities to our technique, including the choice of gases, respiratory manoeuvres, and, perhaps, the theoretical approach. Equation 3 in their paper is:

$$\frac{-dP_A}{dt} \beta_g V_A(t) = G P_A,$$

where G is pulmonary blood flow, β_g a comparative term, and $V_A(t)$ alveolar volume at any time. Later in the paper they state that initial gas volume must be corrected for an equivalent lung tissue volume which has reached equilibration with end inspiratory gas. In our theoretical paper⁶ we are more explicit (equation 9, rearranged to be similar to that of Denison and colleagues):

$$\frac{dF_A}{dt} (V_A + t V_t) = \alpha_b \dot{Q}_c F_A;$$

the symbols are defined in both the earlier theoretical paper¹ and our more recent validation paper.⁶ One apparent difference between the approaches is that the term for gas equivalent volume of tissue, $\alpha_b V_t$, is utilised at all alveolar volumes in our technique and, perhaps, only at end inspiratory gas volume in their technique. For further comparison between techniques, it would be useful to know what solution of the differential equation they utilise for actual calculation of \dot{Q}_c . Nevertheless, Denison and Waller are quite correct in their assertion of similarity.

Our experiences with these similar techniques have, however, not been identical. We have noted progressive systematic reduction of \dot{Q}_c values when repeat estimations are performed after less than a 15 minute wait; we allow an additional five minute wait to be sure that the rate of absorption of acetylene will not be reduced by retained gas. Finally, we have not felt confident in applying this technique to patients with severe airways obstruction and markedly abnormal distribution of volume, ventilation, and perfusion. We have frequently noted curvilinear relationships in these patients and feel that validation by direct measurement is indicated before the technique can be widely applied in such patients.

AF WILSON

URI ELKAYAM

University of Southern California
School of Medicine
101 City Drive South
Orange, California 92668
USA

¹ Martonen TB, Wilson AF. Theoretical basis of single breath gas absorption tests. *J Math Biol* 1982; **14**:203–20.

² Robertson PC, Anthonisen NR, Ross D. Effect of inspiratory flow rate on regional distribution of inspired gas. *J Appl Physiol* 1969; **26**:438–44.

³ Connolly T, Bake L, Wood L, Milic Emili J. Regional distribution of a ¹³³Xe labelled gas volume inspired at constant flow rates. *Scand J Respir Dis* 1975; **56**:150–9.

⁴ West JB. *Ventilation* 2nd ed. Oxford: Blackwell, 1970.

⁵ Denison DM, Davies NJH, Meyer M, Pierce RJ, Scheid P. Single-exhalation method for study of lobar and segmental lung function by mass spectrometry in man. *Respir Physiol* 1980; **42**:87–99.

⁶ Elkayam U, Wilson AF, Morrison J, Meltzer P, Davis J, Kosterman P, Louvier J, Henry WJ. Non-invasive measurement of cardiac output by a single breath constant expiratory technique. *Thorax* 1982; **39**:107–13.

Riedel's thyroiditis with multiple organ fibrosis

Sir,—In 1981 we reported a man with Riedel's thyroiditis who had extensive fibrosis in the upper parts of both lungs.¹ We now record the postmortem findings.

He presented in 1962 with a small lump in the thyroid and a diagnosis of Riedel's thyroiditis was made after biopsy. A chest radiograph was reported to show apical pleural thickening and by 1968 there were large opacities in the upper parts of both lungs. These increased in size and he became increasingly short of breath. He eventually developed right heart failure and he died with bronchopneumonia in December 1983 at the age of 80.

At postmortem examination the thyroid was replaced by dense fibrous tissue, which was constricting the trachea and infiltrating the strap muscles. The upper lobes, the right middle lobe, and the apical segment of the lower lobes were also replaced by fibrous tissue, which obliterated the adjacent pleural space (fig). Sections of this tissue show coarse interweaving bundles of collagen fibres, containing occasional fibroblasts, small lymphocytes, and small blood vessels. There was no continuity of fibrosis between the thyroid and the lungs. The caudal areas of lungs showed

patchy bronchopneumonia and compensatory emphysema. The overlying pleura was normal. The transition between normal and abnormal tissue was abrupt and sections at the junction showed a zone of younger collagen 2 mm wide, with hyperaemia and light lymphocytic infiltration. The hilar lymph nodes were enlarged and reactive.

Two sharply demarcated areas of fibrosis each 2 cm in maximum diameter were present in the right kidney and a further focus almost entirely replaced the pituitary. Again there were narrow bands of hyperaemia and lymphocytic infiltrate at the junction with normal tissues. There was no fibrosis in the retroperitoneum or mediastinum, or in the neck away from the thyroid. The right ventricle was enlarged.

In Riedel's thyroiditis there is dense fibrosis of the gland that often spreads to adjacent tissues, especially the strap muscles. In a few cases fibrosis has also been found in other areas, including retroperitoneal tissues,² mediastinum,¹ orbit,¹ lacrimal glands,³ parotid gland,⁴ and biliary tree (sclerosing cholangitis).¹ We have seen no reports of fibrosis in lungs, kidney, or pituitary. At the time of our original report we believed that the fibrosis was spreading

downwards from the thyroid to invade the lungs but it is now evident that there were separate areas of fibrosis in the lungs, kidney, and pituitary.

Our patient and the others referred to above had not taken methysergide or practolol, and drug induced retroperitoneal fibrosis seems to be a different condition. The familial form⁵ may also be distinct. This case supports Mitchinson's view that Riedel's thyroiditis is part of a spectrum of a disease that he describes as systemic idiopathic fibrosis.⁶

D DAVIES

P FURNESS

Department of Thoracic Medicine,
City Hospital,

Nottingham NG5 1PB

- 1 Ward MJ, Davies D. Riedel's thyroiditis with invasion of the lungs. *Thorax* 1981;**36**:956-7.
- 2 Rao C, Ferguson GC, Kyle UN. Retroperitoneal fibrosis associated with Riedel's struma. *Can Med Assoc J* 1973;**108**:1019-21.
- 3 Sclare G, Luxton RW. Fibrosis of the thyroid and lacrimal glands. *Br J Ophthalmol* 1967;**51**:173-7.
- 4 Hines RC, Scheuermann HA, Royster HP, Rose ER. Invasive fibrous (Riedel's) thyroiditis with bilateral fibrous parotitis. *JAMA* 1970;**213**:869-74.
- 5 Comings DE, Skubi KB, Van Eyes J, Motulski AG. Familial multifocal fibrosclerosis. *Am Intern Med* 1967;**66**:884-92.
- 6 Mitchinson MJ. The pathology of idiopathic retroperitoneal fibrosis. *J Clin Pathol* 1970;**23**:681-9.

Notices

Postgraduate course on lung pathology

A course on lung pathology will be held under the auspices of the University of London and the British Postgraduate Medical Federation at the Cardiothoracic Institute, Brompton Hospital, from 4 to 7 February 1985. This course is for pathologists and for chest physicians, radiologists, and other non-pathologists, consisting of four days of lectures, microscopy workshops, and demonstrations. The course fee will be £185 (inclusive of coffee, lunch, and tea). Application forms are available from the Dean's Office, Cardiothoracic Institute, Brompton Hospital, Fulham Road SW3 6HP (01-352 8121 ext 4187).

Respiratory medicine: pharmacology and therapeutics

A four and a half day course of lectures and demonstrations on current aspects of respiratory pharmacology and treatment will be held from 25 February to 1 March 1985 at the Royal Postgraduate Medical School, Hammersmith Hospital, London, W12 0HS. Topics include asthma—mechanisms and treatment; protease—antiprotease balance in chronic obstructive lung disease; treatment of alveolitis, cystic fibrosis, and opportunistic infections; antibiotics; cancer chemotherapy. The course organisers are Drs PJ Barnes and NB Pride. Course fee (including catering) £160. Application forms and further details may be obtained from School Office (SSC), Royal Postgraduate Medical School, Hammersmith Hospital, London W12 0HS (01-743 2030 ext 351).



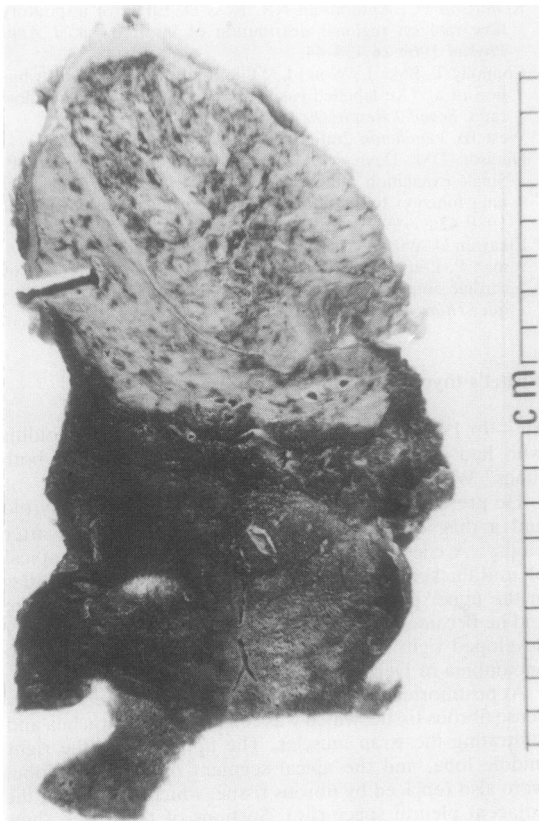

Sagittal section of the left lung, showing fibrosis of upper lobe and apex of the lower lobe, obliteration of the interlobar fissure, and sharp transition to comparatively normal lung.