

IMAGES IN THORAX.....

¹⁸F-FDG PET scan as follow-up tool for sarcoidosis with symptomatic cardiac conduction disturbances requiring a pacemaker

A 45-year-old man presented to the emergency room after three syncope. ECG showed sinus rhythm with complete right bundle branch block and left anterior fascicle block. Echocardiography and 24 h ECG monitoring were normal. Chest radiography showed small patchy infiltrations and spiro-ergometry tests showed normal carbon monoxide transfer factor but a reduction in physical capacity (maximum oxygen consumption 70%) associated with an effort-related grade II atrioventricular block. An MRI scan of the heart using gadolinium showed enhancement at the anteroseptal level (fig 1A), and ¹⁸F-FDG positron emission tomography (PET)

showed focal uptake at exactly the same location (fig 1B). Transbronchial biopsy specimens showed typical granulomas and bronchoalveolar lavage revealed lymphocytosis of 26% and a CD4/CD8 quotient of 7.5, both compatible with sarcoidosis.

A DDD pacemaker was implanted and steroid treatment was started. Since MRI was no longer feasible because of the pacemaker, an ¹⁸F-FDG PET scan was performed at 3 months follow-up (fig 1C) which showed complete disappearance of the focal uptake. These changes correlated with disappearance of the chest radiographic findings and recovery from the grade II effort-dependent

Learning points

- Monitoring cardiac involvement of sarcoidosis without clear structural changes can be difficult and, if a pacemaker is needed, an MRI scan of the heart cannot be used as a follow-up tool.
- An ¹⁸F-FDG PET scan seems to correlate very closely with the granulomatous inflammation and is therefore promising as a follow-up tool to guide immunosuppressive treatment.

atrioventricular block with an increase in maximum oxygen consumption from 24.9 to 33.3 ml/kg/min.

S Györik

Division of Pneumology, Ospedale San Giovanni, Bellinzona, Switzerland

L Ceriani

Division of Nuclear Medicine, Ospedale San Giovanni, Bellinzona, Switzerland

A Menafoglio, A Gallio

Division of Cardiology, Ospedale San Giovanni, Bellinzona, Switzerland

R Wytenbach

Division of Radiology, Ospedale San Giovanni, Bellinzona, Switzerland

doi: 10.1136/thx.2006.070805

Correspondence to: Dr Sándor Györik, Division of Pneumology, Ospedale San Giovanni (EOC) Bellinzona, 6500 Bellinzona, Switzerland; sigylo@hotmail.com

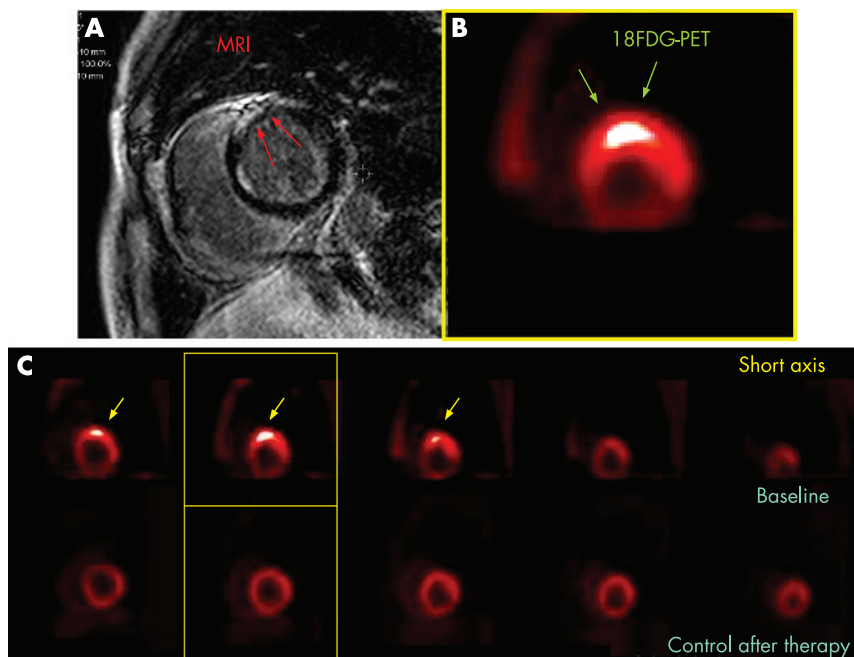

Figure 1 (A) Gadolinium-enhanced MRI scan of the heart (short axis) showing delayed enhancement in the anteroseptal myocardium. (B) ¹⁸F-FDG positron emission tomography (PET) scan of the heart (short axis) showing focal uptake in the anteroseptal wall (same location as MRI scan) corresponding to granulomatous inflammation. (C) ¹⁸F-FDG PET scan of the heart (short axis) from the base to the apex (from left to the right) showing focal uptake in the anteroseptal wall at baseline (upper series) and disappearance of the uptake after treatment (lower series). Images marked in yellow correspond to the MRI image in (A).

References

- 1 Ishimaru S, Tsujino I, Takei T, *et al*. Focal uptake on ¹⁸F-fluoro-2-deoxyglucose positron emission tomography images indicates cardiac involvement of sarcoidosis. *Eur Heart J* 2005;**26**:1538–43.
- 2 Okumura W, Iwasaki T, Toyama T, *et al*. Usefulness of fasting ¹⁸F-FDG PET in identification of cardiac sarcoidosis. *J Nucl Med* 2004;**45**:1989–98.



^{18}F -FDG PET scan as follow-up tool for sarcoidosis with symptomatic cardiac conduction disturbances requiring a pacemaker

S Györik, L Ceriani, A Menafoglio, et al.

Thorax 2007 62: 560

doi: 10.1136/thx.2006.070805

Updated information and services can be found at:

<http://thorax.bmj.com/content/62/6/560.full.html>

References

These include:

This article cites 2 articles, 2 of which can be accessed free at:

<http://thorax.bmj.com/content/62/6/560.full.html#ref-list-1>

Article cited in:

<http://thorax.bmj.com/content/62/6/560.full.html#related-urls>

Email alerting service

Receive free email alerts when new articles cite this article. Sign up in the box at the top right corner of the online article.

Topic Collections

Articles on similar topics can be found in the following collections

[Thorax Images in Thorax](#) (64 articles)

Notes

To request permissions go to:

<http://group.bmj.com/group/rights-licensing/permissions>

To order reprints go to:

<http://journals.bmj.com/cgi/reprintform>

To subscribe to BMJ go to:

<http://group.bmj.com/subscribe/>