

## Heterozygous FZ $\alpha_1$ antitrypsin deficiency associated with severe emphysema and hepatic disease: case report and family study

C P KELLY, D N M TYRRELL, G S A McDONALD, D B WHITEHOUSE, J S PRICHARD

From the Departments of Clinical Medicine and Pathology, Trinity College and St James's Hospital, Dublin, and the Medical Research Council Human Biochemical Genetics Unit, Galton Laboratory, University College London

**ABSTRACT** A patient with advanced emphysema and cor pulmonale had the changes of  $\alpha_1$  antitrypsin deficiency in a liver biopsy specimen and was shown to have the phenotype PiFZ. This case supports the contention that the F allele of  $\alpha_1$  antitrypsin predisposes to the development of emphysema, particularly when it occurs in conjunction with the Z allele.

The association between PiZZ  $\alpha_1$  antitrypsin deficiency and the development of emphysema and cirrhosis is well recognised.<sup>1,2</sup> It is less clear whether other, more unusual  $\alpha_1$  antitrypsin phenotypes are associated with pulmonary or hepatic disease.<sup>3</sup> The uncommon F variant of  $\alpha_1$  antitrypsin was first described by Fagerhol *et al.*<sup>4</sup> The FZ phenotype is rare, occurring in about 1/17 000 of the population, but may be associated with an increased risk for the development of obstructive lung disease.<sup>5</sup>

### Case report

A 56 year old woman presented with drowsiness and oedema. She had a chronic non-productive cough and had had occasional respiratory tract infections. She had smoked on average five cigarettes a day for 40 years; her alcohol intake was minimal. On examination she had central cyanosis; her jugular venous pressure was substantially raised; and there was gross peripheral oedema, ascites, and tricuspid incompetence with pulsatile hepatomegaly. Investigations indicated a mixed metabolic and respiratory acidosis, polycythaemia, and mildly abnormal liver function (pH 7.26, arterial oxygen tension (Pao<sub>2</sub>) 5.7 kPa, arterial carbon dioxide tension (Paco<sub>2</sub>) 6.5 kPa, bicarbonate 15.7 mmol/l, haemoglobin 17.3 g/dl, alkaline phosphatase 261 (normal 30-100) IU/l, prothrombin ratio 1.2, lactate dehydrogenase 168 (normal 100-350) IU/l, aspartate aminotransferase 38 (normal 7-40) IU/l).

The patient responded to treatment with resolution of the ascites, peripheral oedema, and tricuspid incompetence, though arterial blood gases remained abnormal (pH 7.42, Pao<sub>2</sub> 5.3 kPa, Paco<sub>2</sub> 5.9 kPa, bicarbonate 27 mmol/l).

Address for reprint requests: Dr J S Prichard, Trinity College Medical School, St James's Hospital, Dublin 8, Ireland.

Accepted 26 May 1989

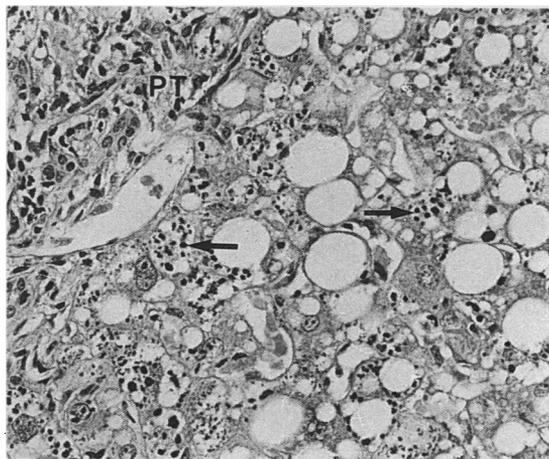

Fig 1 Portal tract (PT) with periportal liver cells showing fatty change and numerous globules (arrows), staining with periodic acid Schiff, of varying sizes. (Diastase PAS.)

Pulmonary function tests showed substantial and irreversible airways obstruction with air trapping (FEV<sub>1</sub> 0.8 (expected 2.3) l, vital capacity 2.1 (expected 3.1) l, FEV<sub>1</sub>/VC 38%, residual volume 2.2 (expected 1.7) l, residual volume/total lung capacity 51% (expected 35%)). The serum  $\alpha_1$  antitrypsin concentration was 2.23 (normal 1.9-3.5) g/l.

A liver biopsy, performed because of her hepatomegaly, showed numerous diastase resistant, periodic acid-Schiff positive globules in hepatocytes of zones 1 and 2, which immunoperoxidase staining showed to be positive for  $\alpha_1$  antitrypsin (fig 1). There was slight expansion of portal tracts by fibrosis with some bile duct reduplication. Moderate fatty change, sinusoidal congestion, and dilatation were also evident. Serum electrophoresis showed the patient's  $\alpha_1$  antitrypsin phenotype to be PiFZ. After discharge from hospital she stopped smoking and remains stable. The serum  $\alpha_1$  antitrypsin concentration (1.56-1.67 g/l in repeated tests) is now below the normal range.

### Family study

All consenting first degree relatives of the proband were seen and had a history taken, an examination,  $\alpha_1$  antitrypsin phenotyping (isoelectric focusing on polyacrylamide gel), measurement of serum  $\alpha_1$  antitrypsin concentration (single

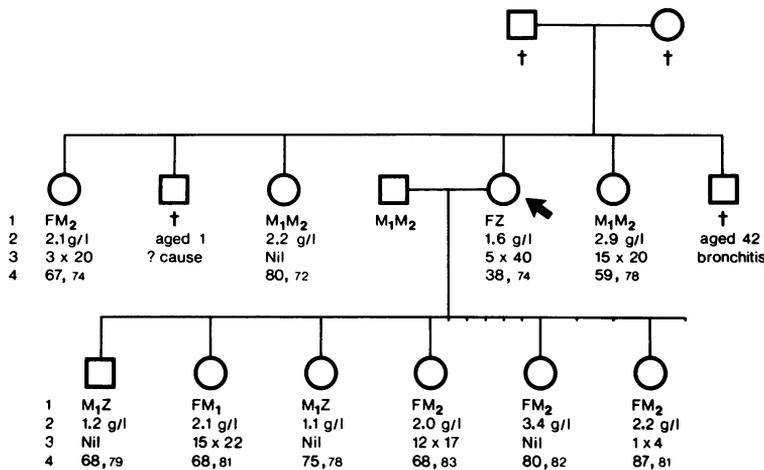

Fig 2 Family pedigree of proband showing Pi type, serum  $\alpha_1$  antitrypsin concentration, smoking history, and FEV<sub>1</sub>/vital capacity (VC)% of the proband, her three surviving siblings and the six of her fourteen children who were available for study. 1—Pi phenotype; 2—serum  $\alpha_1$  antitrypsin concentration; 3—number of cigarettes a day  $\times$  years; 4—FEV<sub>1</sub>/VC% and % predicted;  $\nabla$  proband;  $\dagger$  deceased.

radial immunodiffusion, Behring), measurement of lung function and volumes (FEV<sub>1</sub> and vital capacity (Vitalograph), residual volume, and total lung capacity (helium dilution, P K Morgan)), and liver function tests.

None showed evidence of liver disease. Alpha<sub>1</sub> antitrypsin phenotype, serum  $\alpha_1$  antitrypsin concentrations, and lung function values are shown in figure 2. The phenotype of the proband (PiFZ) was confirmed by two other laboratories.

### Discussion

This PiFZ patient presented with respiratory failure and cor pulmonale and had severe, fixed airways obstruction with air trapping. Liver biopsy showed abnormalities characteristic of  $\alpha_1$  antitrypsin deficiency. These changes have previously been reported in other heterozygous PiZ states—for example, PiMZ and PiSZ.<sup>6</sup> Although some portal fibrosis was detected this did not amount to cirrhosis and the results of liver function tests returned to normal after treatment of her cardiorespiratory disease. Her  $\alpha_1$  antitrypsin was in the low normal range at presentation when she was seriously ill and subsequently fell to below normal concentrations similar to those seen in four other PiFZ patients.<sup>5-7</sup> This illustrates the importance of  $\alpha_1$  antitrypsin phenotyping in identifying individuals with heterozygous  $\alpha_1$  antitrypsin deficiency, as  $\alpha_1$  antitrypsin is an acute phase reactant and concentrations may be temporarily raised during acute illness.

Four previous reports have suggested an association between the PiFZ phenotype and pulmonary disease. Two of these<sup>8,9</sup> give no details of clinical condition or pulmonary function. Cockcroft *et al*<sup>7</sup> described three PiFZ siblings with moderately severe airways obstruction and a mean serum  $\alpha_1$  antitrypsin concentration 58% of that seen in PiMM individuals. Beckman *et al*<sup>5</sup> report a PiFZ patient with "bronchitis" (FEV<sub>1</sub>/FVC 82%), whose  $\alpha_1$  antitrypsin concentration was 53% of the normal mean. No reference was made to the patient's hepatic state in these reports. Brand *et al*,<sup>10</sup> however, reported a PiFZ non-smoking patient with cirrhosis but no evidence of emphysema.

None of the proband's three surviving siblings or of the six children available for study shares her FZ phenotype. The death of her brother at the age of 42 from "bronchitis" raises the possibility that he too had pulmonary disease associated with  $\alpha_1$  antitrypsin deficiency. Two of the proband's children

are PiMZ and have substantially reduced concentrations of serum  $\alpha_1$  antitrypsin (fig 2). Both are non-smokers and show only a mild reduction in FEV<sub>1</sub>/VC%. Four of the five relatives with the FM phenotype have a slightly low serum  $\alpha_1$  antitrypsin level at around 2.1 g/l (77% of the normal mean). Beckman *et al*<sup>5</sup> reported  $\alpha_1$  antitrypsin concentrations in 12 PiFM individuals as being 90% of the normal mean and suggested these individuals had an increased risk of airways obstruction that was independent of their serum  $\alpha_1$  antitrypsin concentration.

This report supports the contention that the F allele of the  $\alpha_1$  antitrypsin gene predisposes to the development of emphysema if it occurs with another deficiency allele, in particular Z. Our patient's obstructive airways disease was particularly severe by comparison with previously reported cases of PiFZ associated emphysema. We have shown that the histological changes of  $\alpha_1$  antitrypsin deficiency found by liver biopsy occur in association with the FZ phenotype.

### References

- Stockley RA. Alpha-1-antitrypsin and the pathogenesis of emphysema. *Lung* 1987;165:61-77.
- Sharp HL, Bridges RA, Krivit W, Freier EF. Cirrhosis associated with alpha-one antitrypsin deficiency: a previously unrecognized inherited disorder. *J Lab Clin Med* 1969;73:934-9.
- Hutchison DCS, Tobin MJ, Cook PJJ. Alpha-one antitrypsin deficiency: clinical and physiological features in heterozygotes of Pi type SZ. *Br J Dis Chest* 1983;77:28-34.
- Fagerhol MK, Braemd M. Serum prealbumin: polymorphism in man. *Science* 1965;149:986-7.
- Beckman G, Stjernberg N, Eklund A. Is the Pi F allele of alpha-one anti-trypsin associated with pulmonary disease? *Clin Genet* 1984;25:491-5.
- Wright R, Alberti KGMM, Karran S, Millward-Sadler GH. *Liver and biliary disease*. London: Saunders, 1979.
- Cockcroft DW, Tennent RK, Home SL. Pulmonary emphysema associated with the FZ alpha-one antitrypsin phenotype. *Canadian Medical Association Journal* 1981;124:737-42.
- Fagerhol MK. Le systeme des Pi, sa genetique et ses rapports avec les maladies. *Poumon Coeur* 1971;27:41-5.
- Mittman C, Lieberman J. Protease inhibitor phenotypes in patients with chronic lung disease [abstract]. *Clin Res* 1972; 20:242.
- Brand B, Bezahler GH, Gould R. Cirrhosis and heterozygous FZ alpha-1-antitrypsin deficiency in an adult: case report and review of the literature. *Gastroenterology* 1974;66:264-8.